

症例5

【症例】40代男性

【現病歴】

X-1年11月 腰痛出現

X-1年12月 前医受診 MR、骨シンチ異常あり

X年1月 当院紹介

・【既往歴】統合失調症

- 【検査データ】

- WBC8200 Hb12.5 Plt32.1万
- ALP374(104—338) CRP1.86 赤沈32mm/h
- TP7.8 IgG1177(870—1700) IgA257(110—410) IgM270(35—220)
- 遊離輕鎖 κ ・ λ 比1.407(1.804以下)
- M蛋白、B-J蛋白 陰性
- PSA、SLX、SCC、PIVKA II 陰性
- s-IL2R538(124—466)

骨シンチ



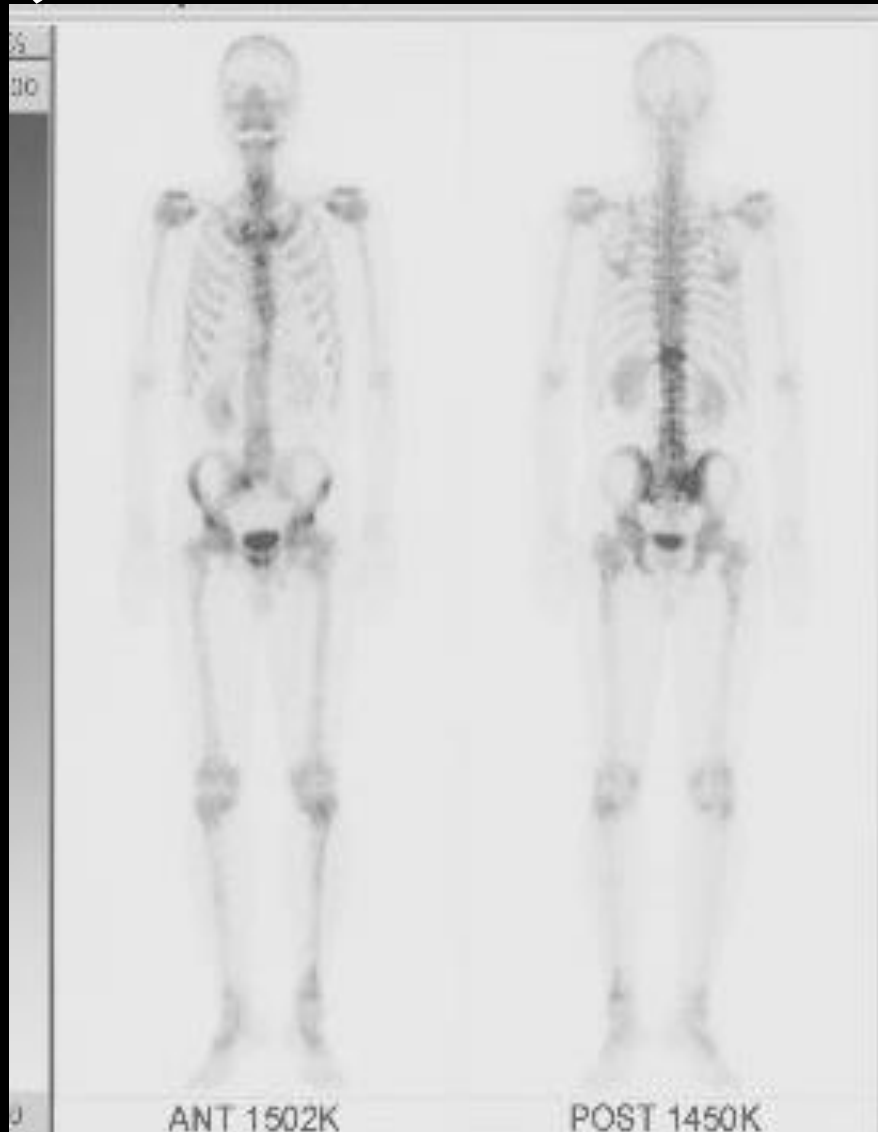

CT

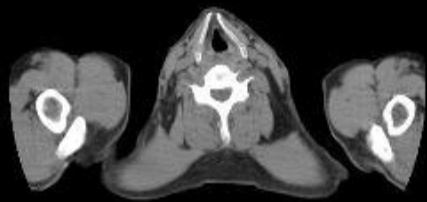

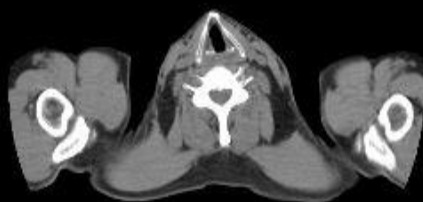

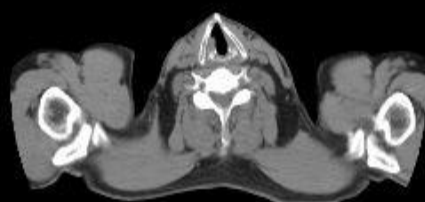

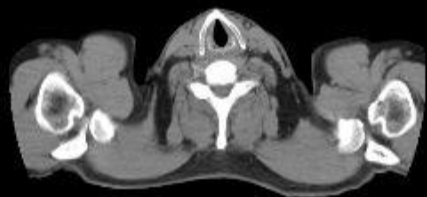

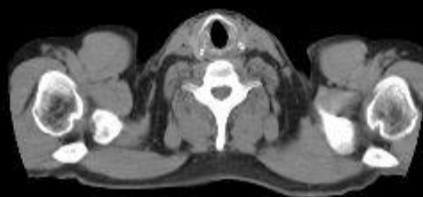

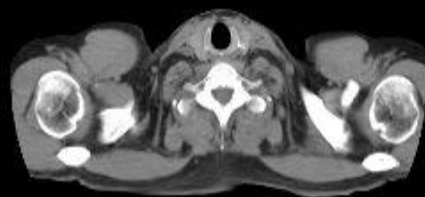

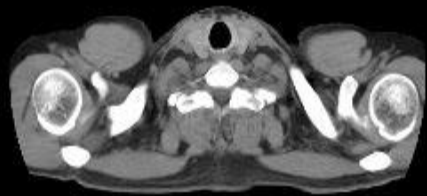

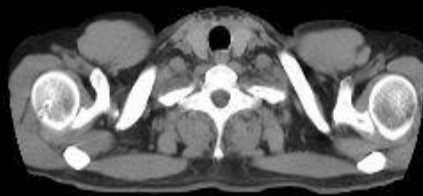

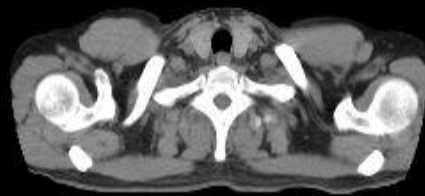

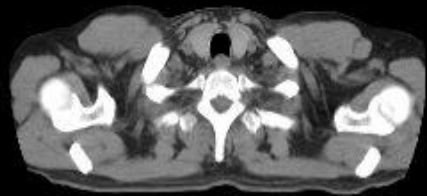

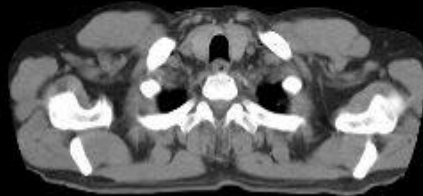

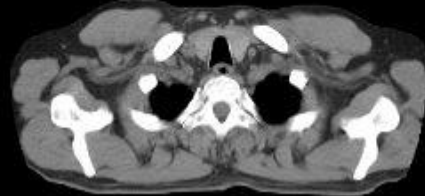

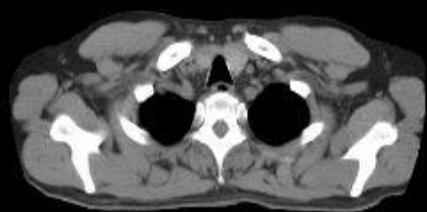

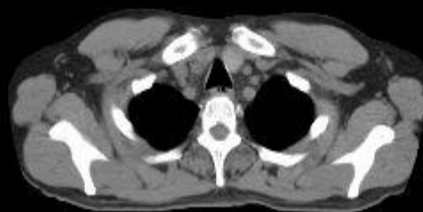

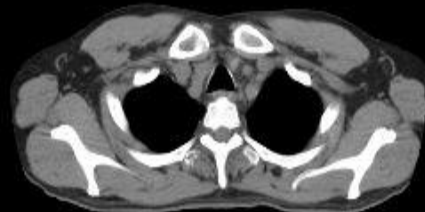

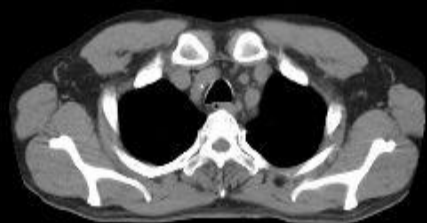

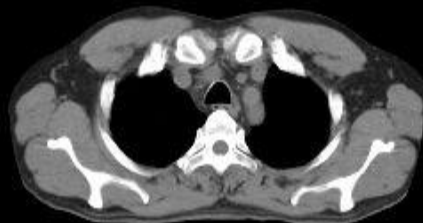

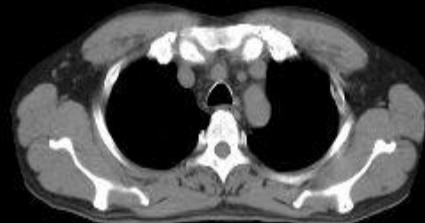

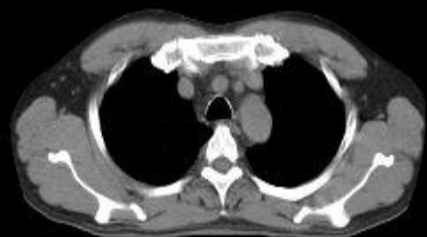

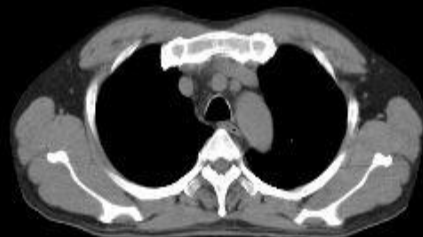

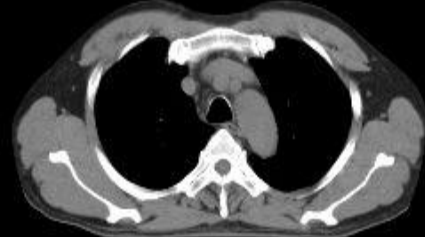

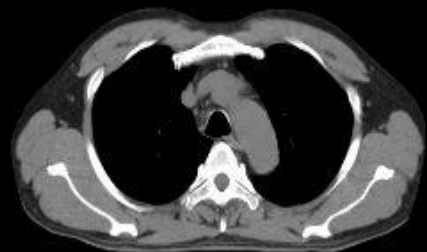

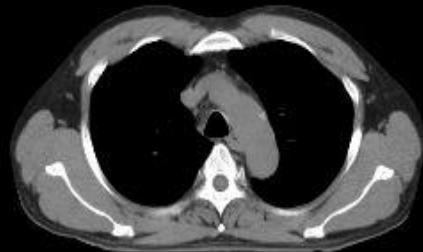

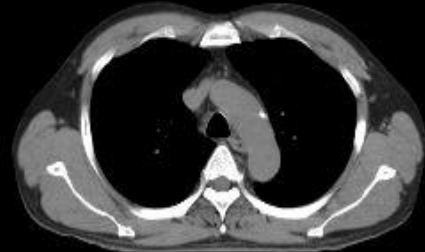

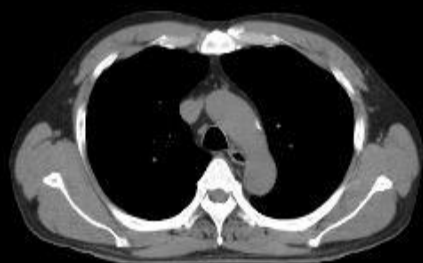

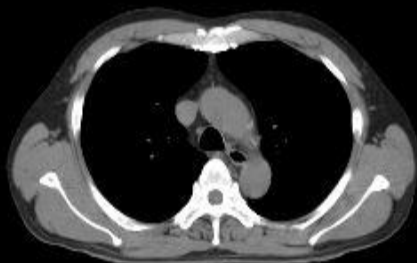

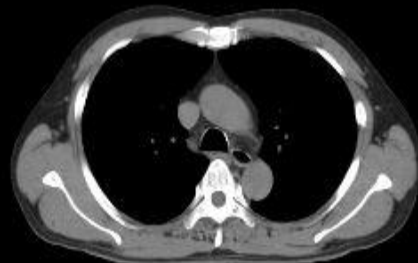

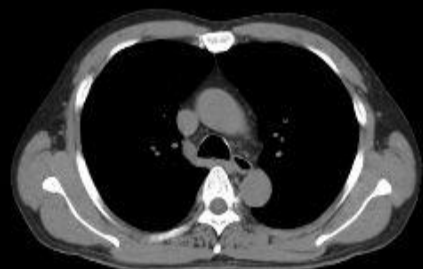

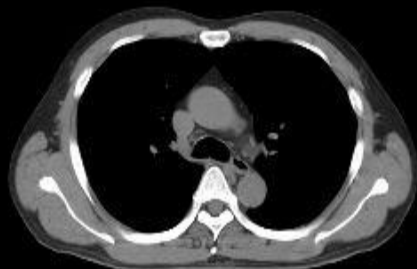

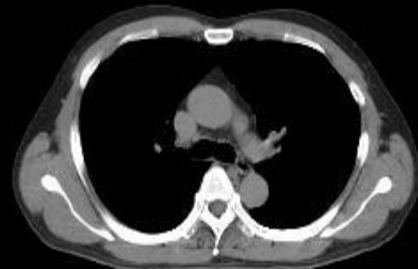

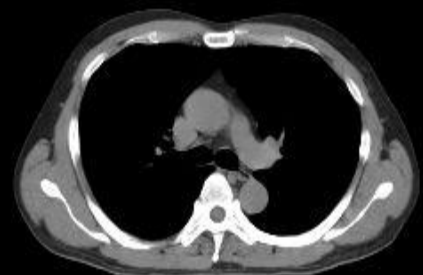

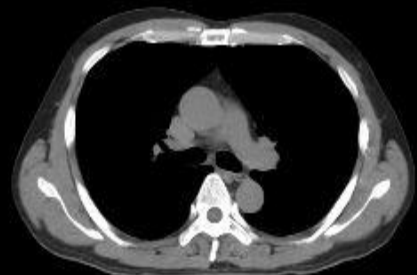

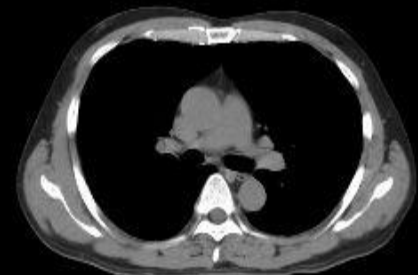

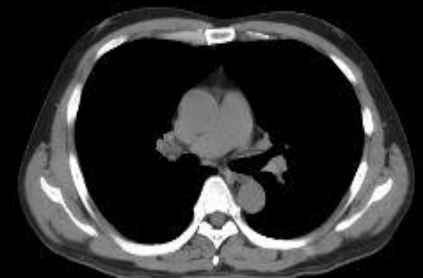

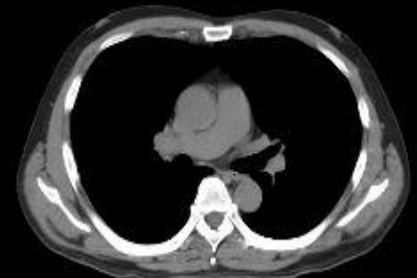

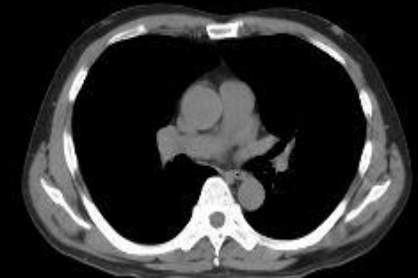

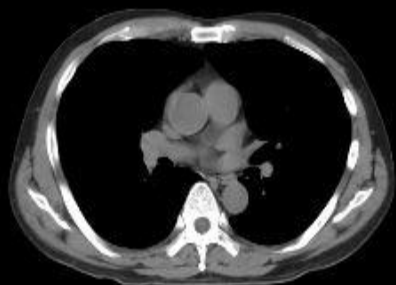

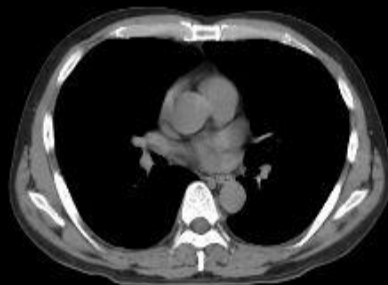

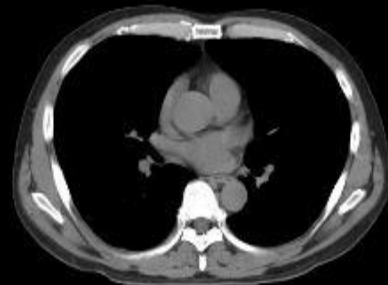

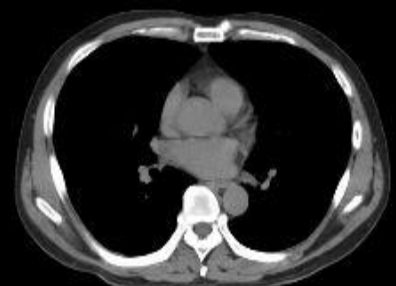

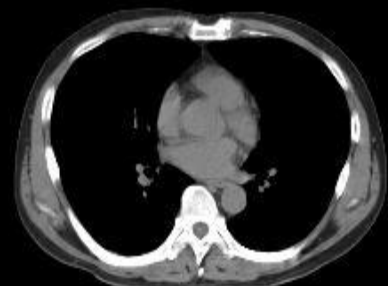

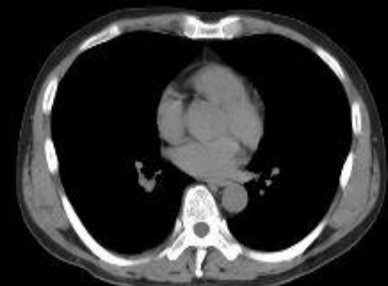

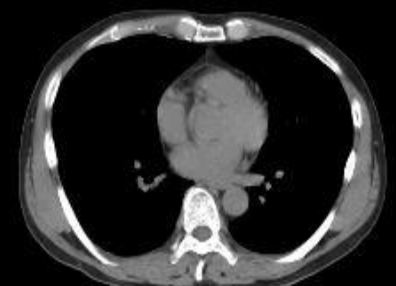

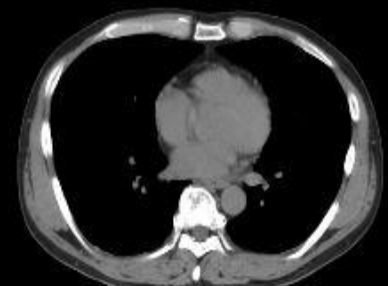

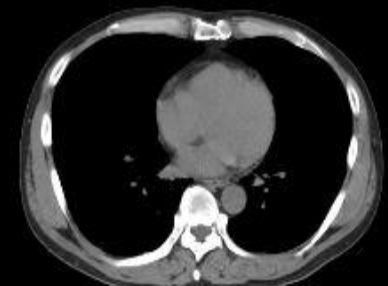

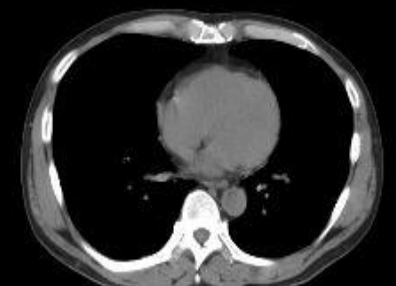

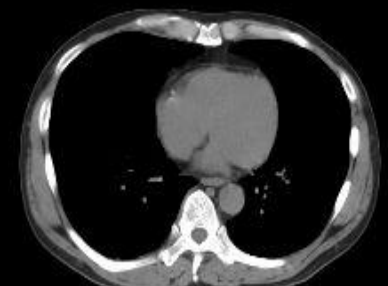

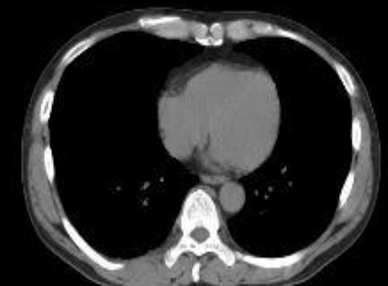

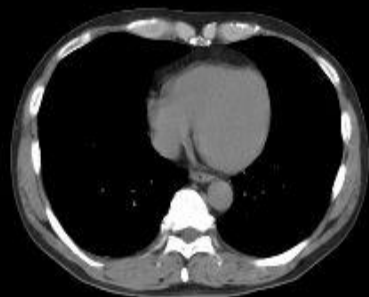

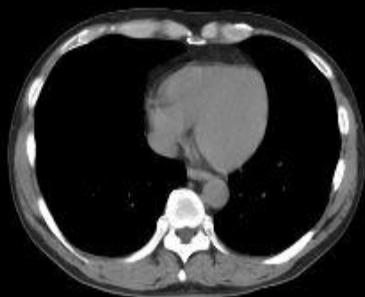

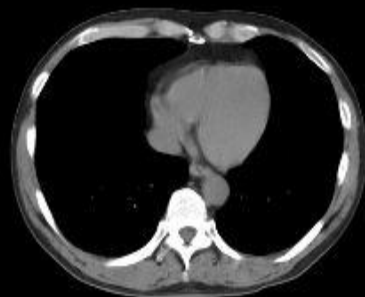

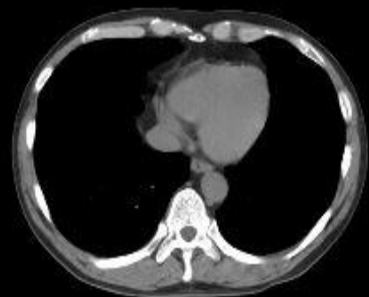

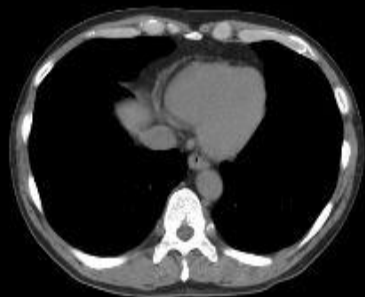

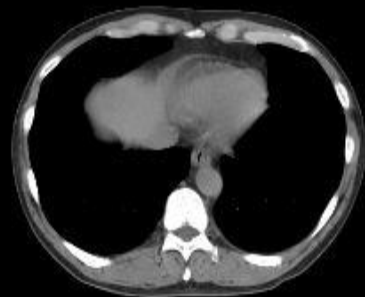

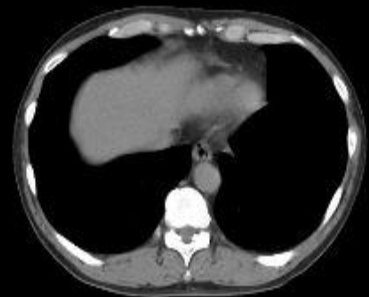

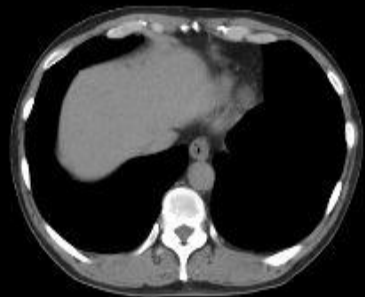

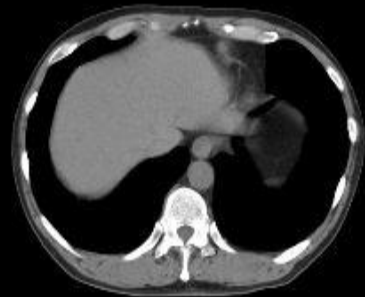

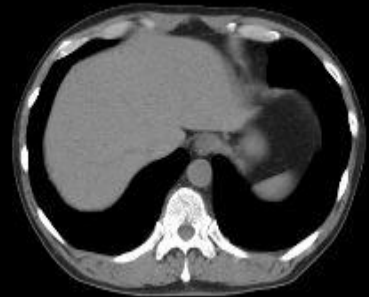

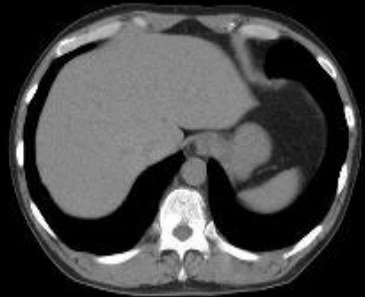

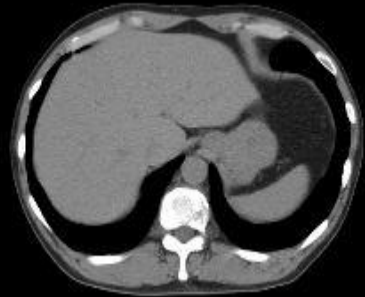

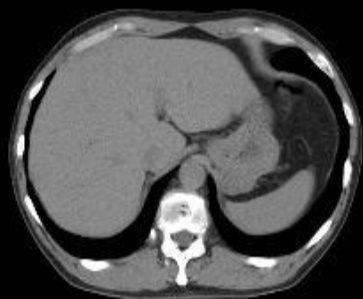

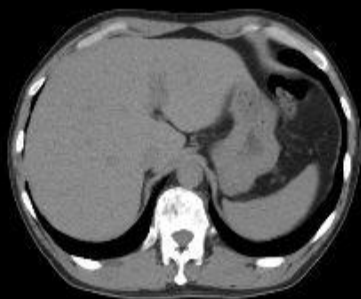

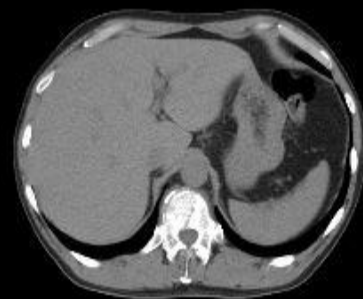

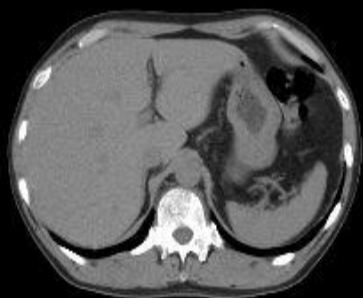

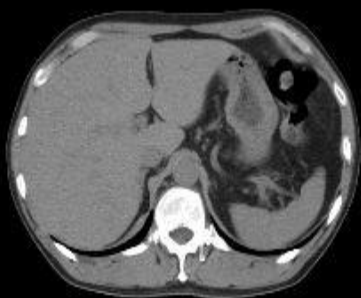

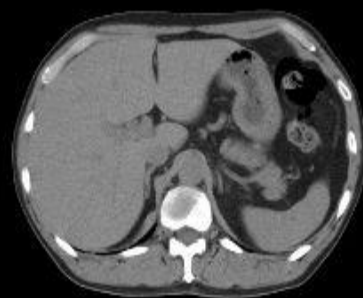

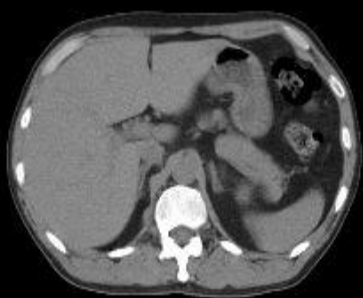

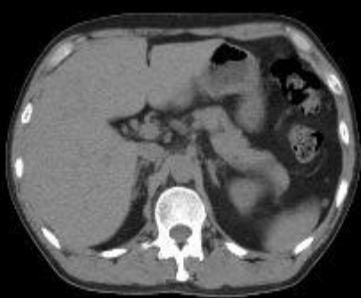

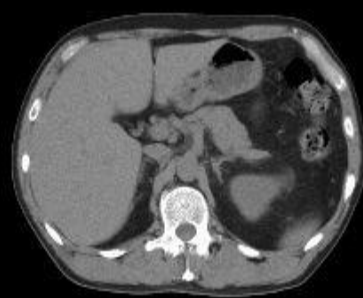

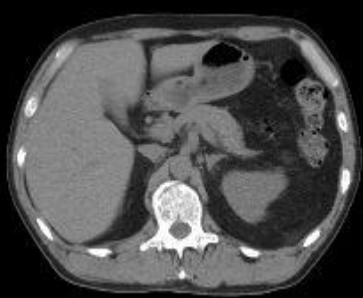

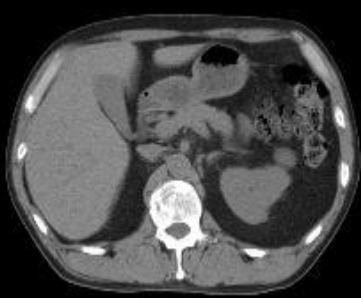

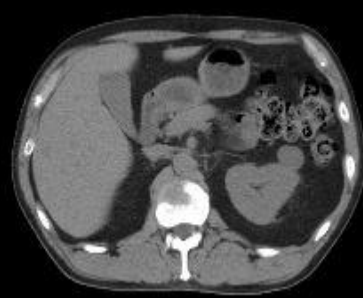

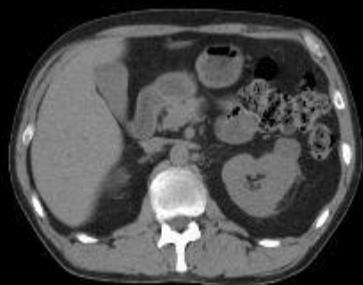

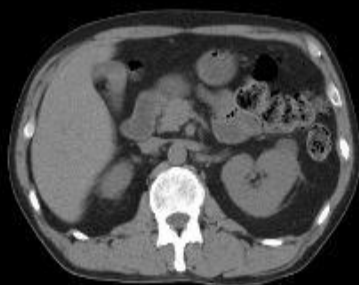

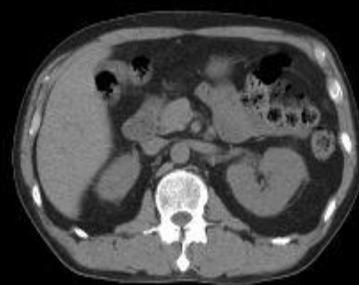

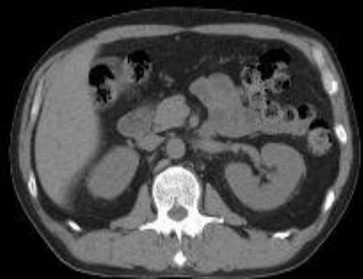

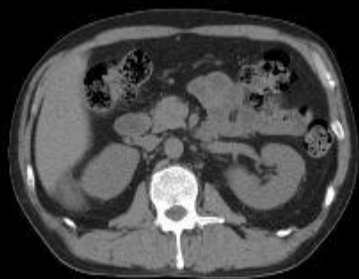

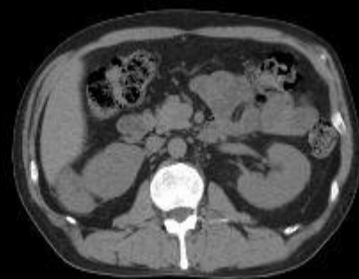

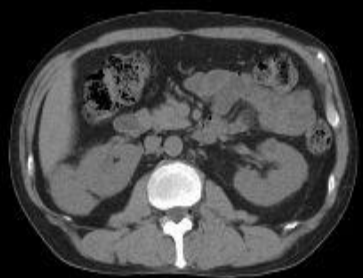

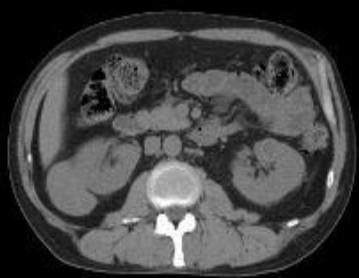

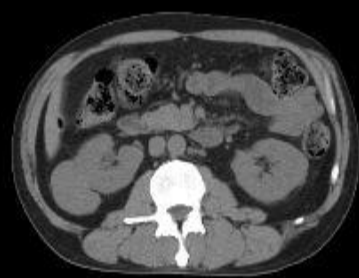

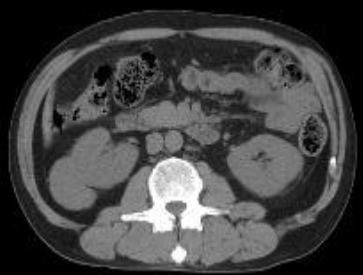

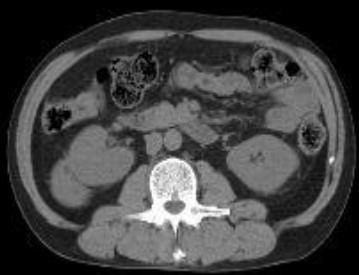

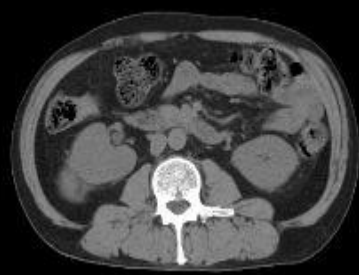

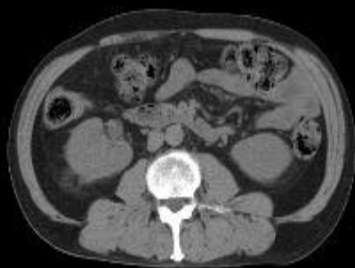

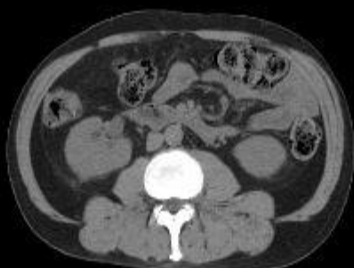

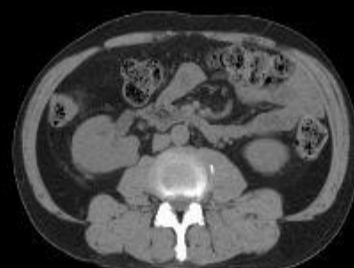

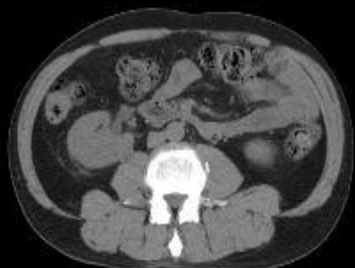

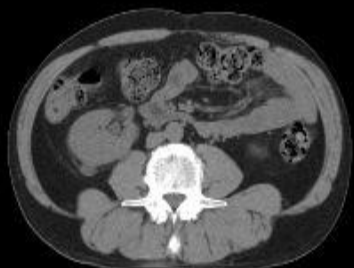

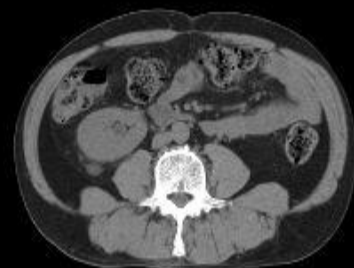

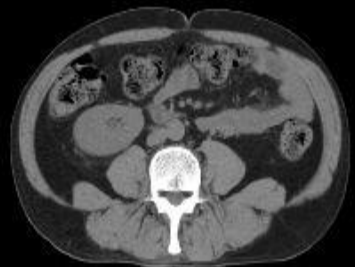

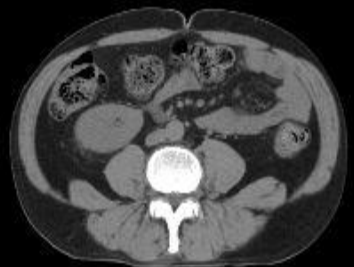

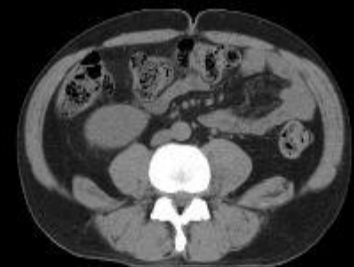

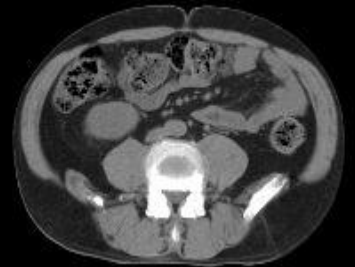

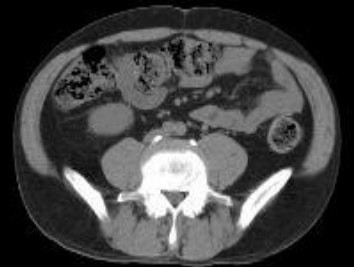

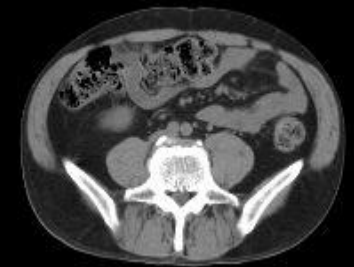

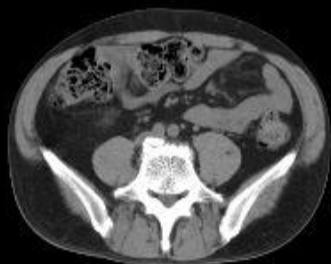

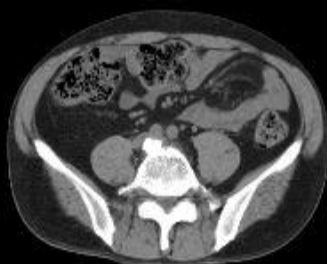

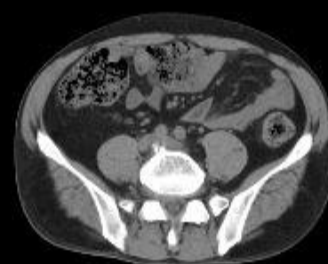

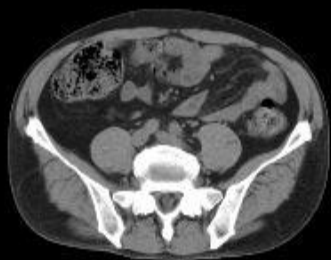

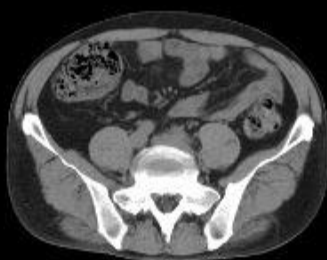

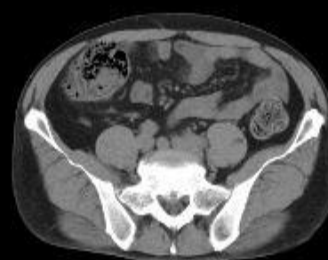

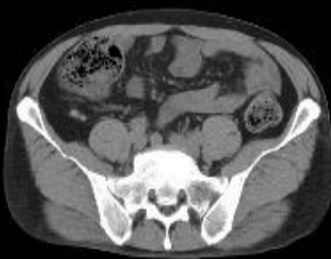

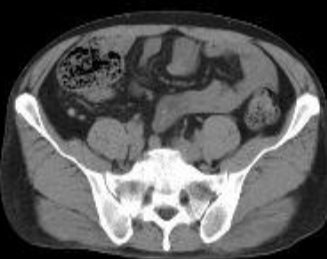

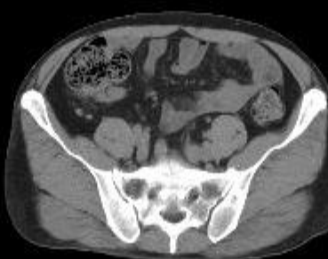

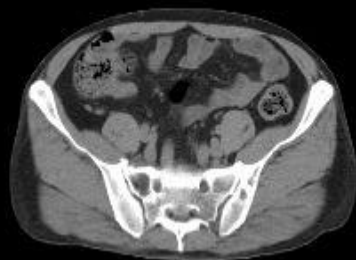

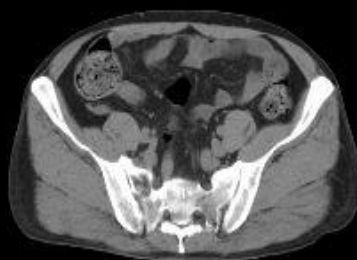

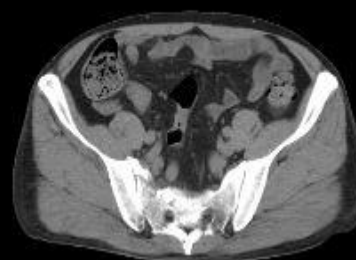

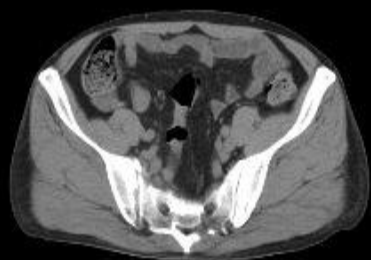

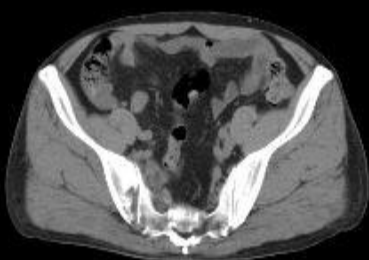

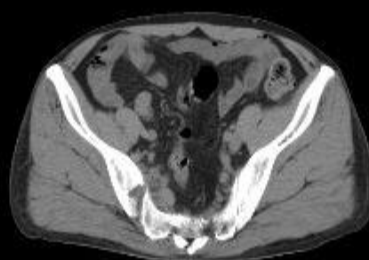

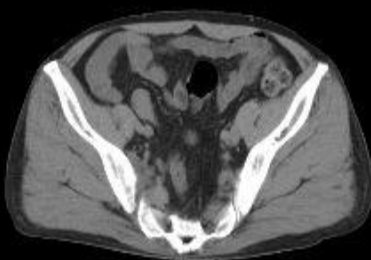

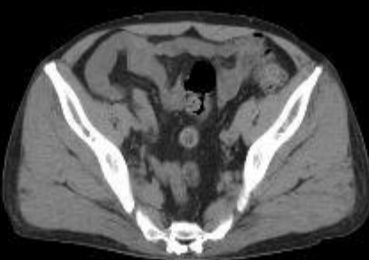

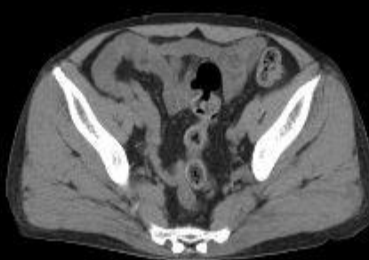

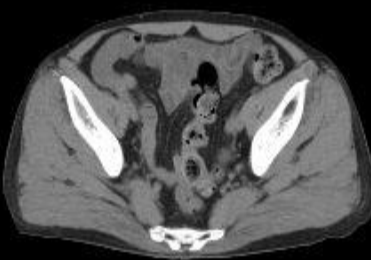

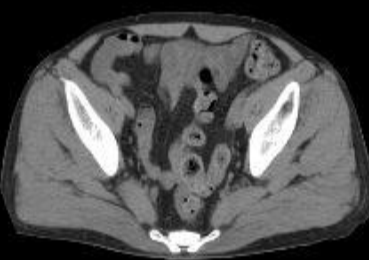

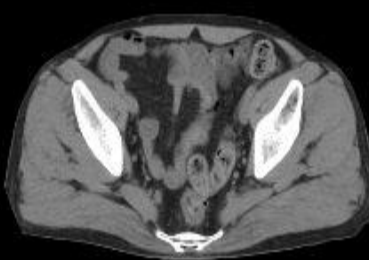

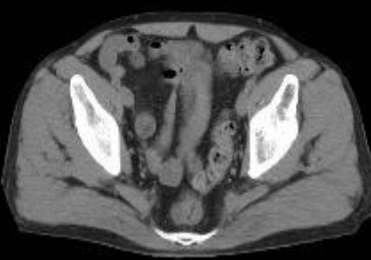

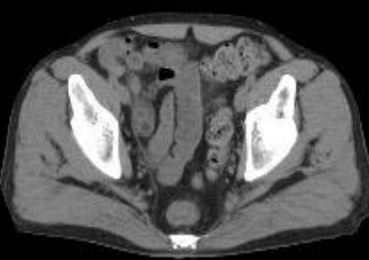

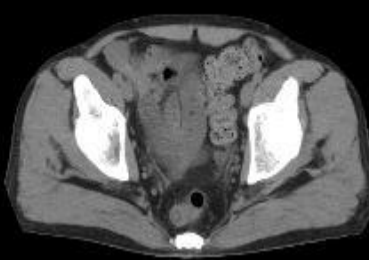

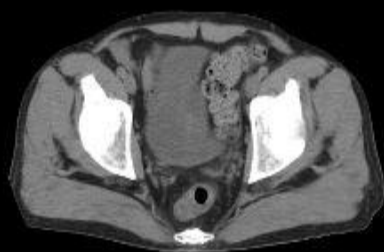

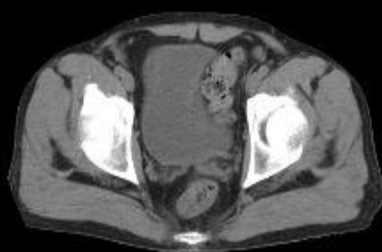

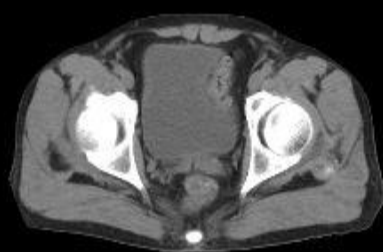

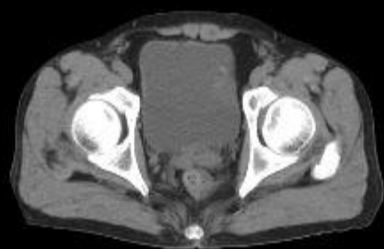

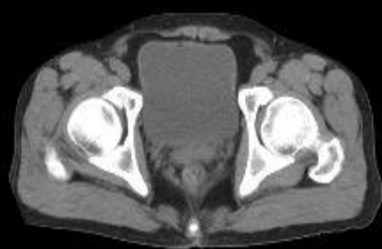

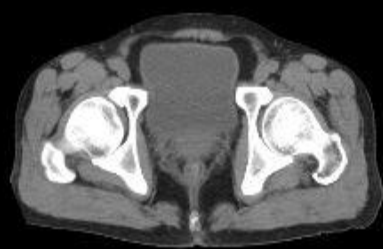

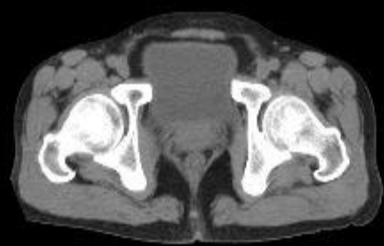

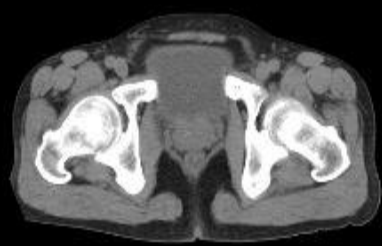

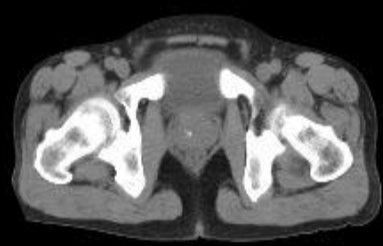

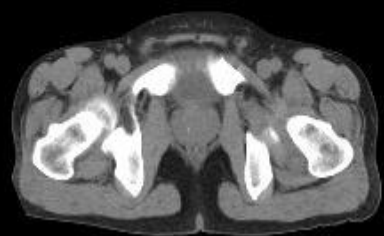

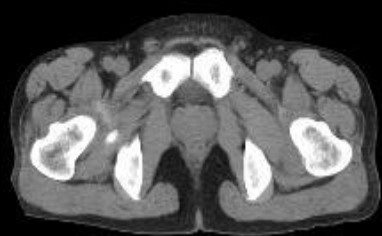

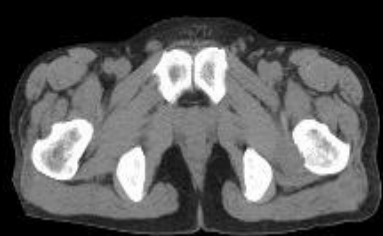

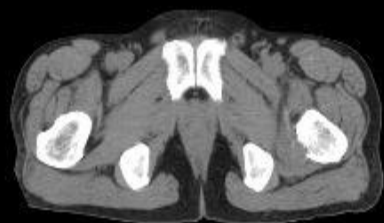

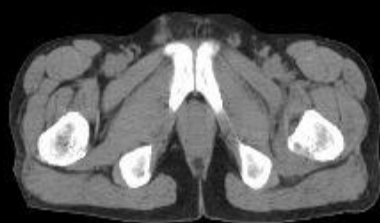

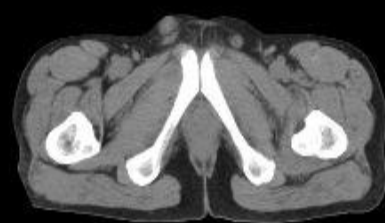

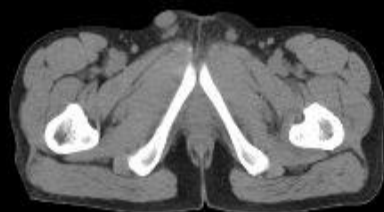

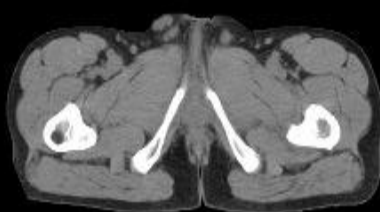

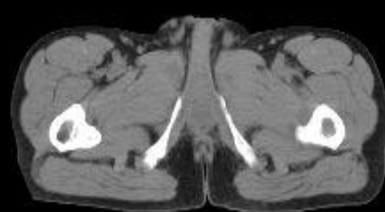

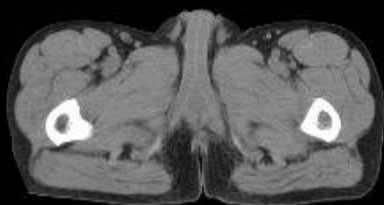

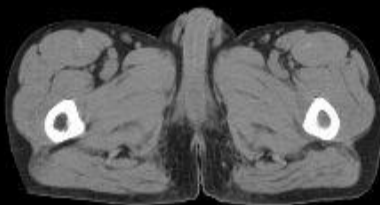

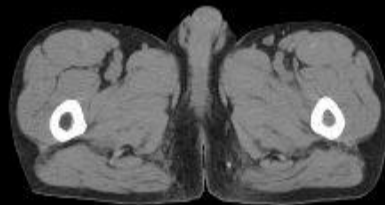

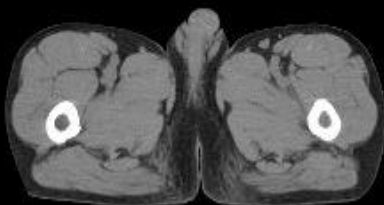

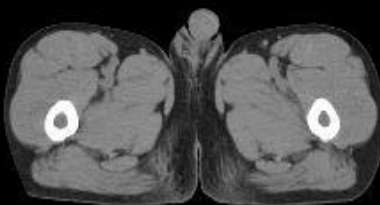

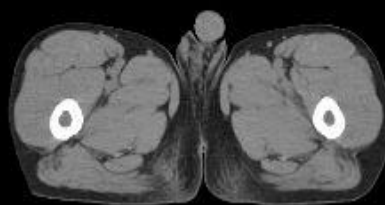

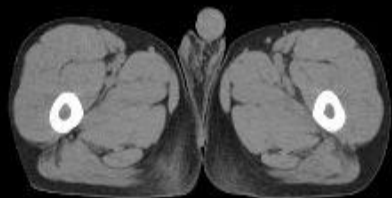

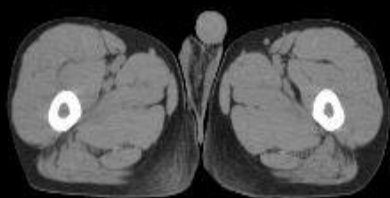

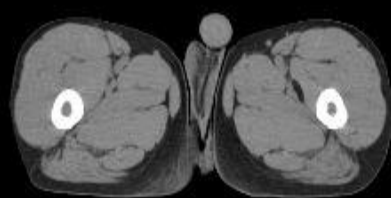

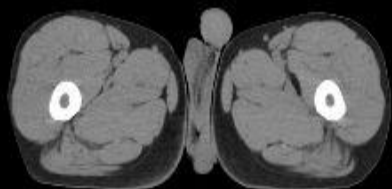

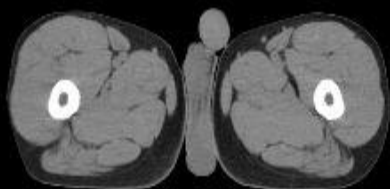

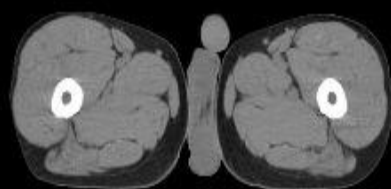

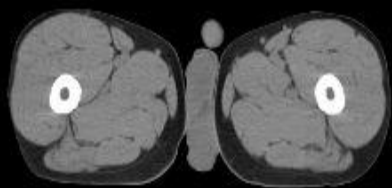

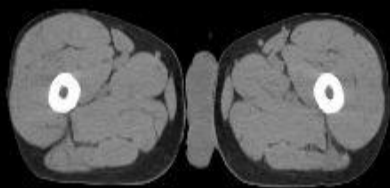

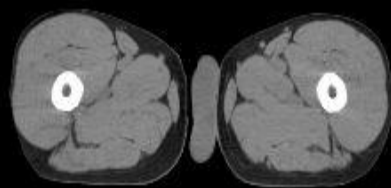

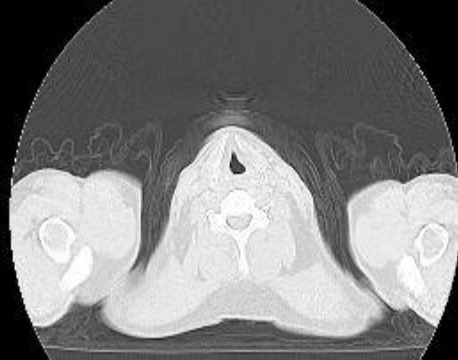

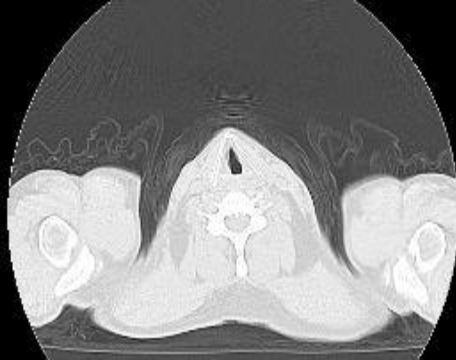

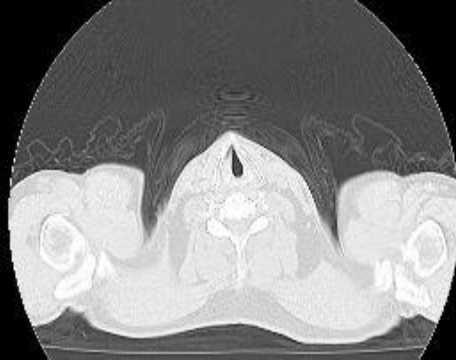

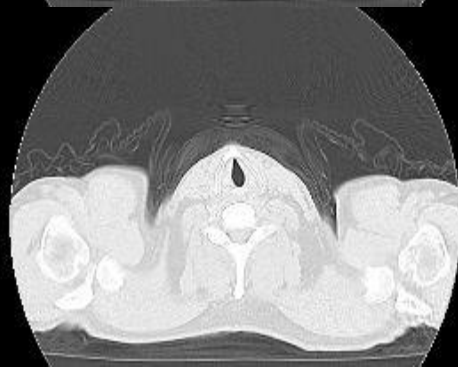

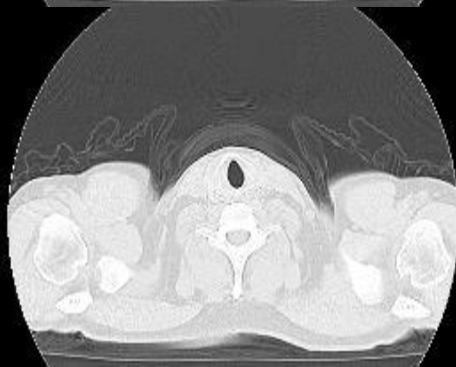

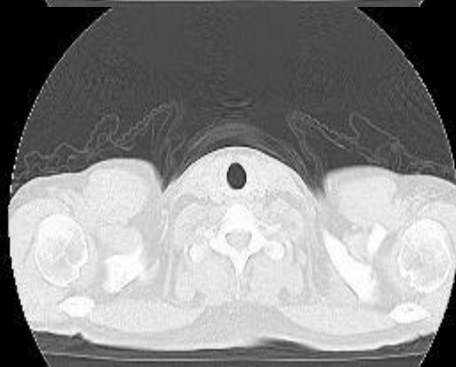

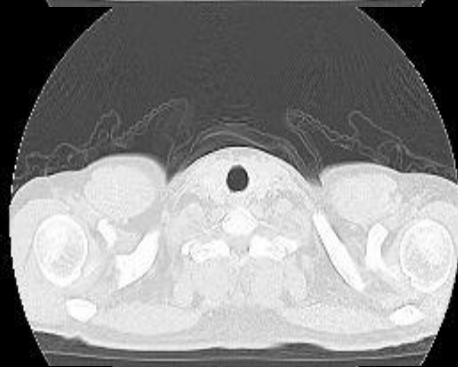

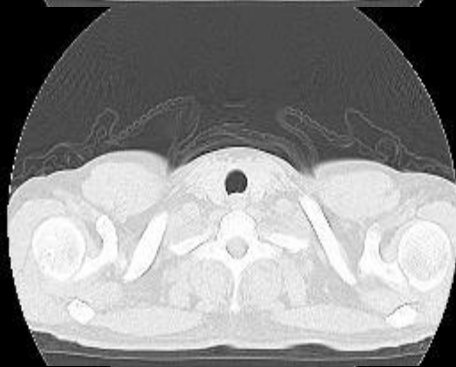

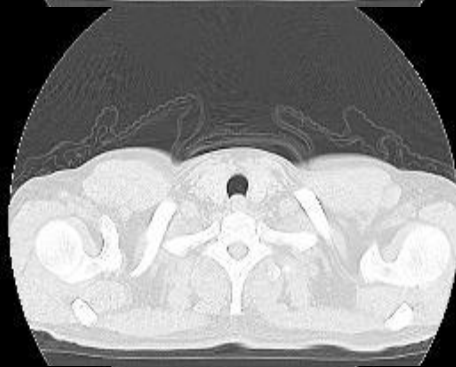

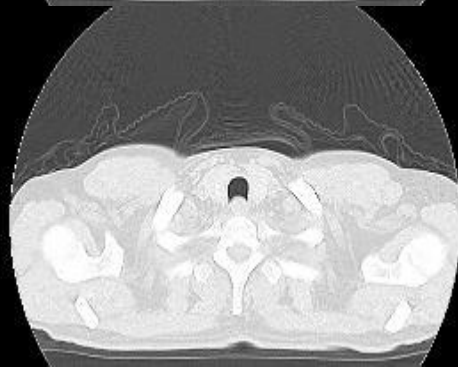

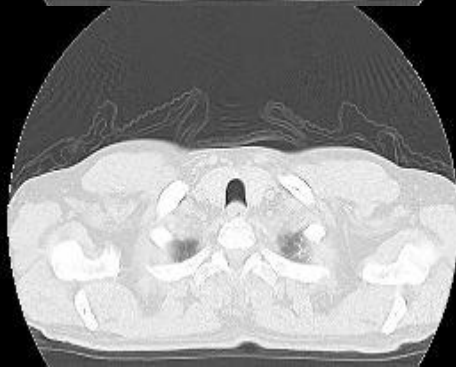

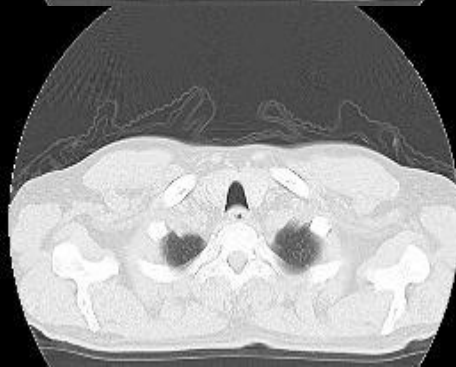

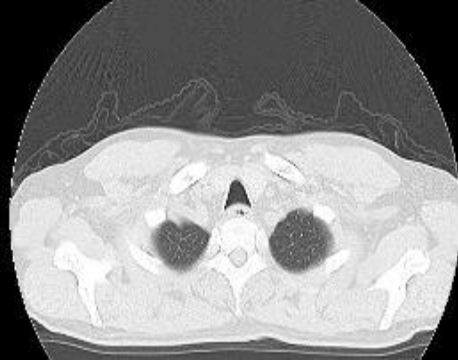

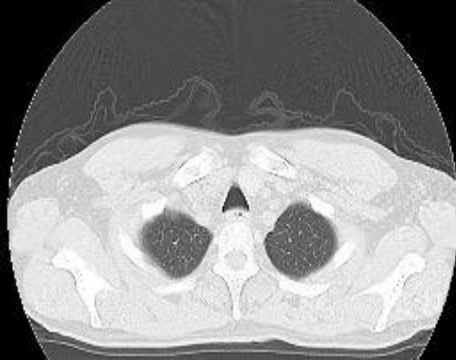

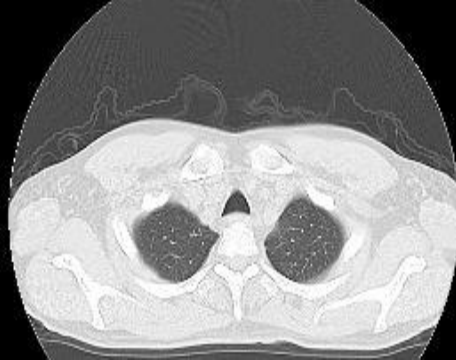

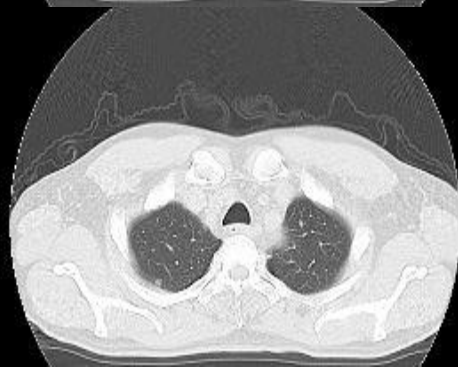

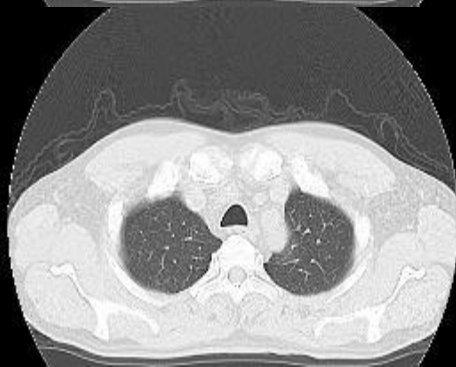

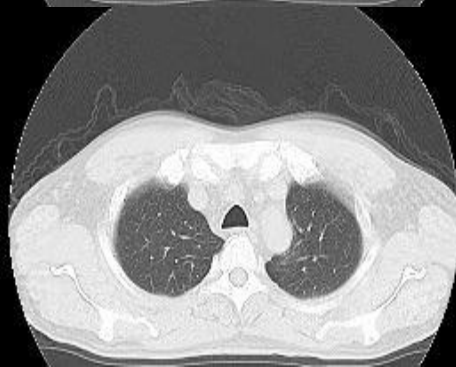

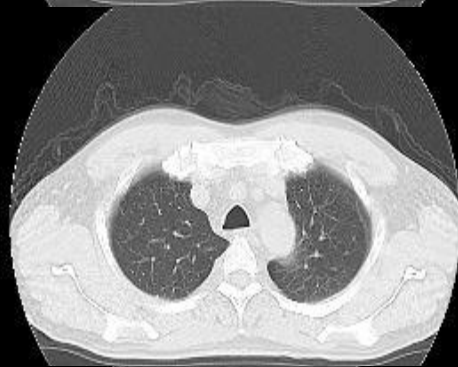

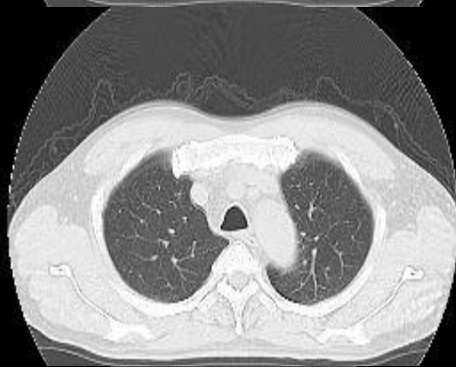

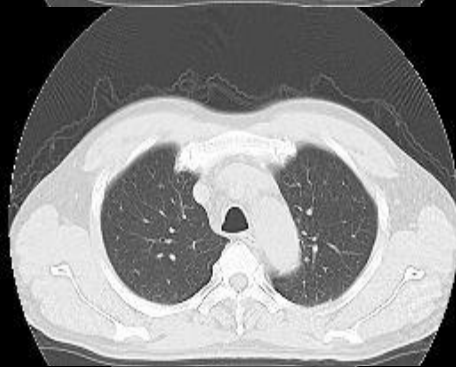

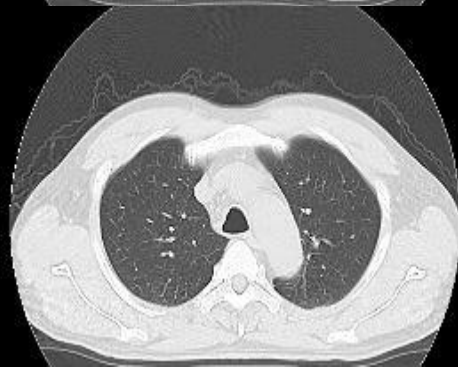

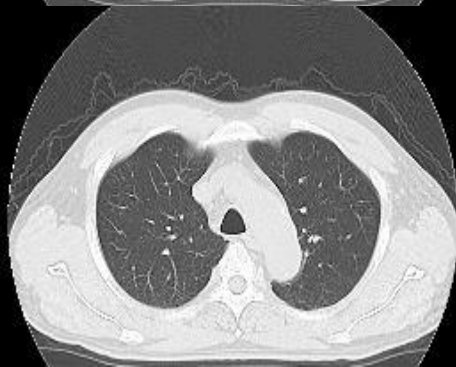

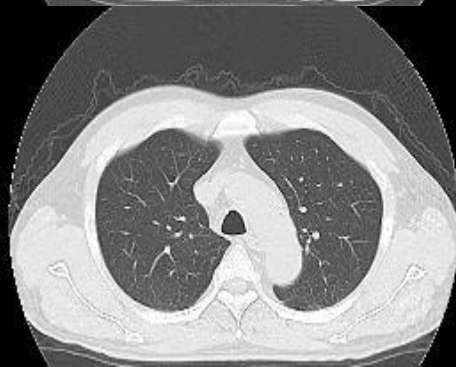

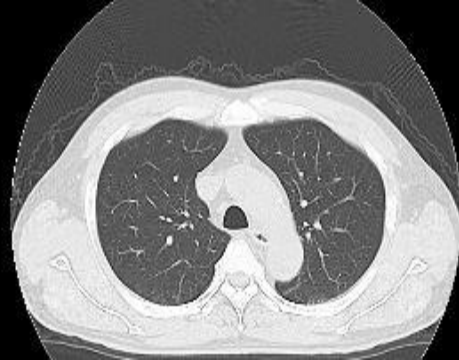

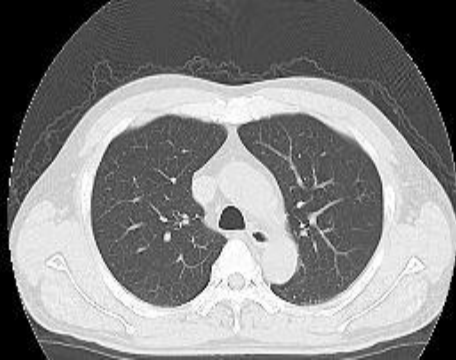

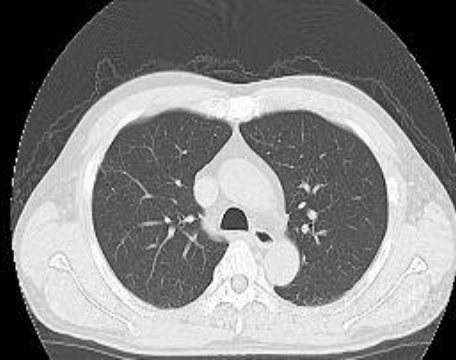

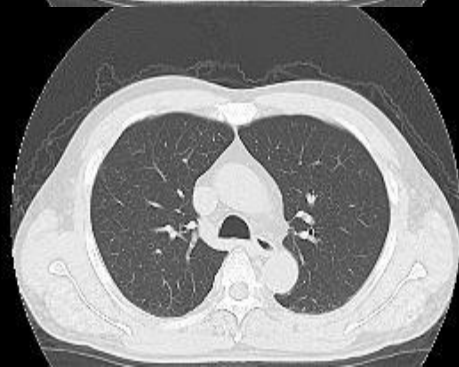

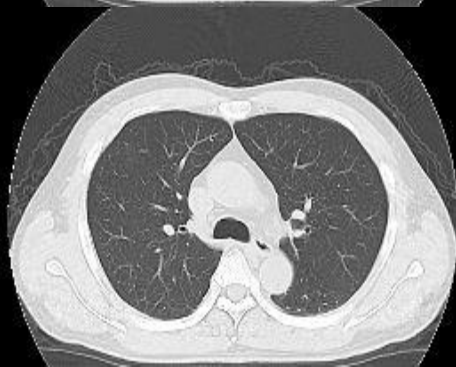

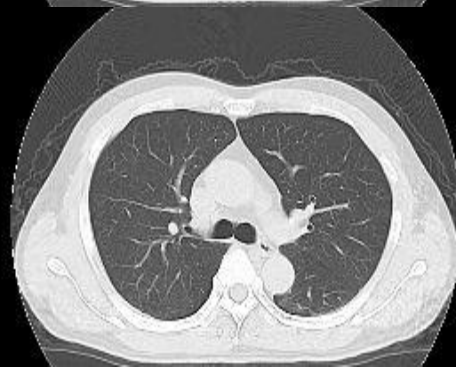

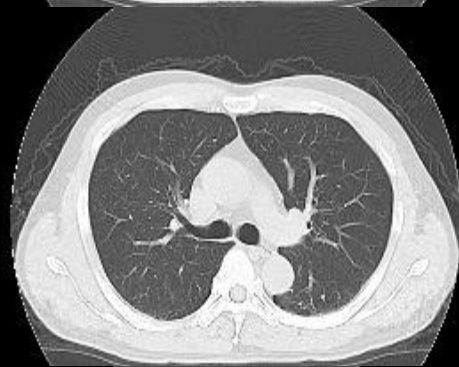

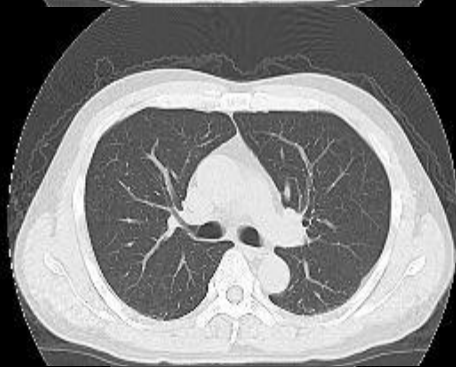

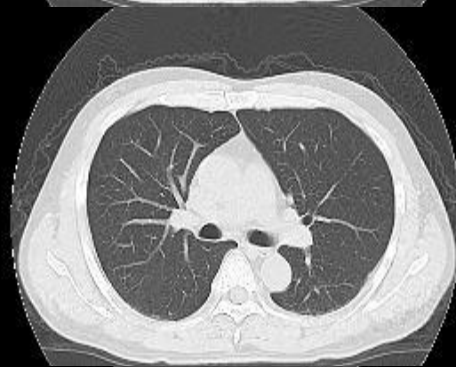

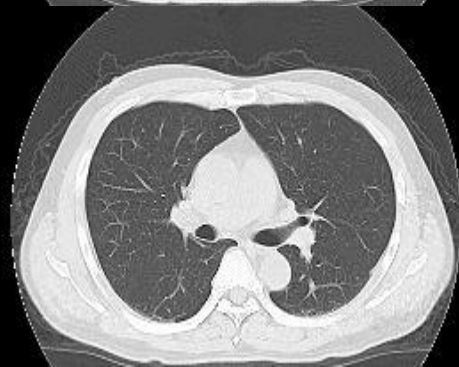

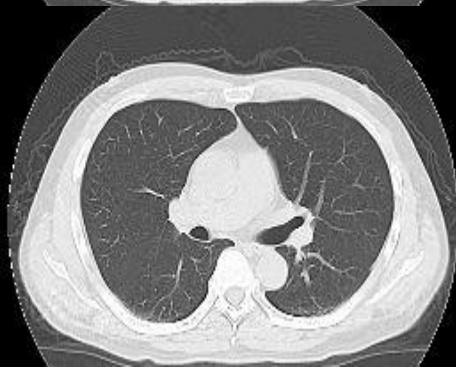

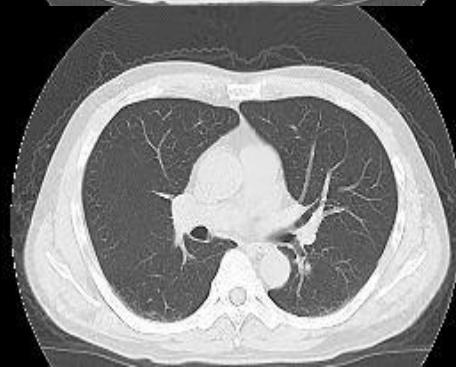

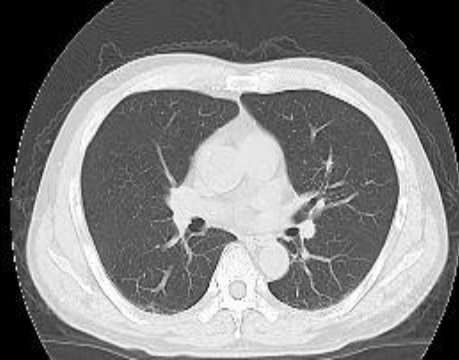

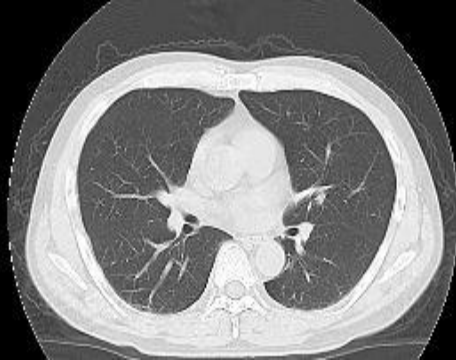

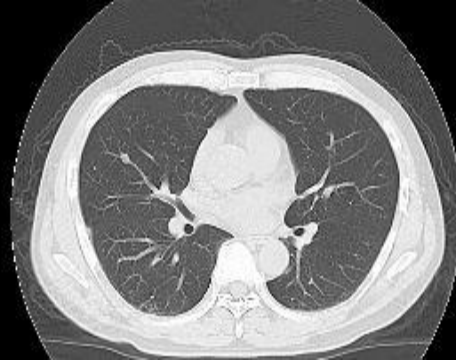

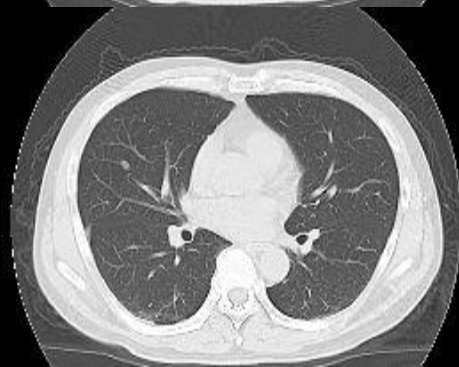

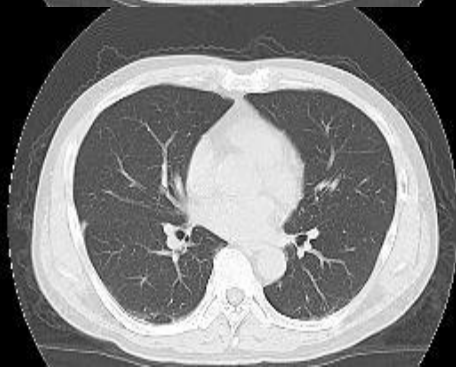

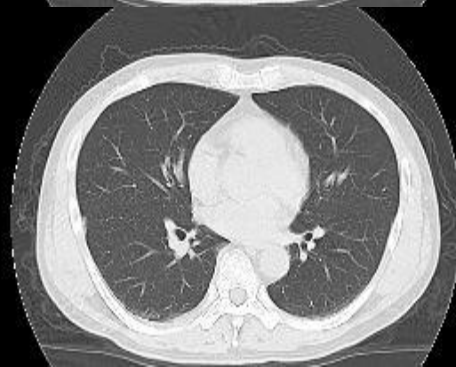

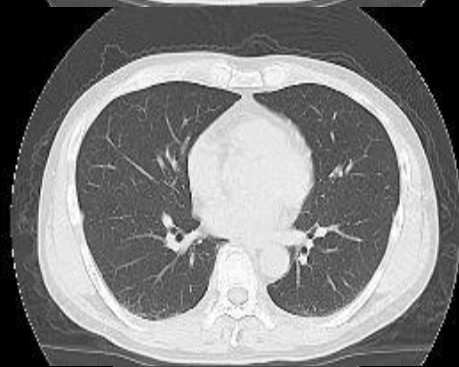

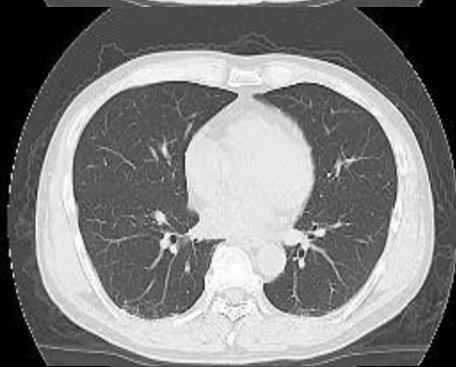

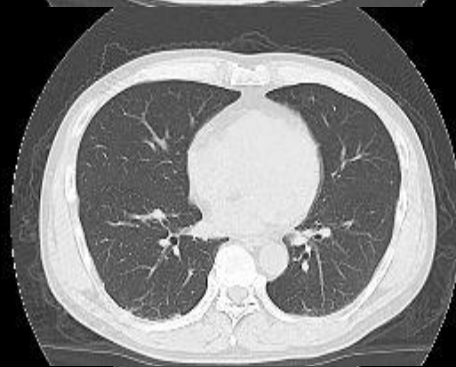

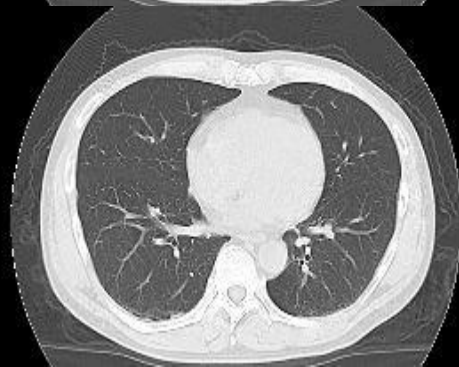

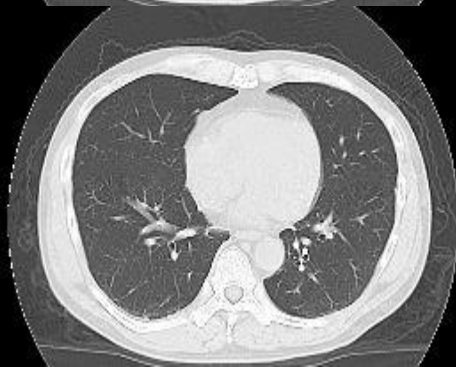

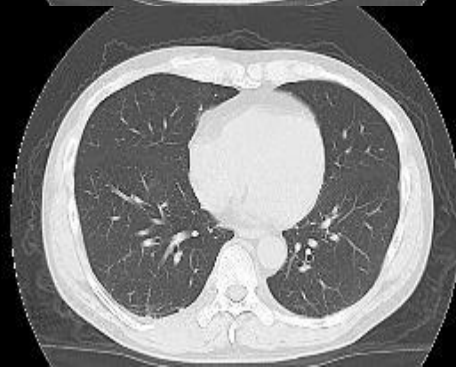

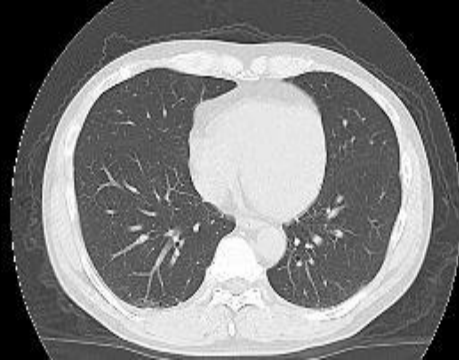

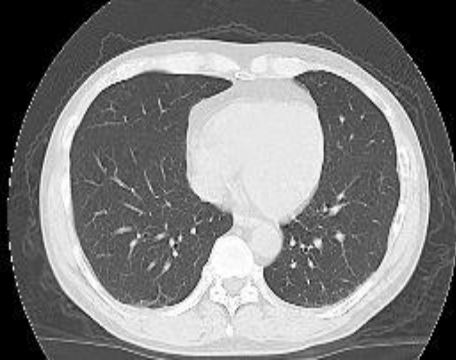

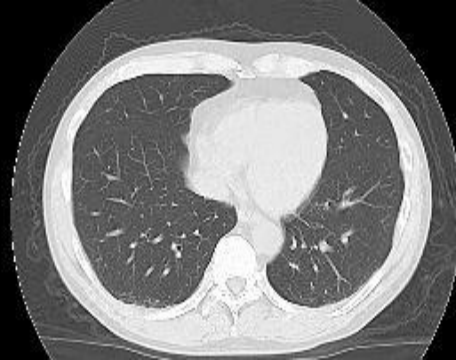

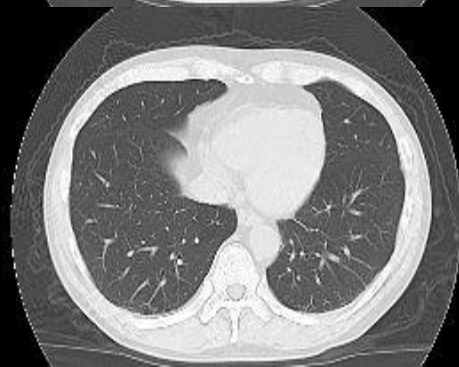

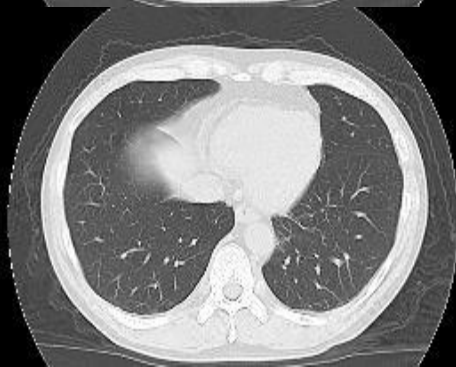

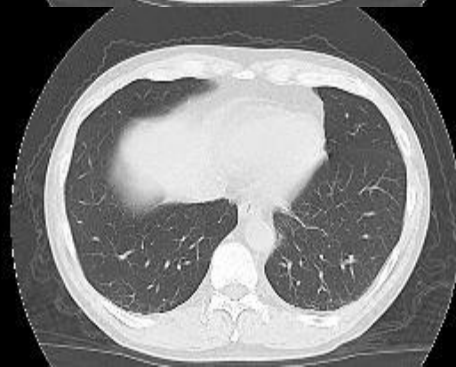

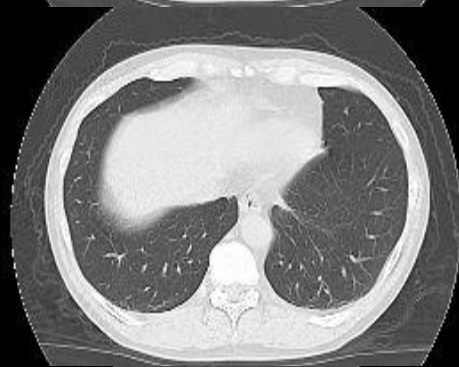

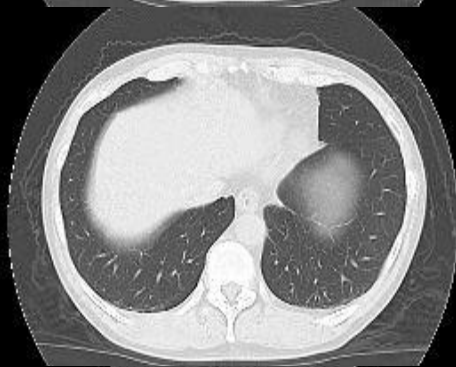

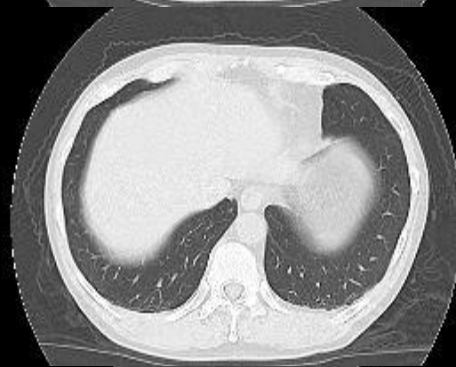

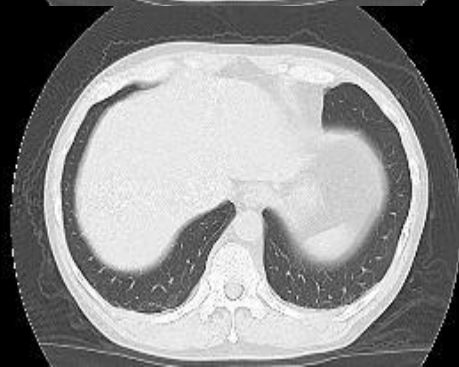

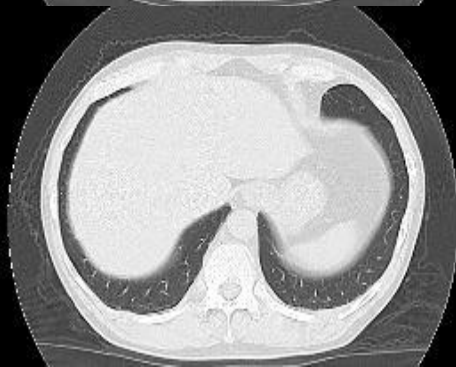

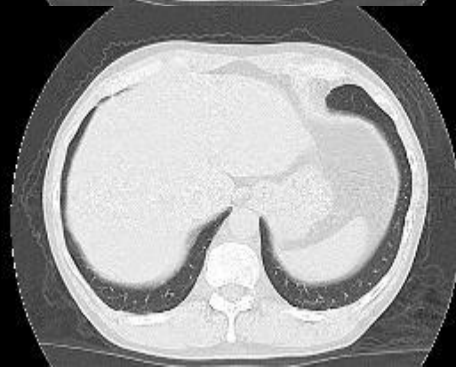

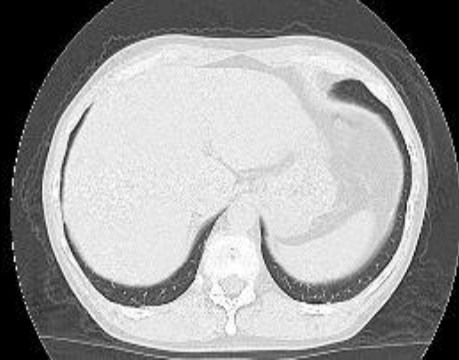

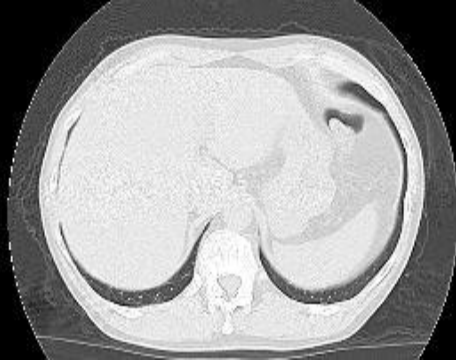

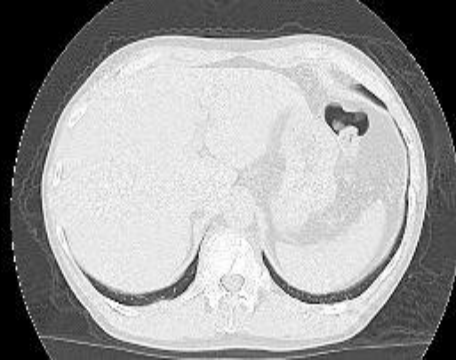

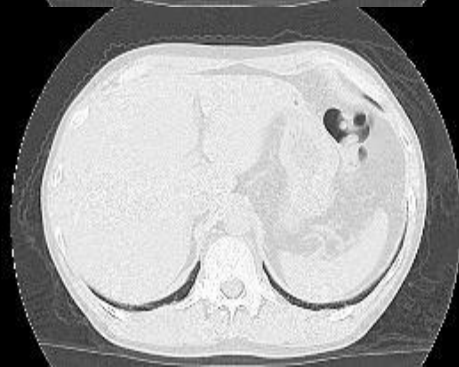

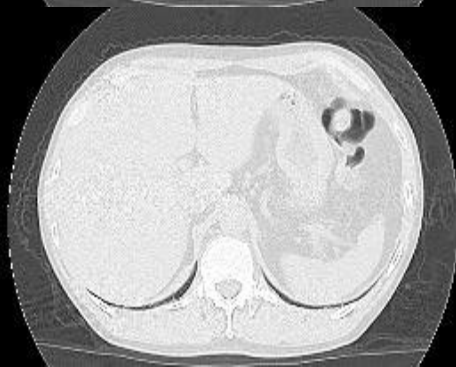

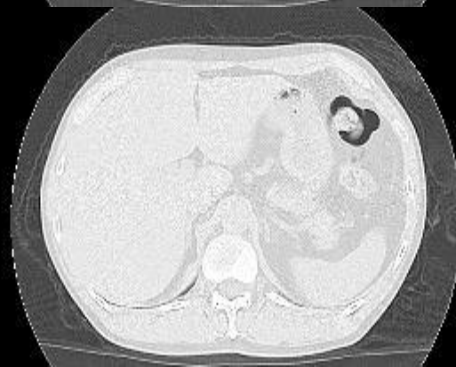

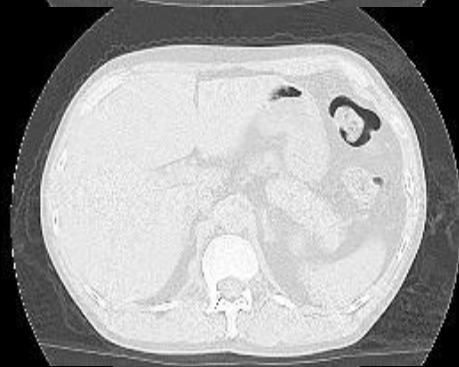

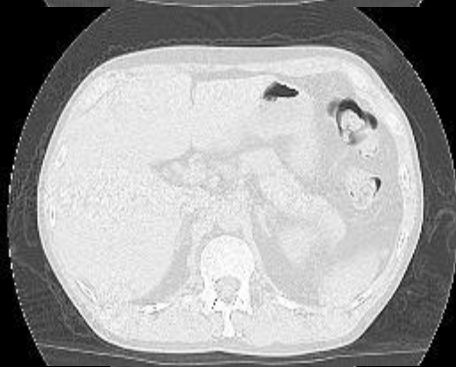

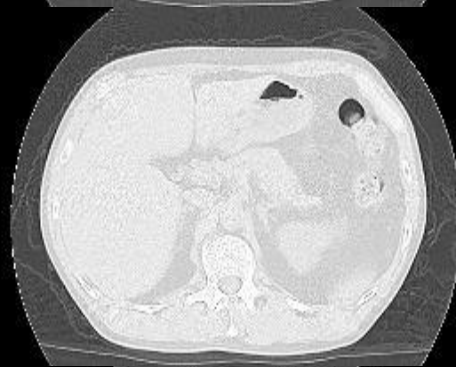

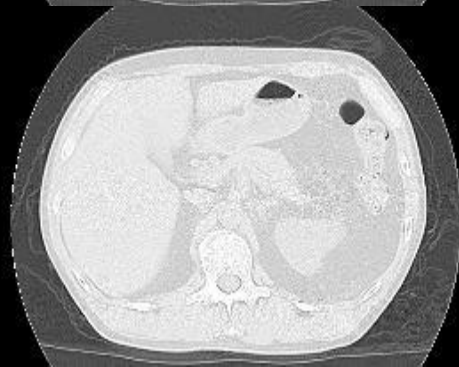

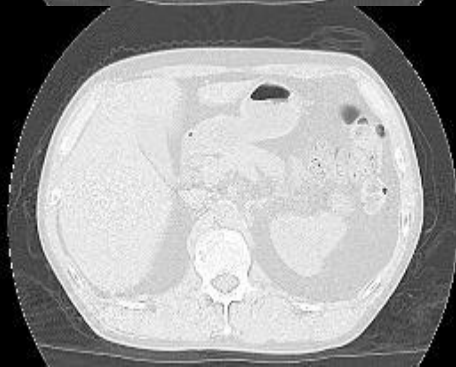

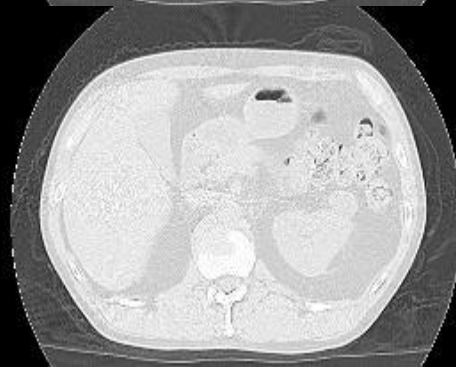

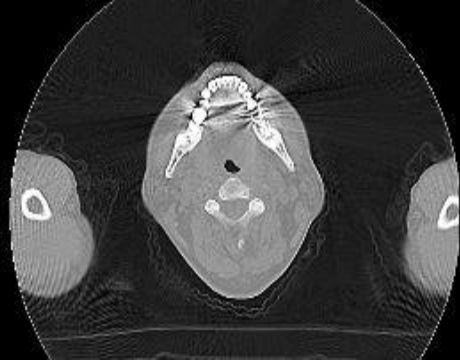

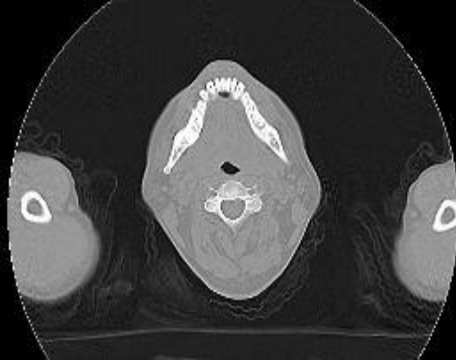

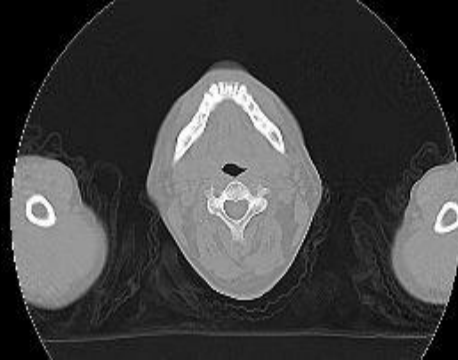

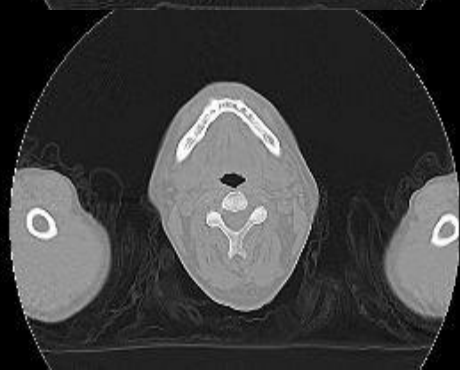

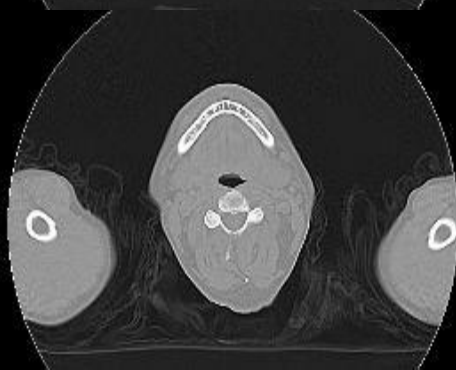

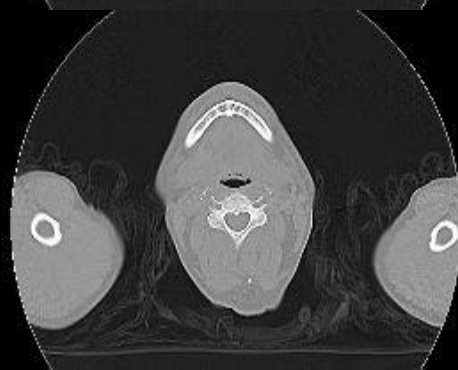

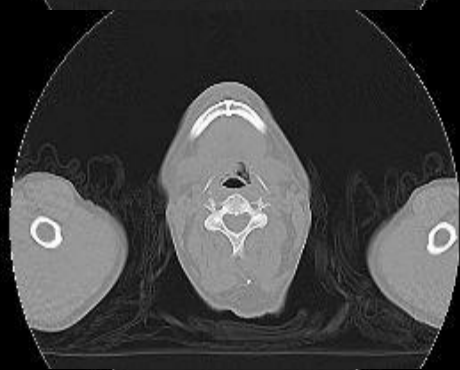

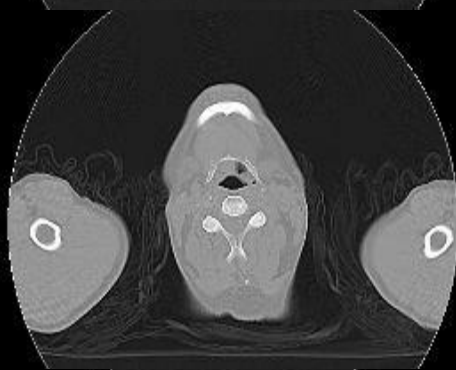

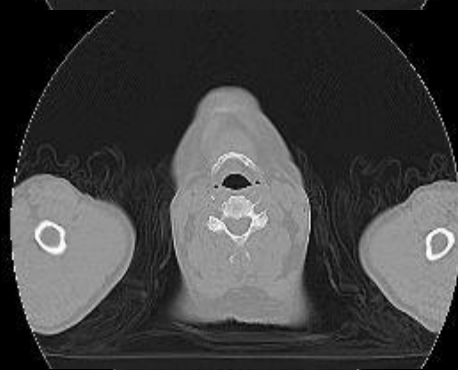

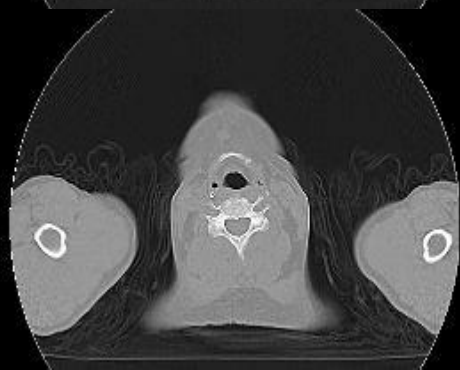

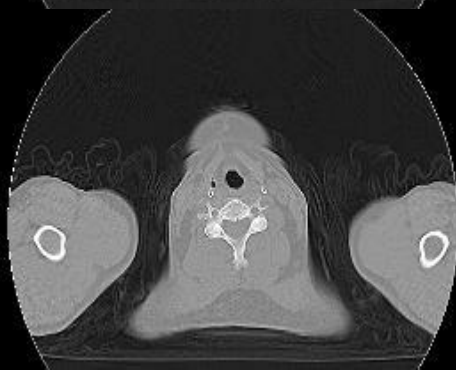

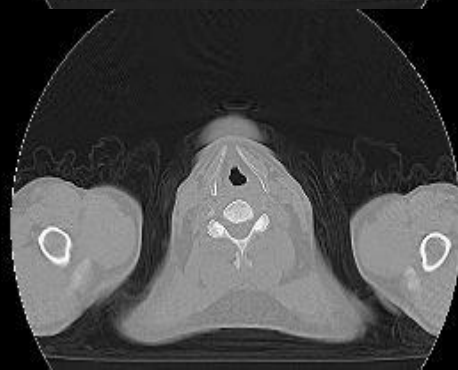

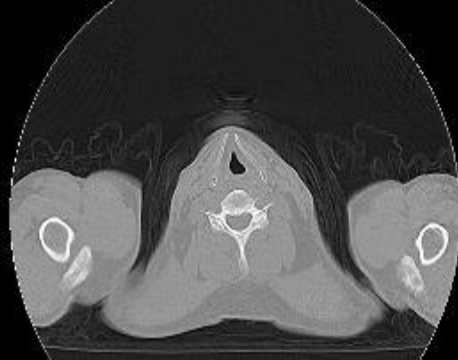

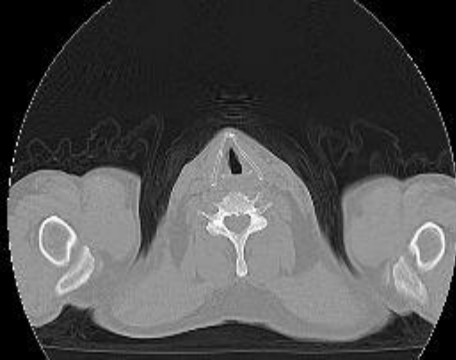

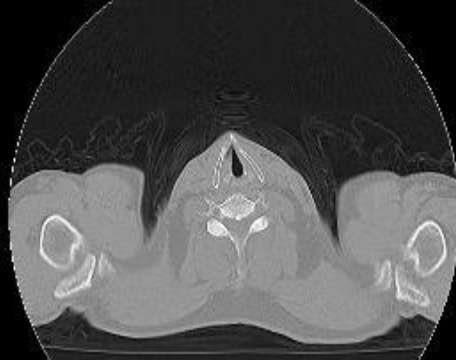

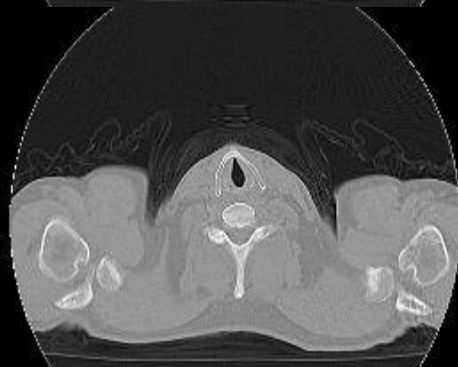

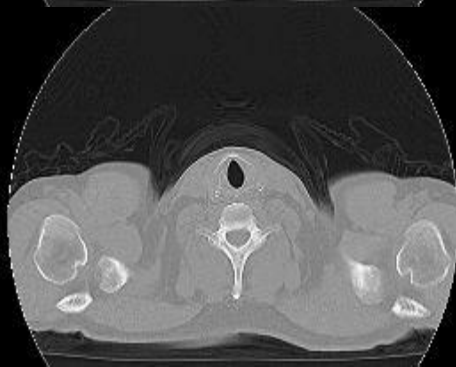

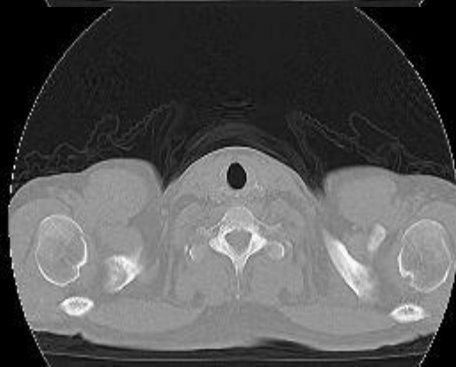

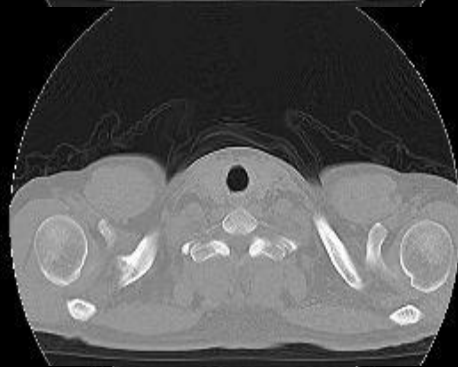

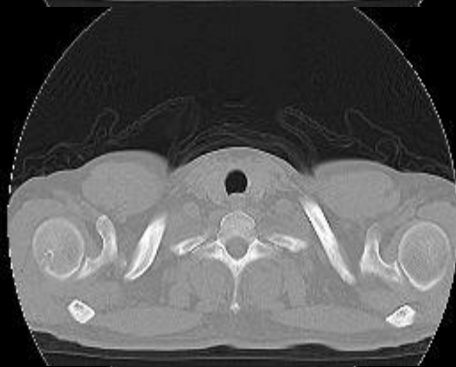

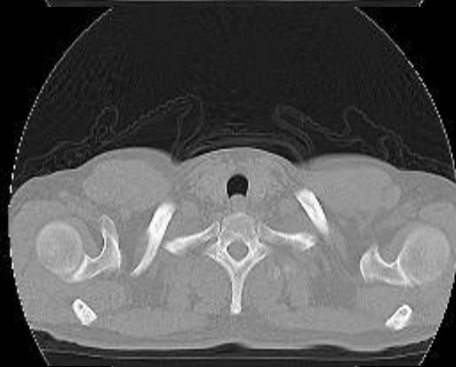

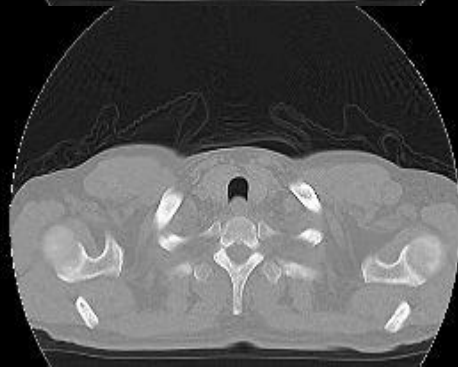

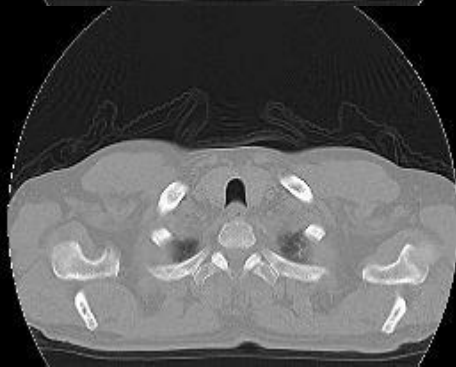

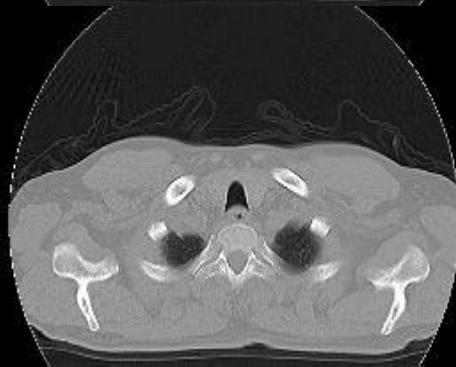

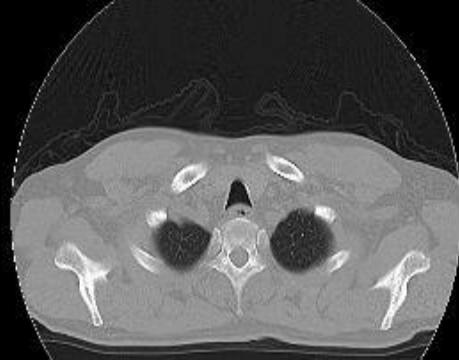

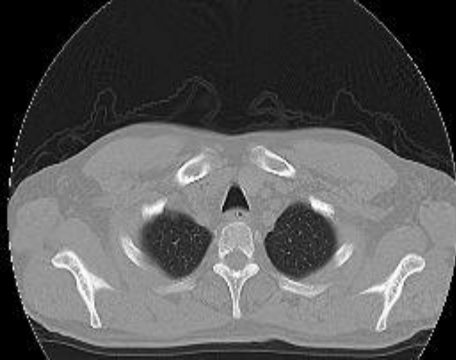

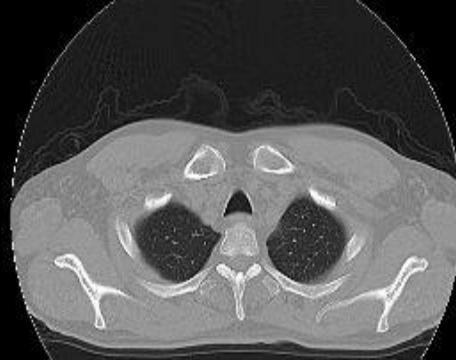

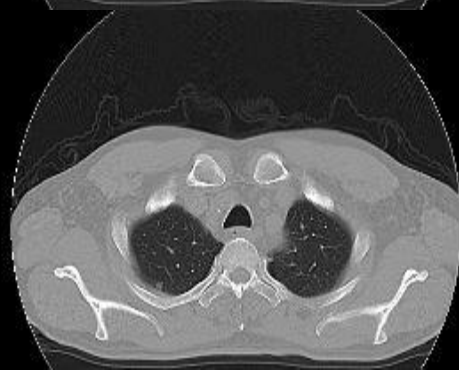

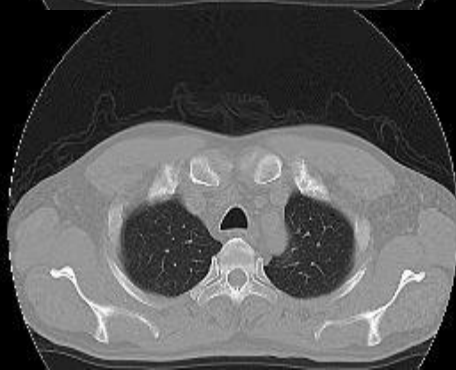

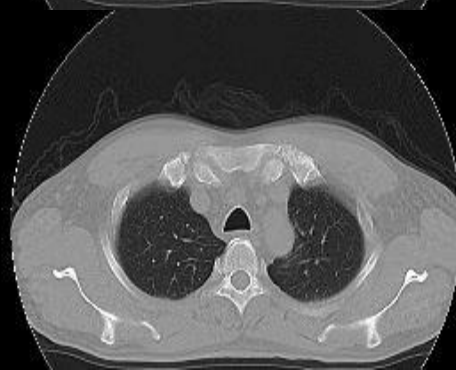

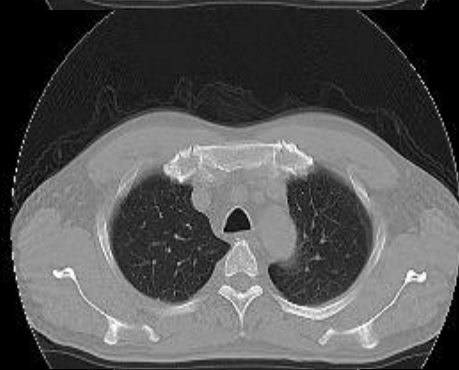

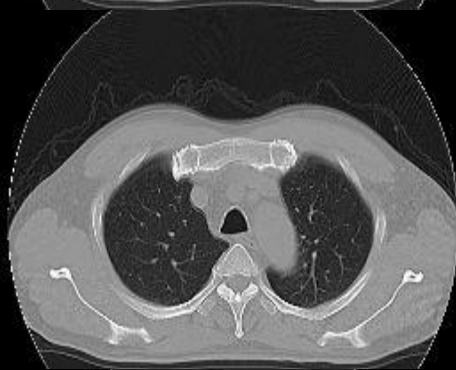

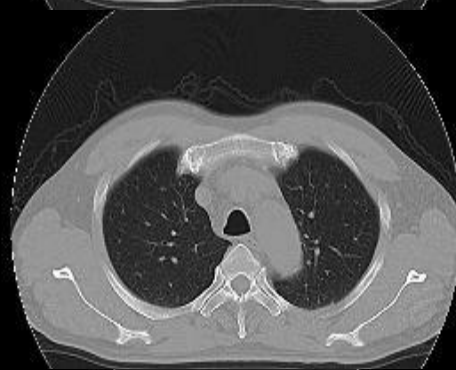

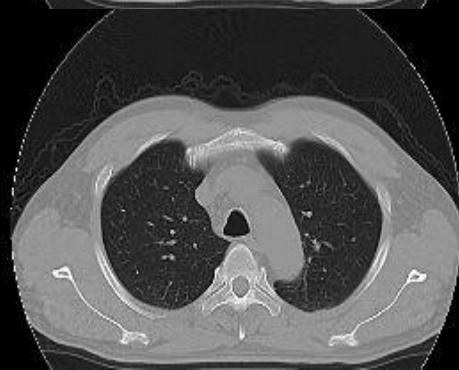

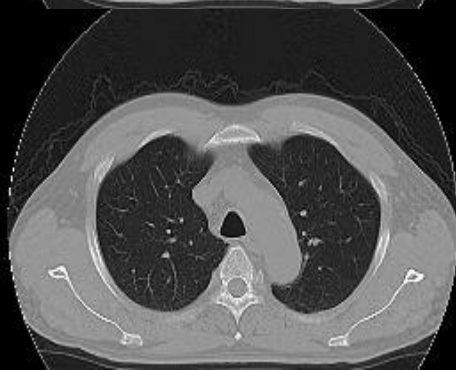

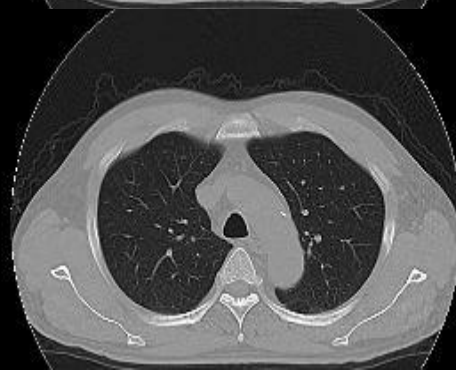

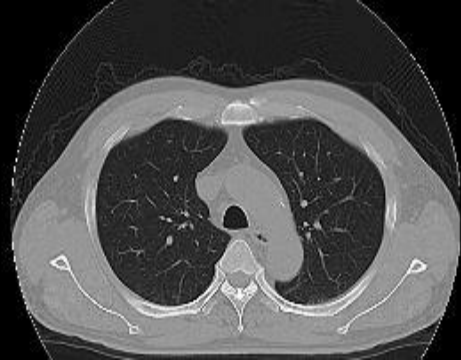

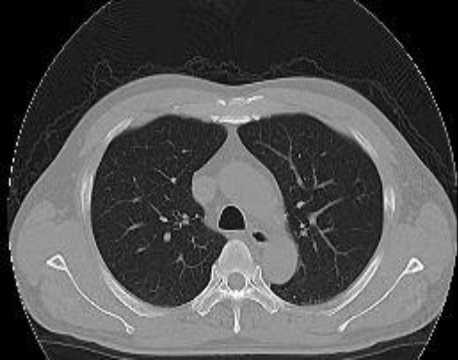

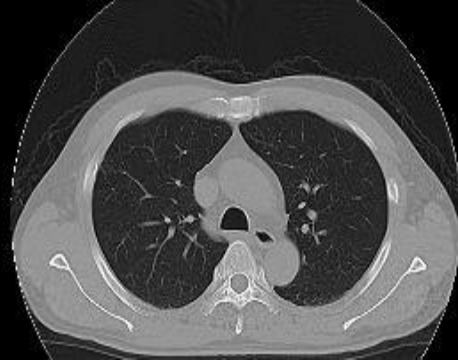

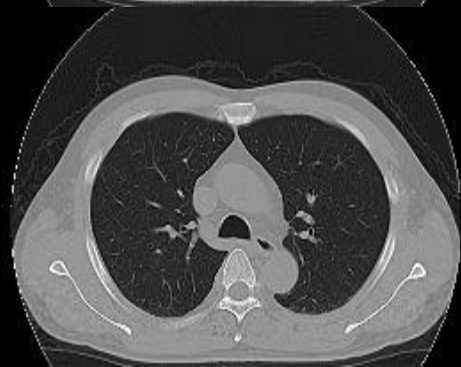

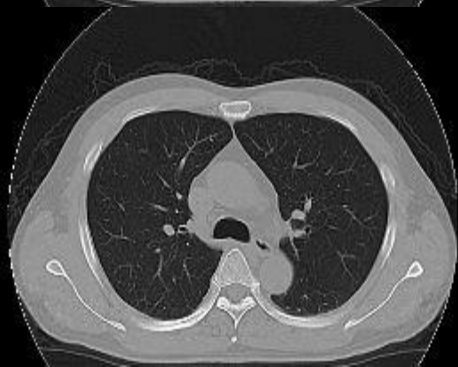

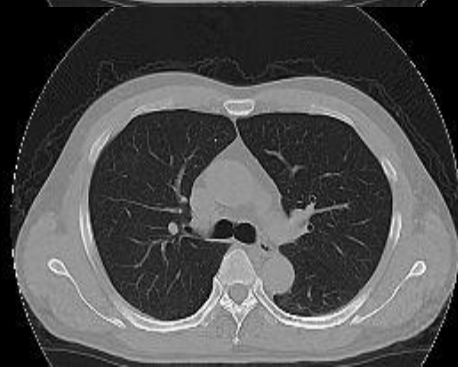

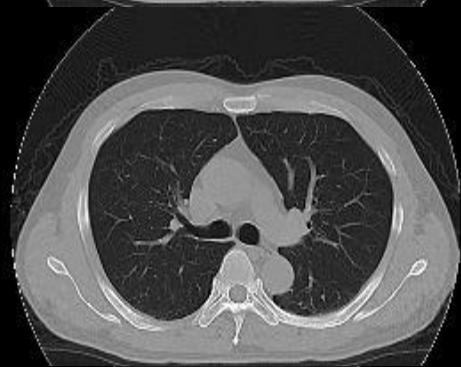

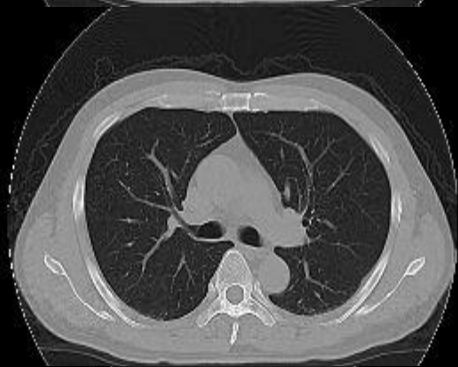

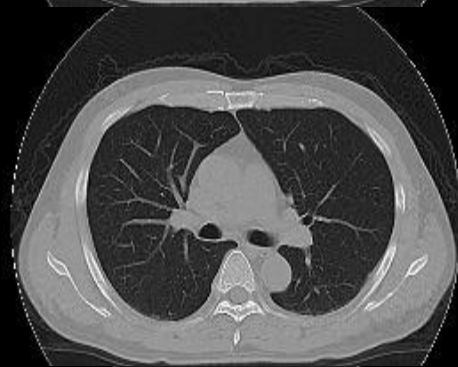

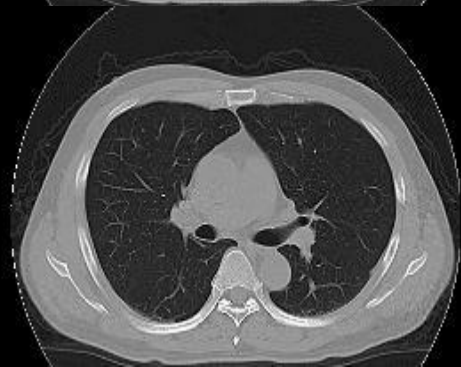

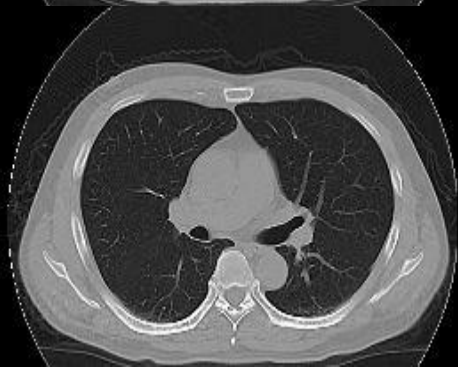

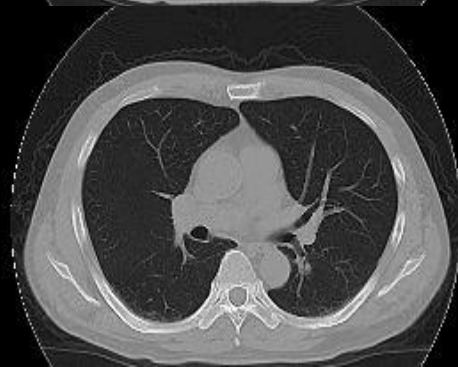

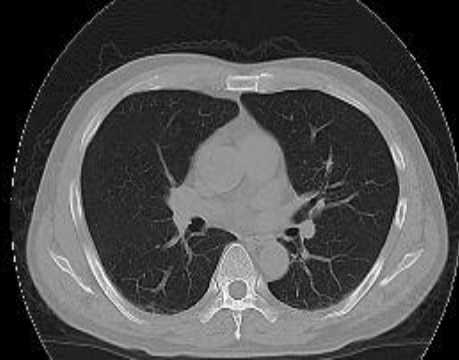

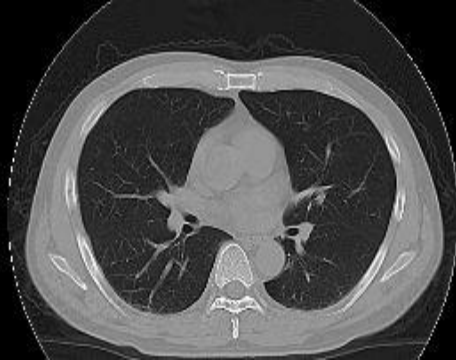

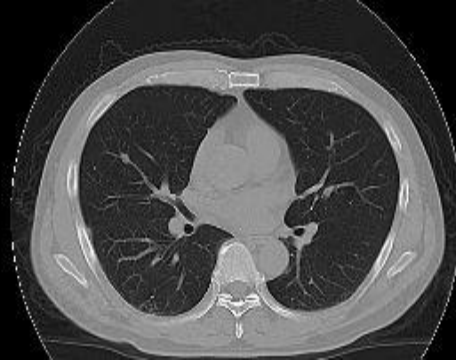

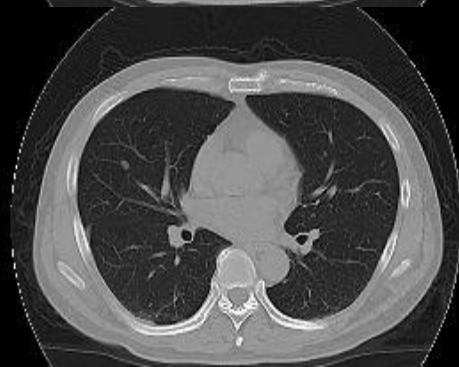

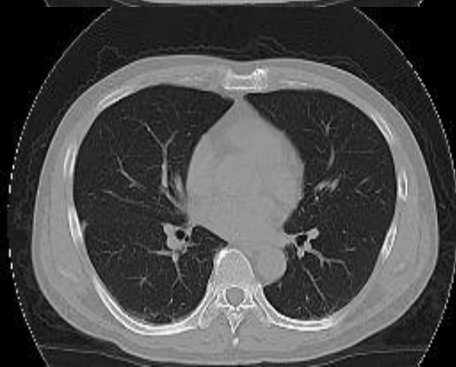

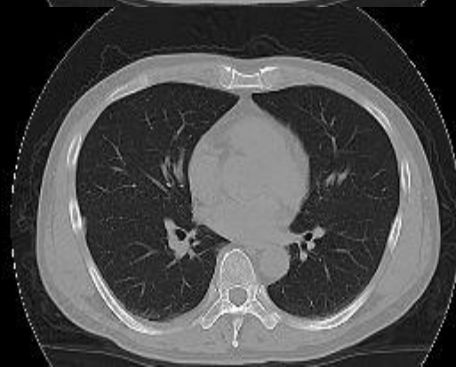

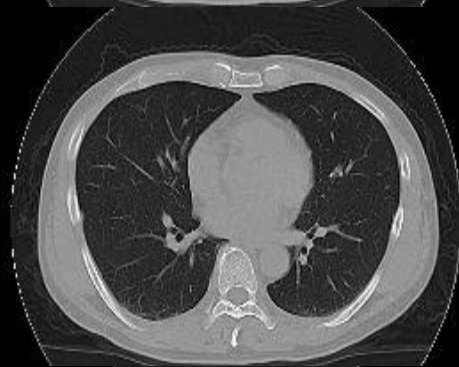

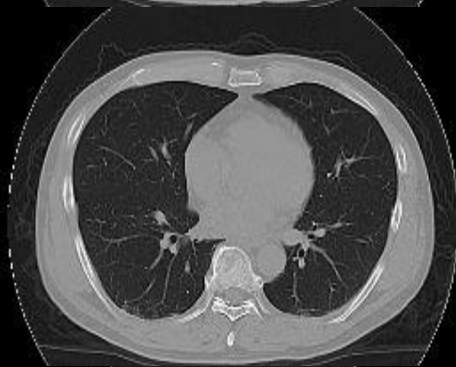

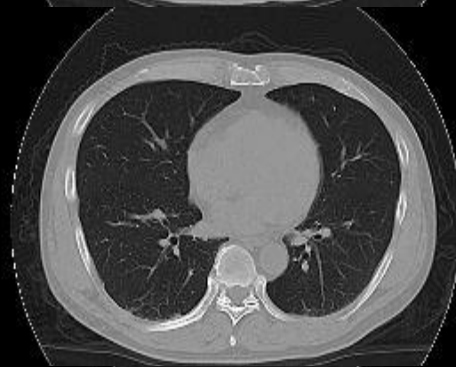

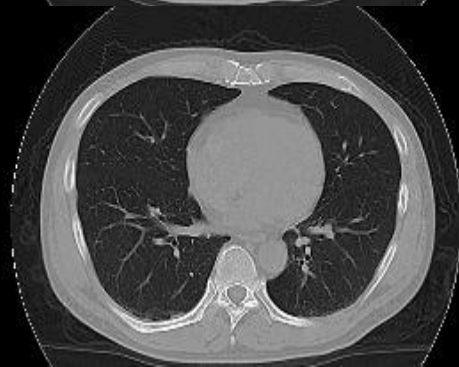

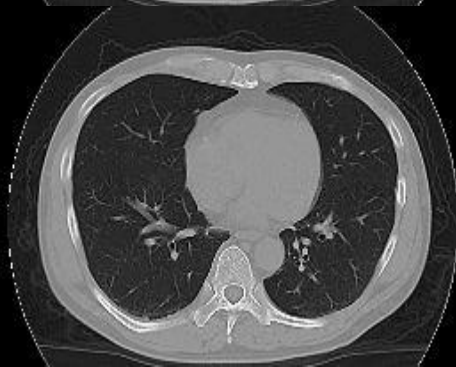

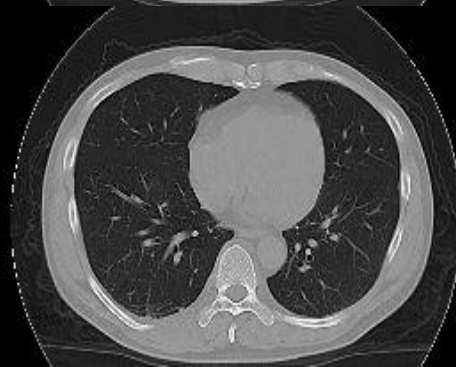

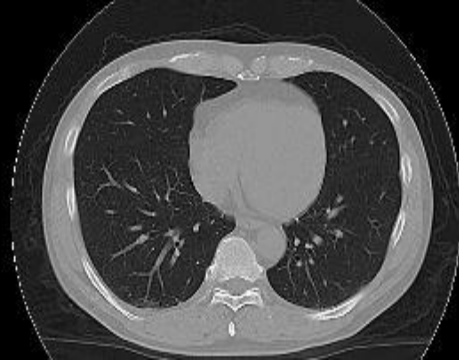

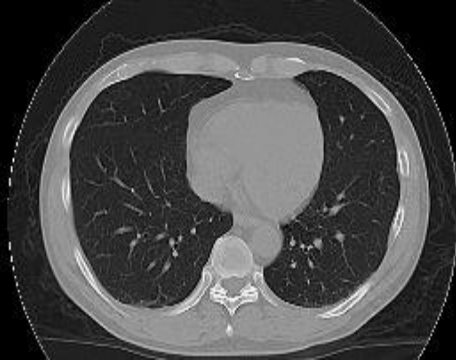

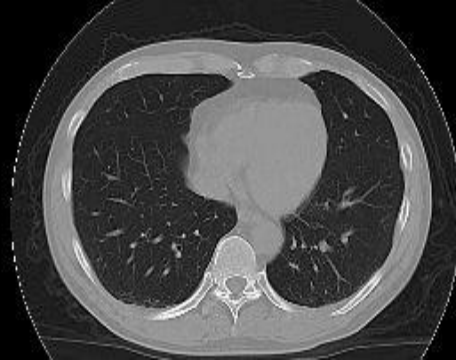

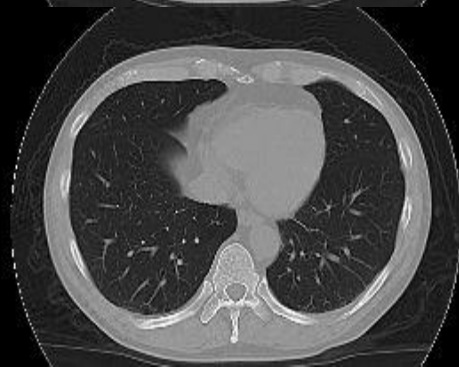

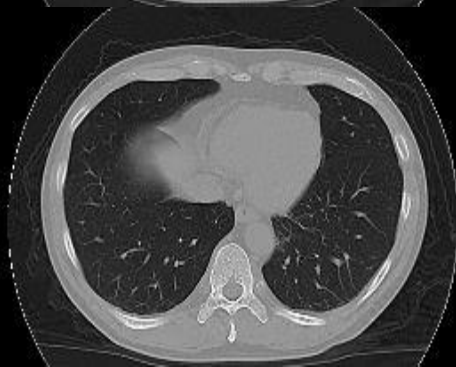

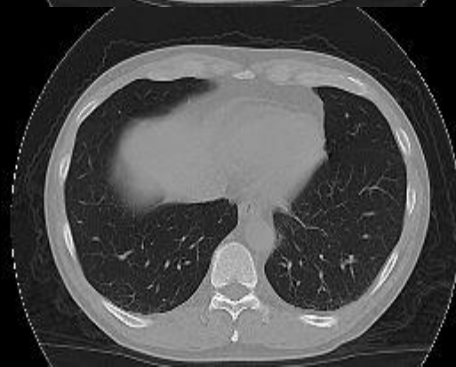

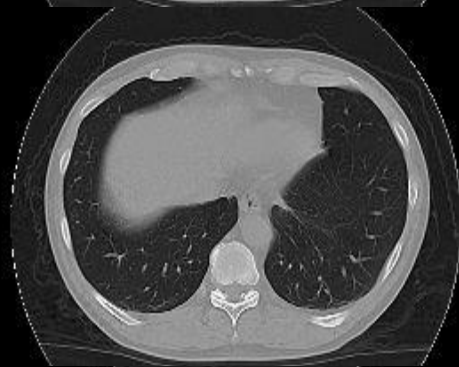

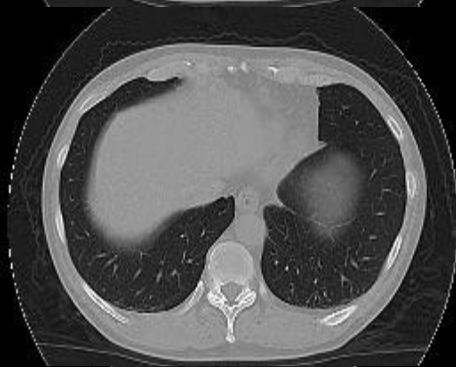

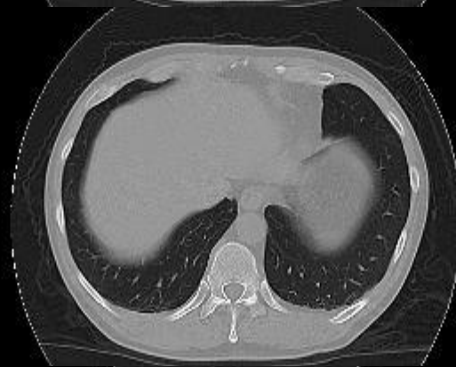

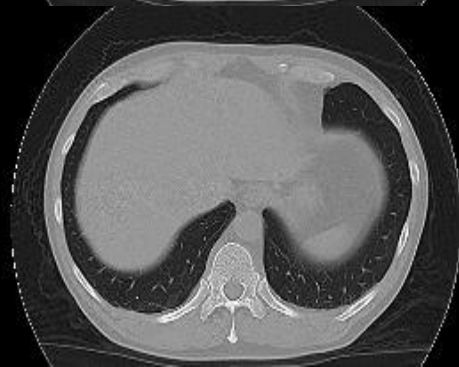

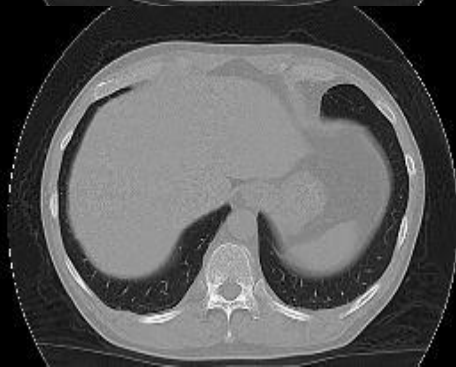

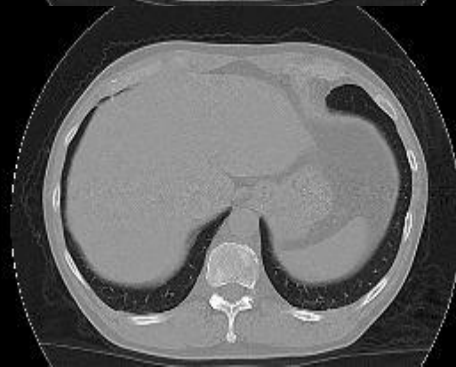

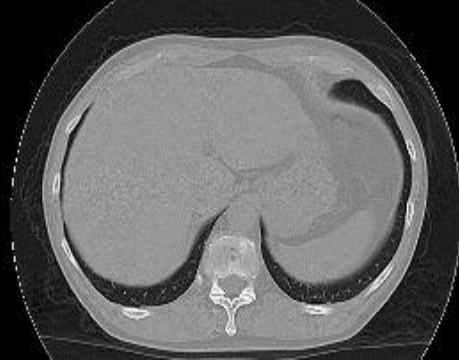

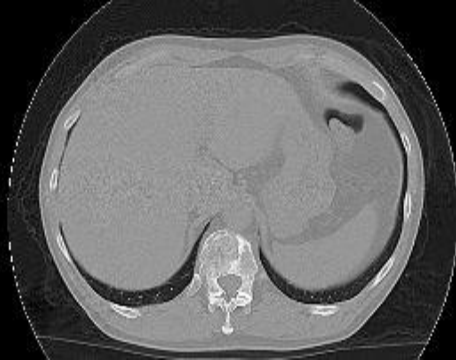

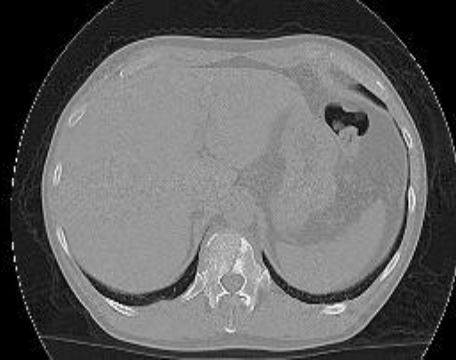

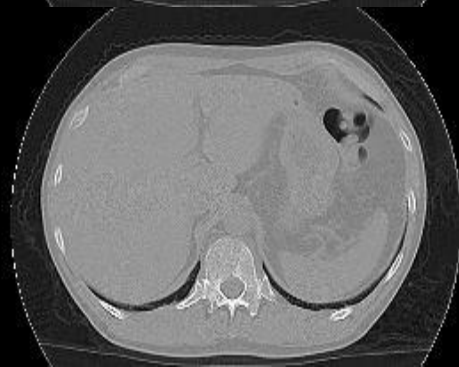

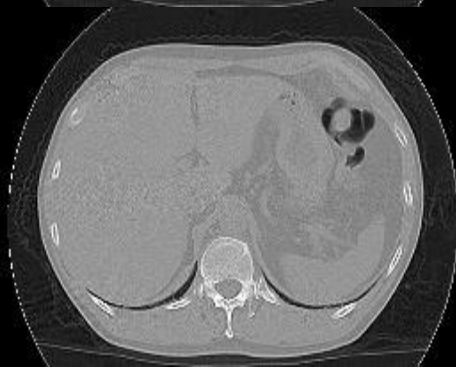

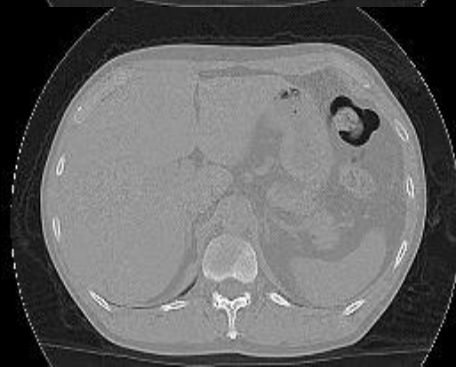

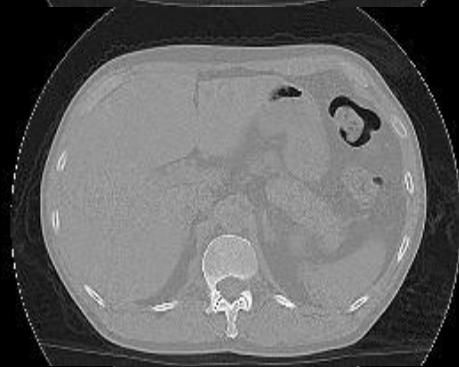

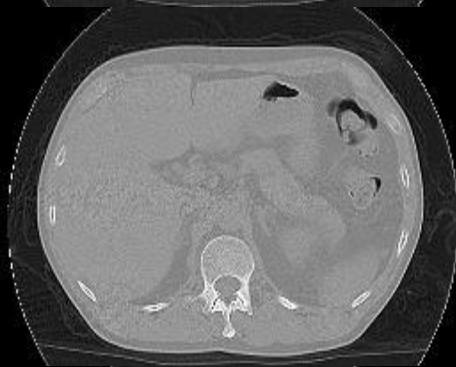

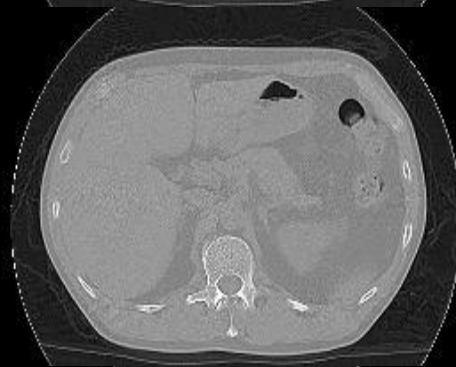

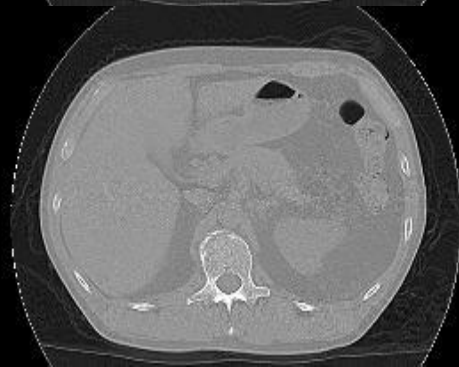

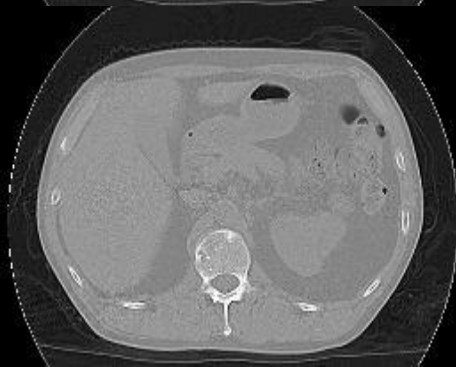

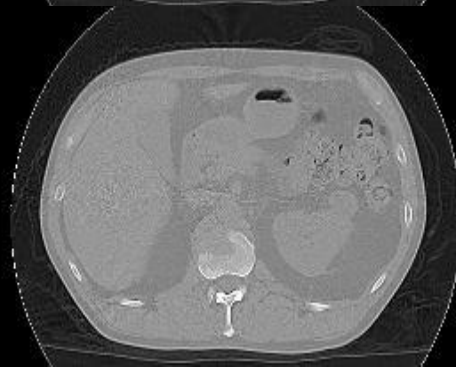

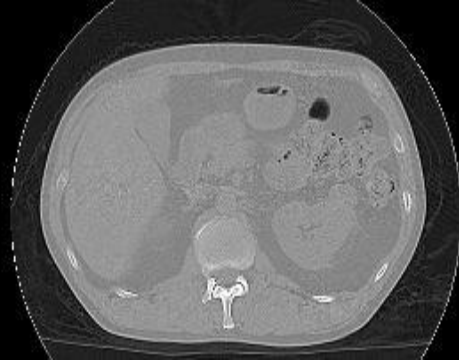

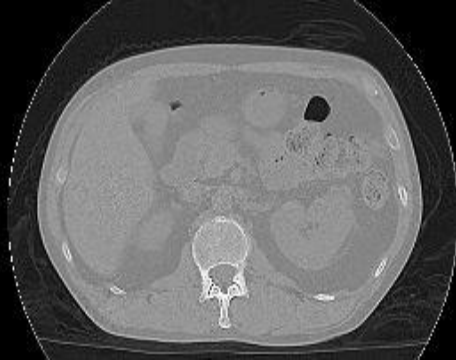

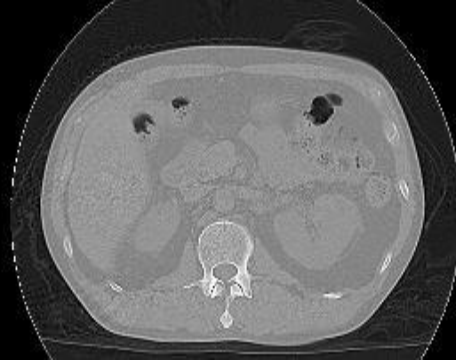

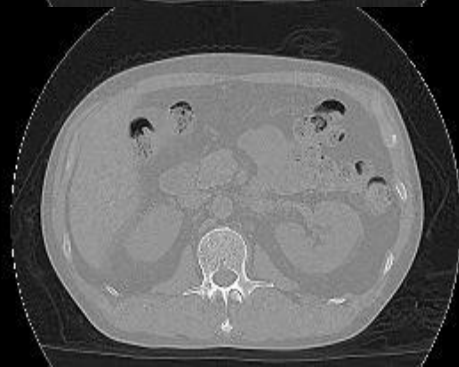

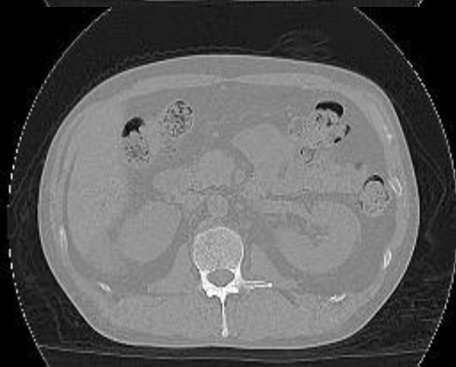

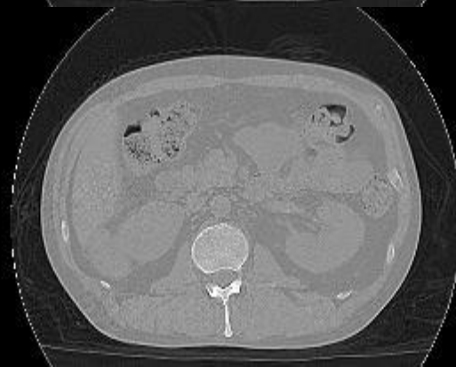

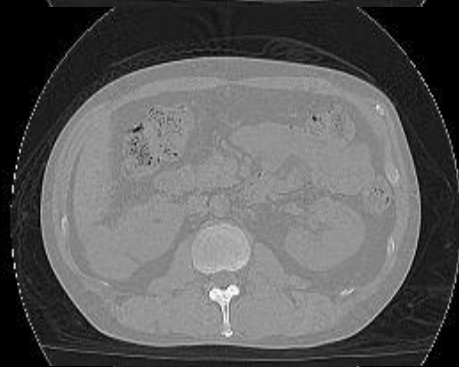

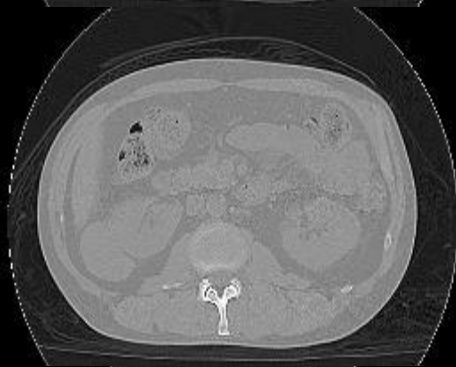

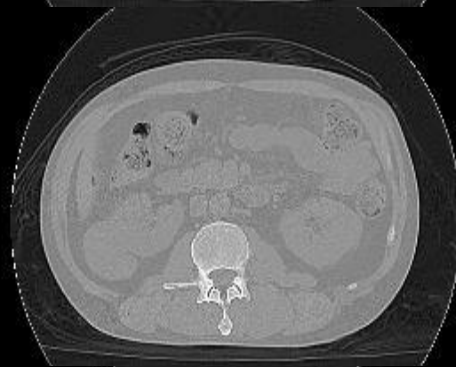

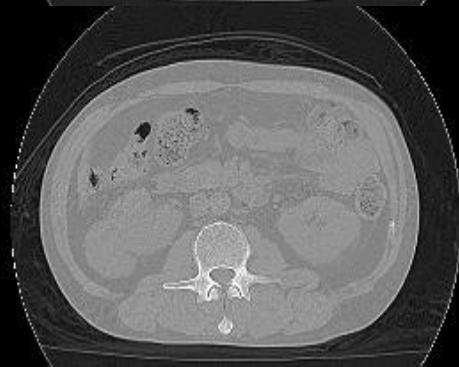

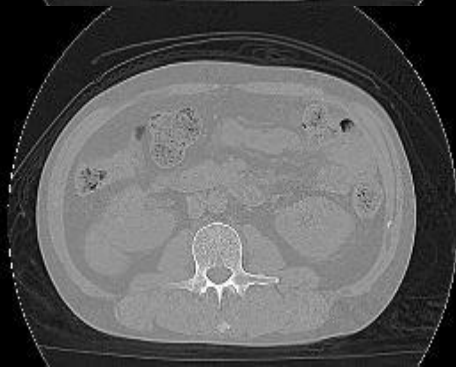

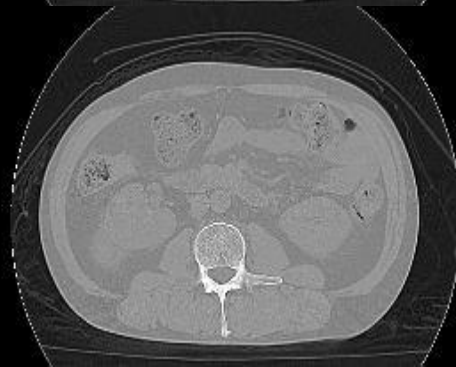

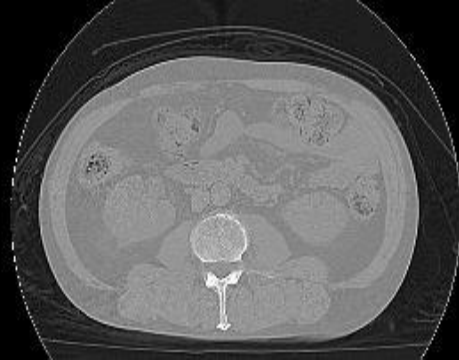

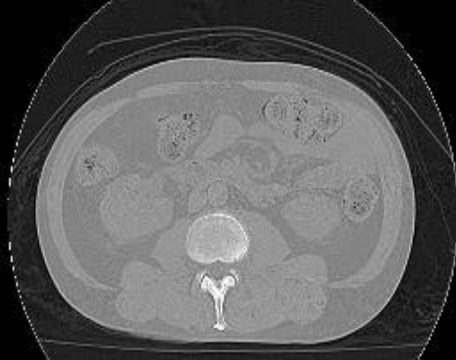

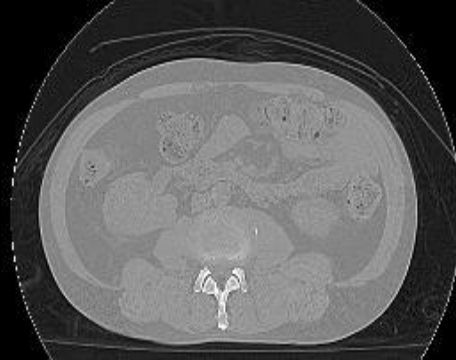

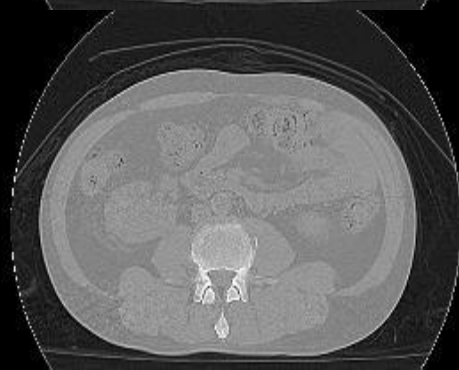

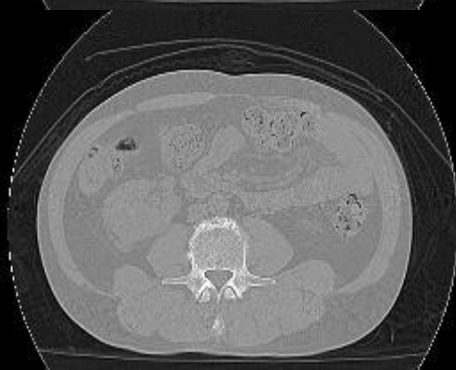

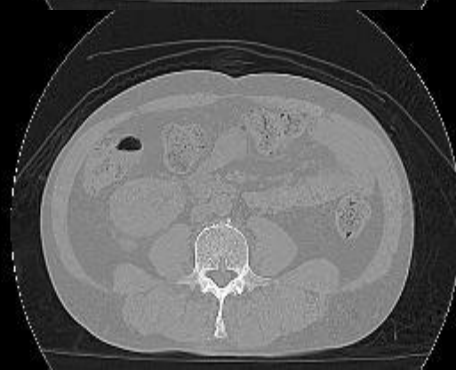

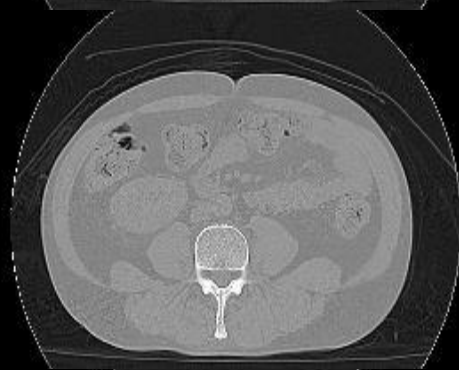

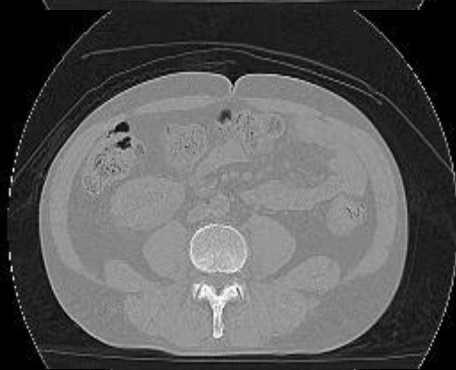

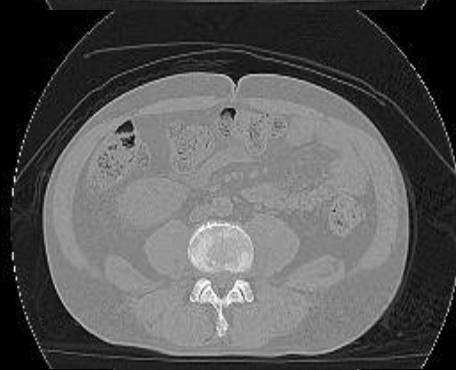

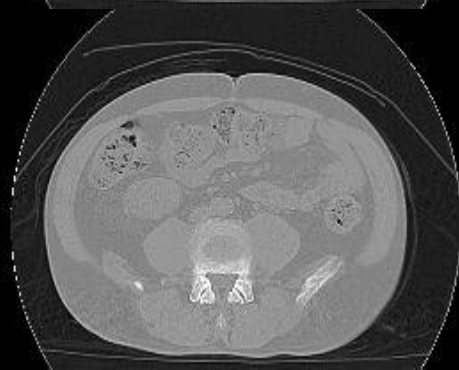

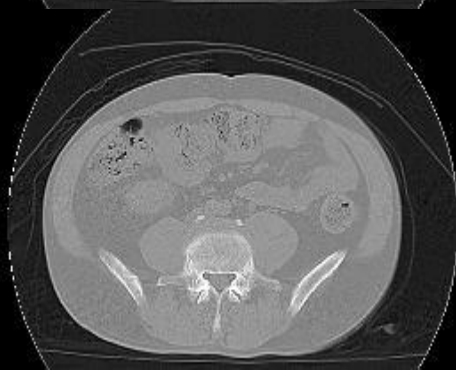

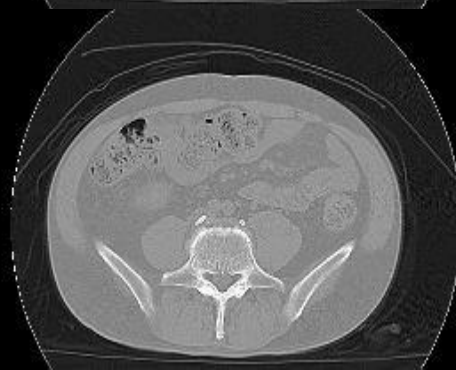

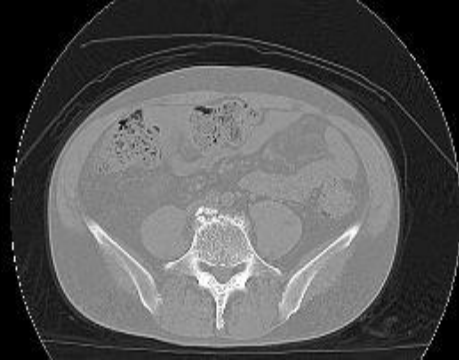

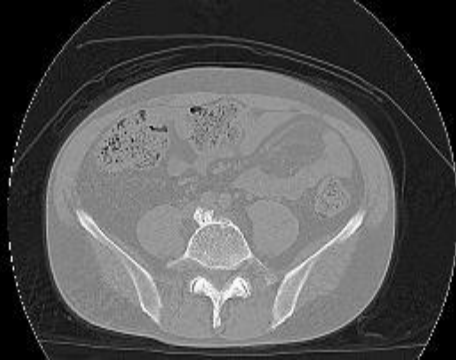

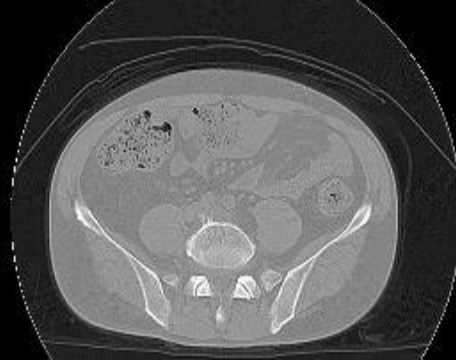

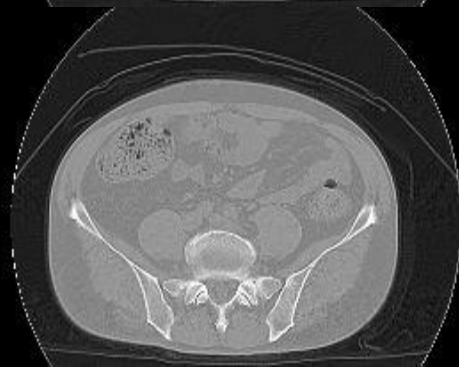

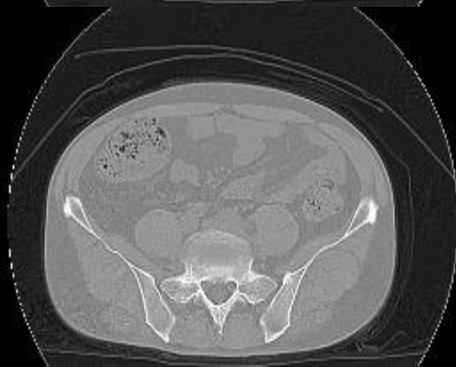

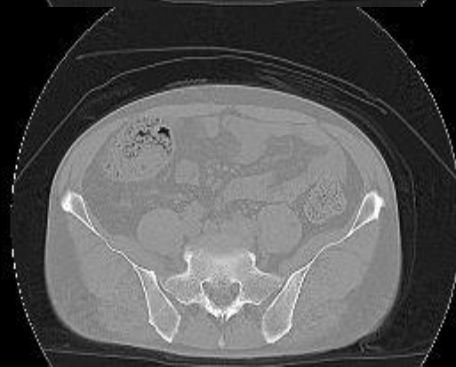

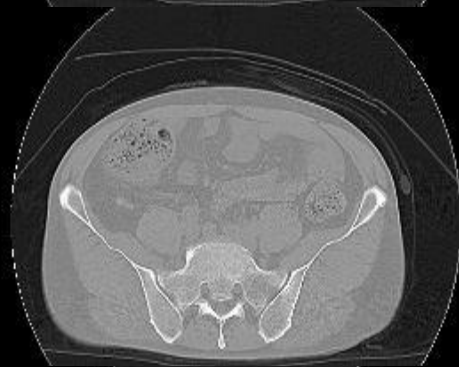

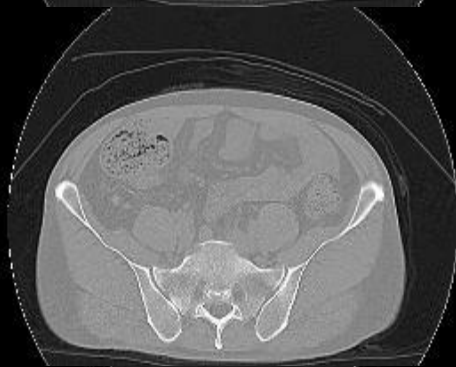

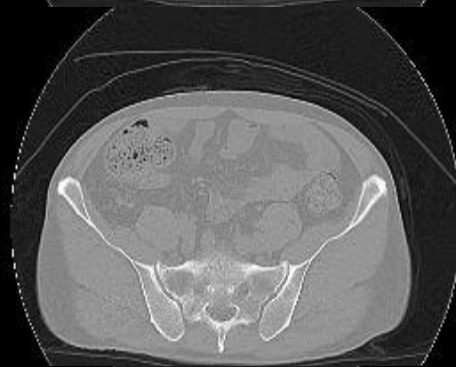

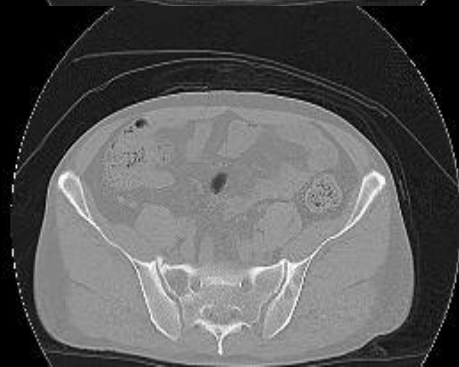

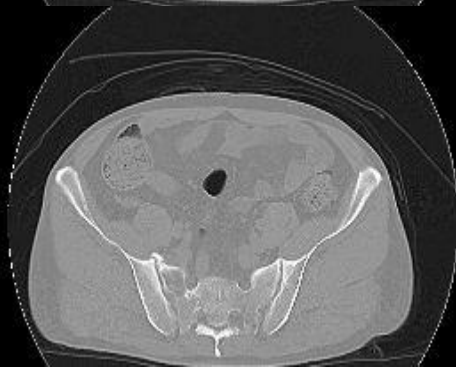

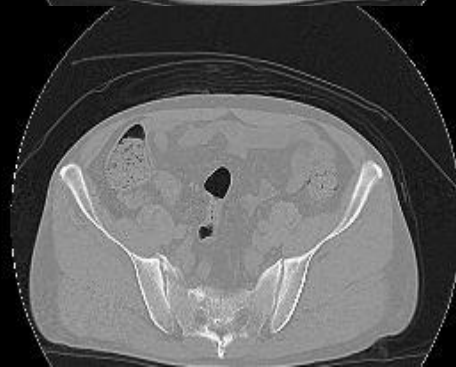

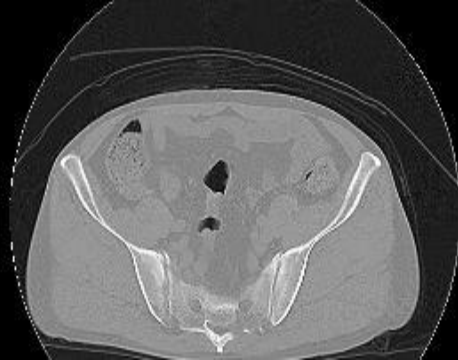

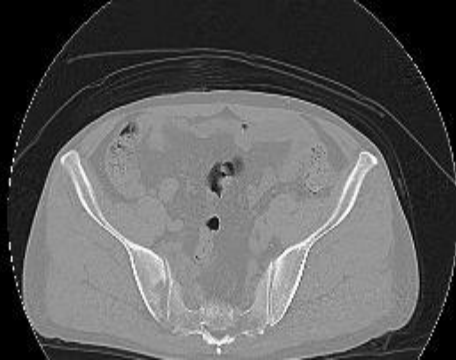

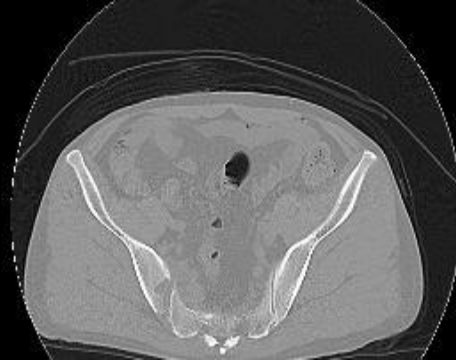

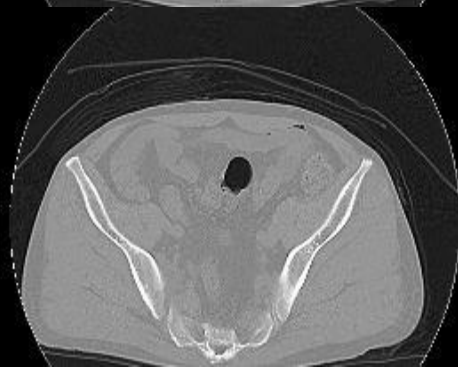

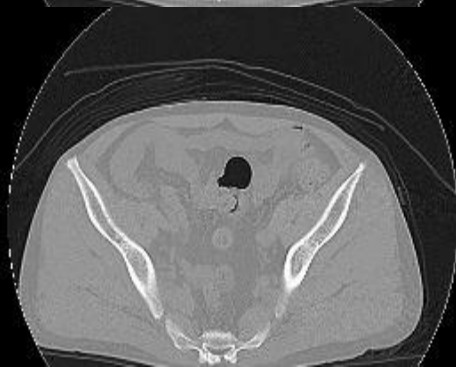

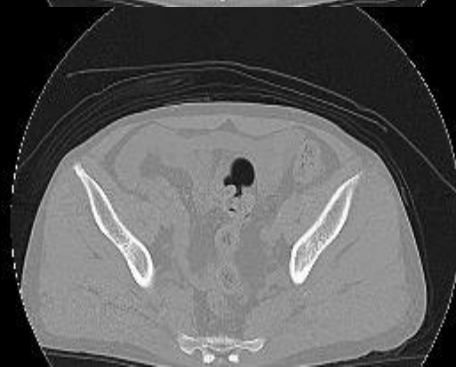

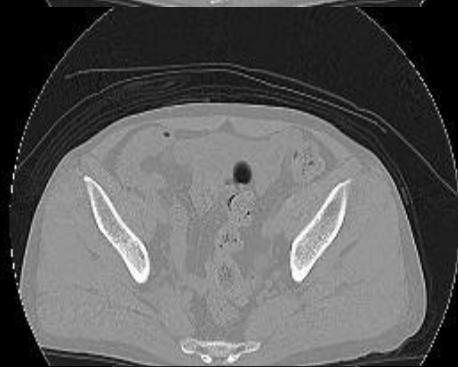

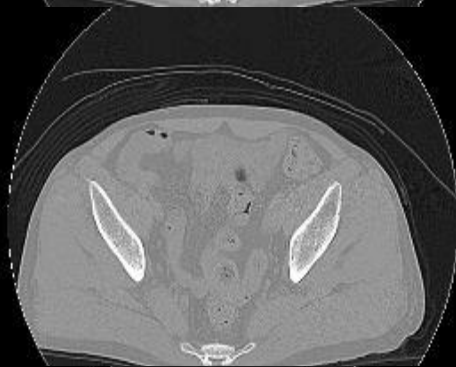

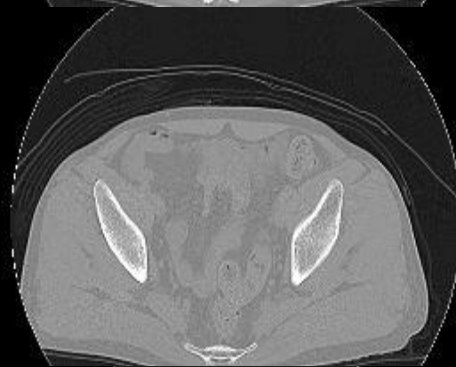

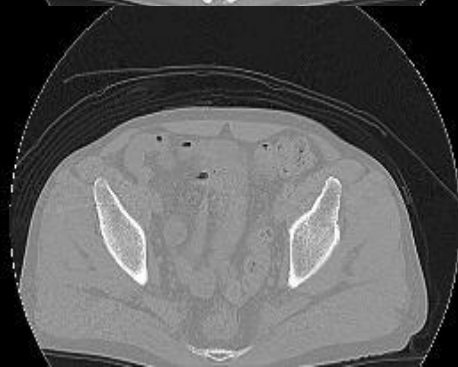

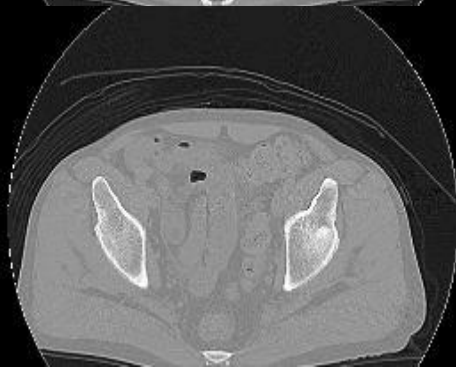

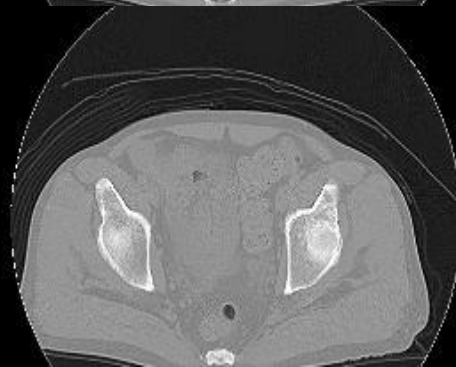

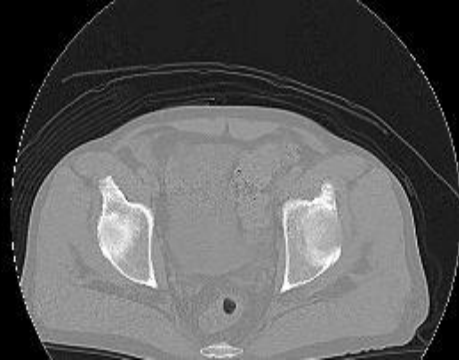

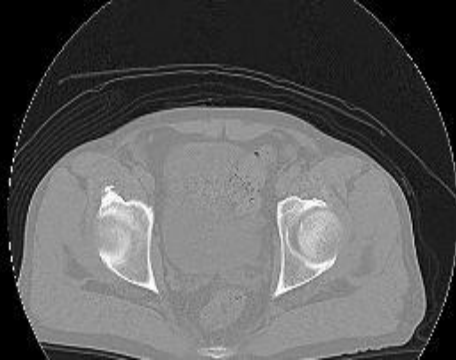

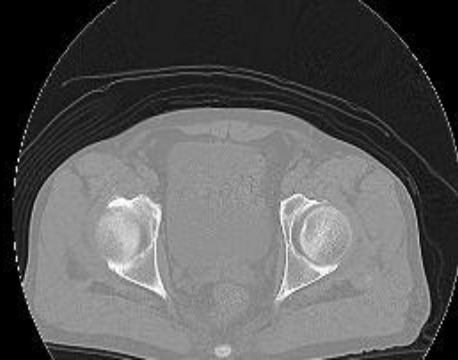

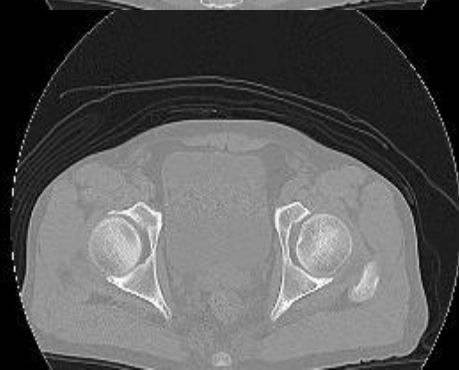

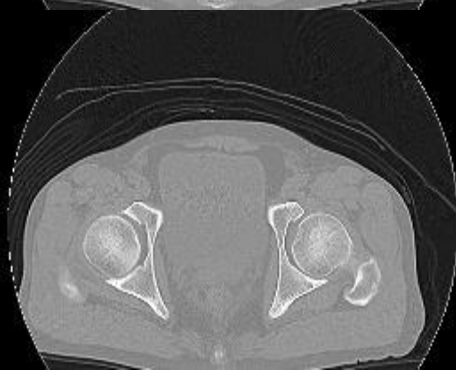

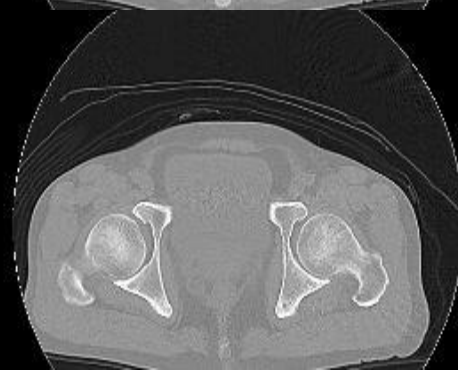

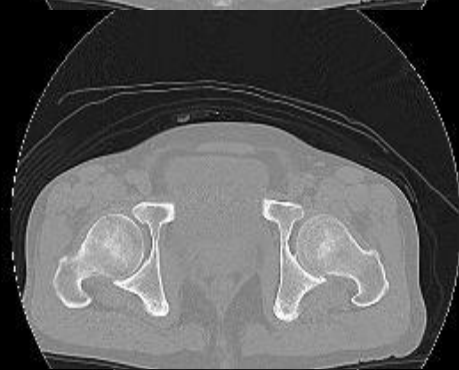

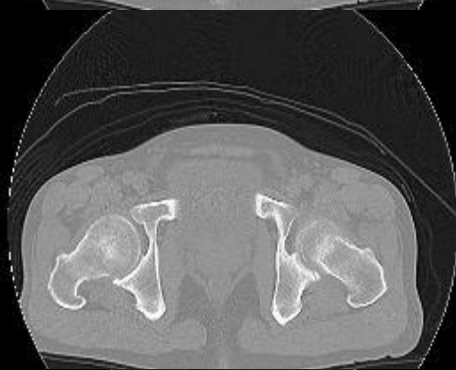

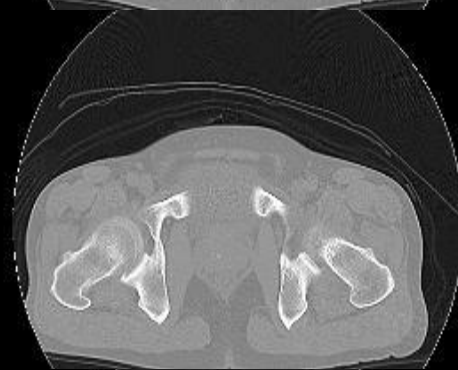

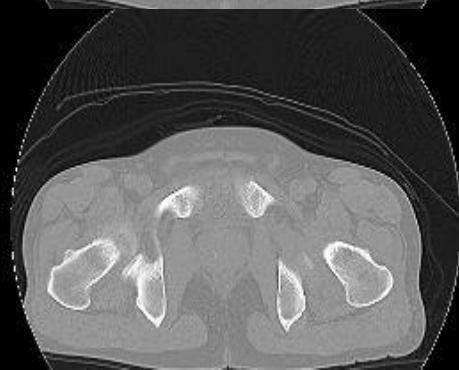

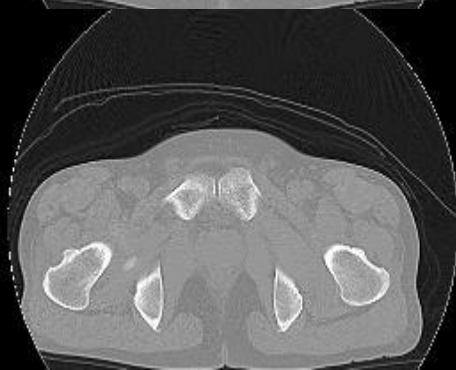

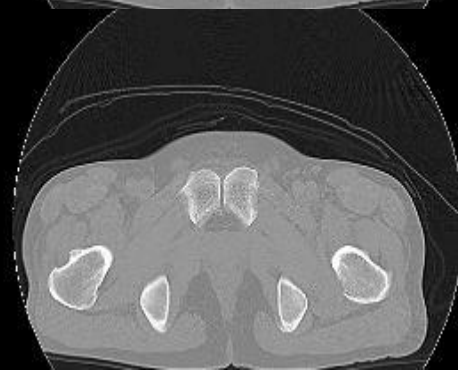

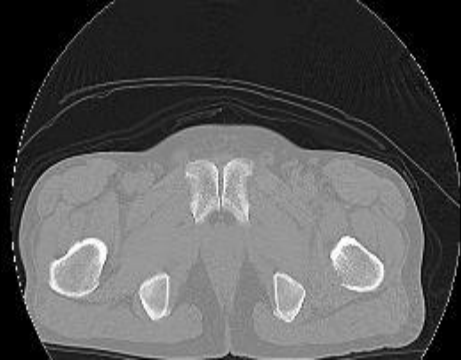

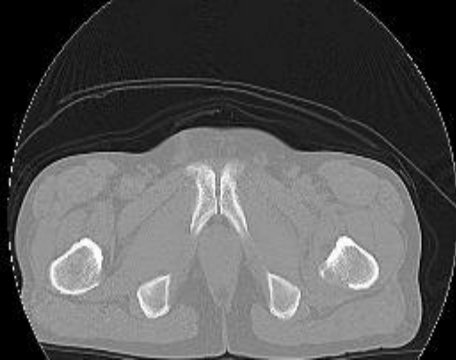

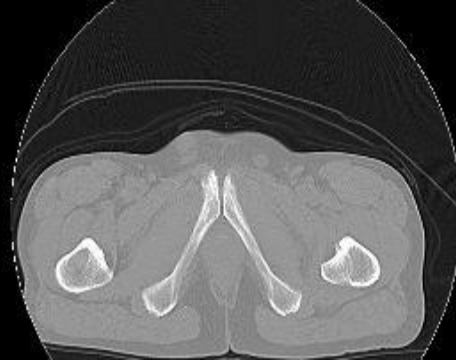

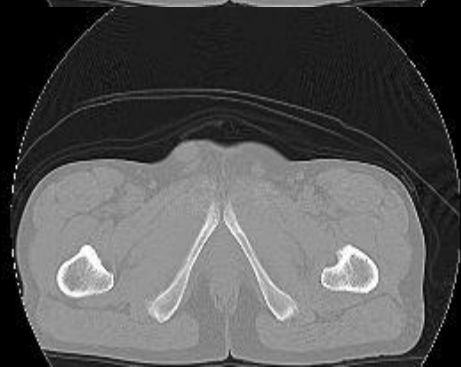

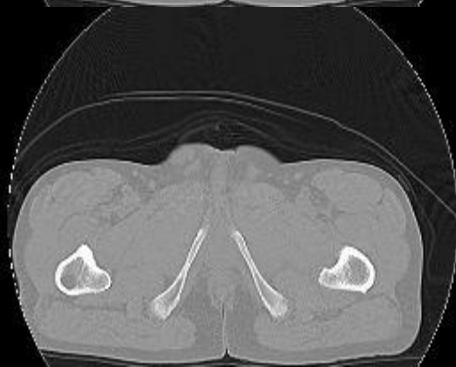

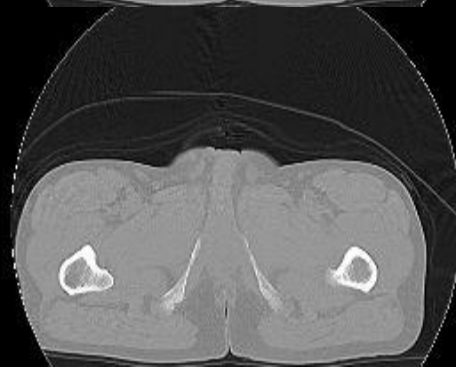

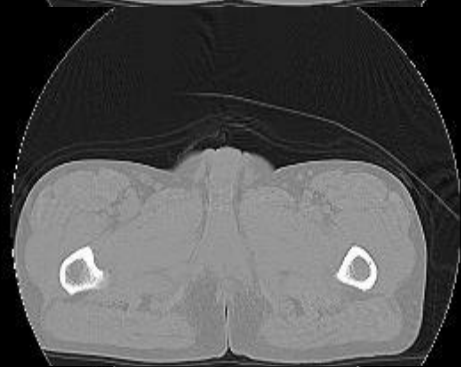

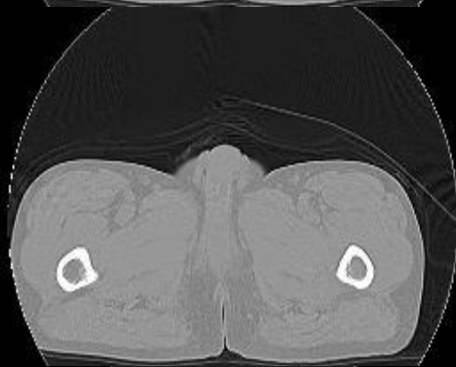

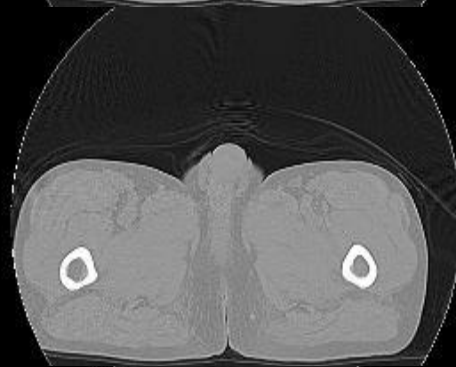

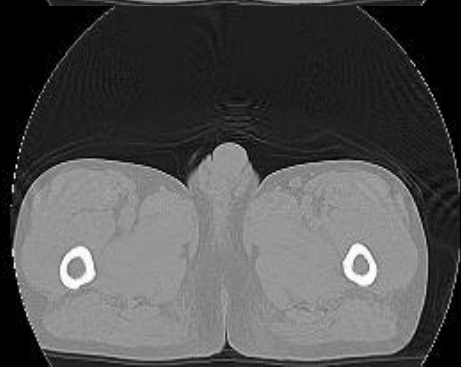

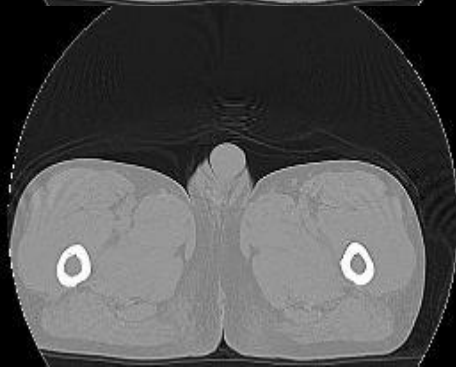

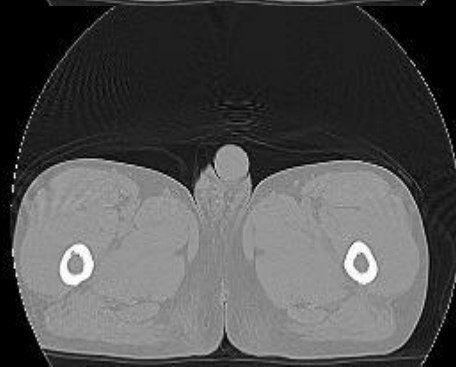

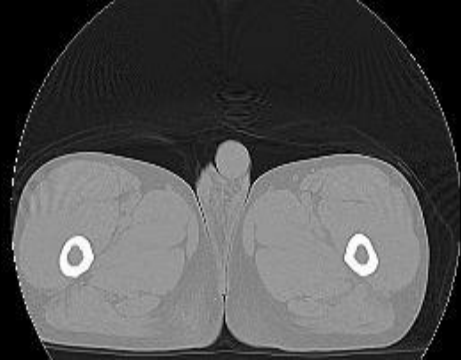

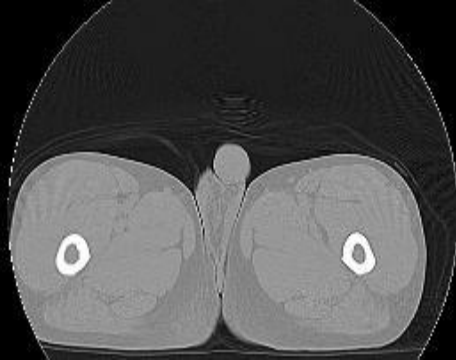

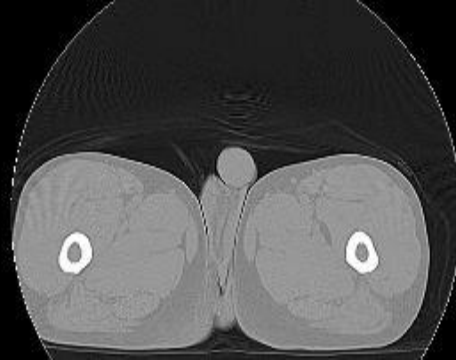

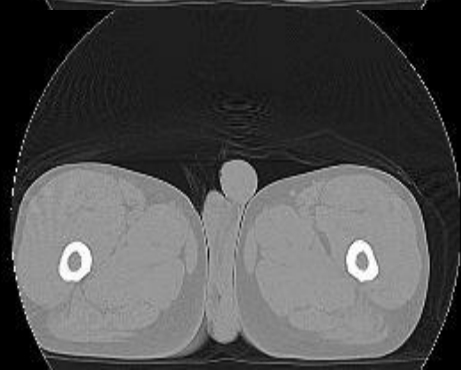

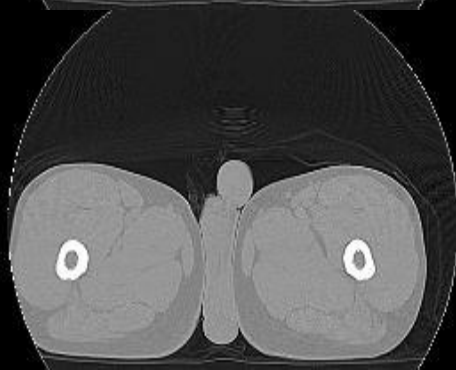

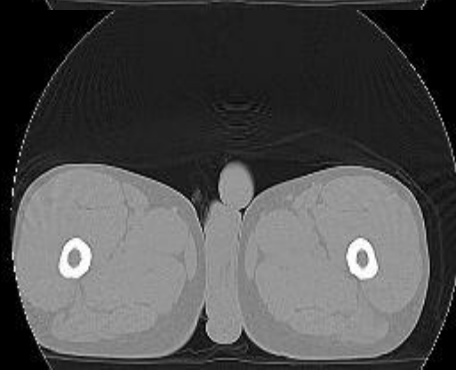

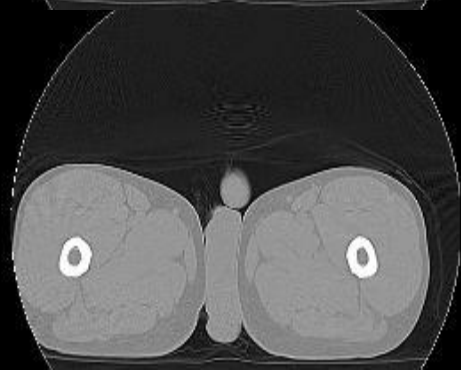

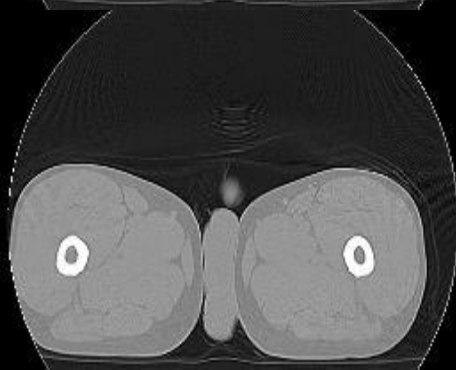

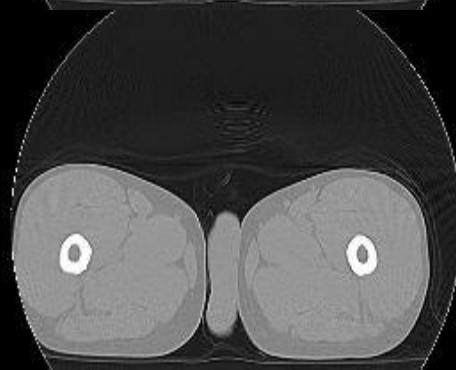

T2強調矢状断



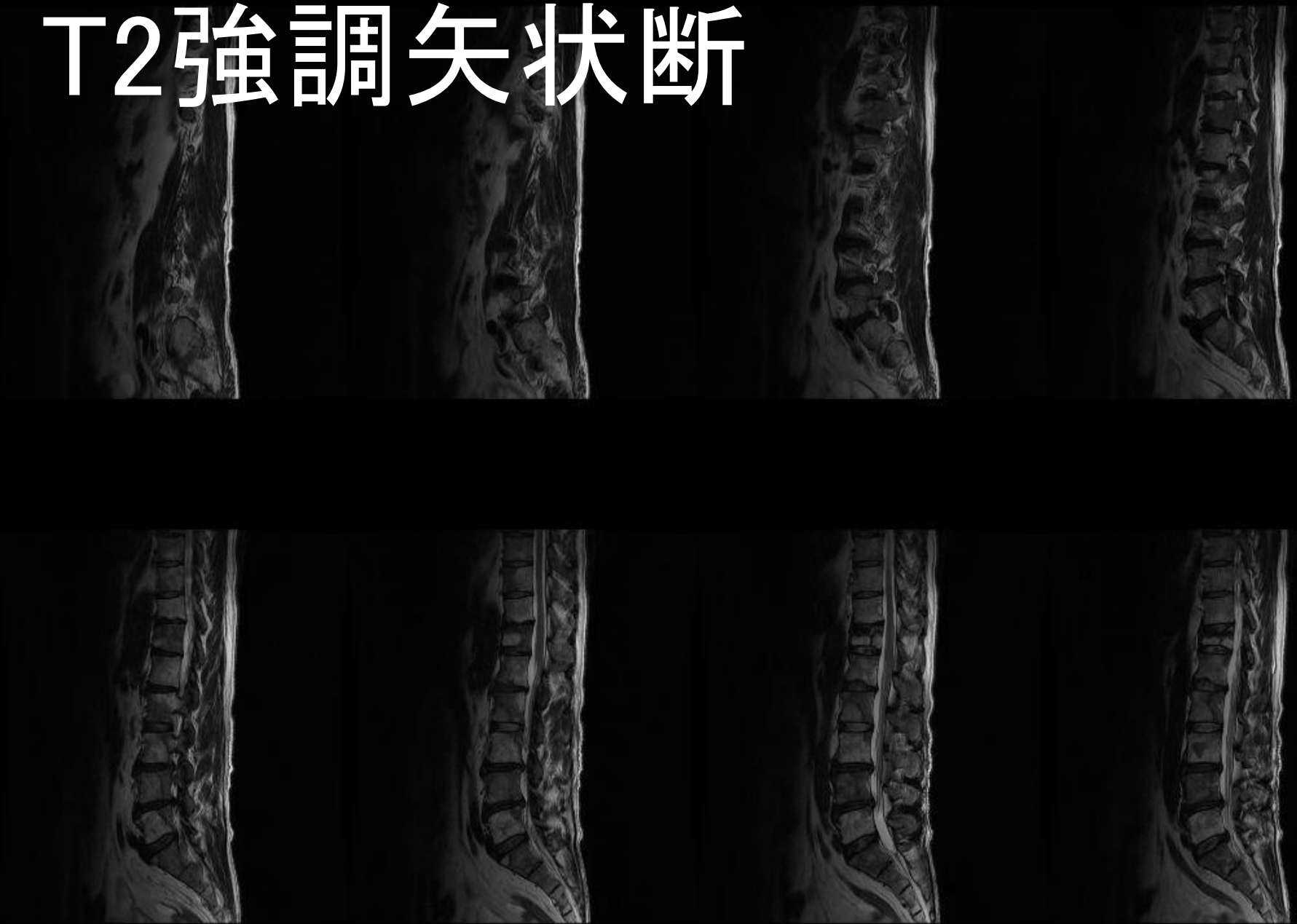

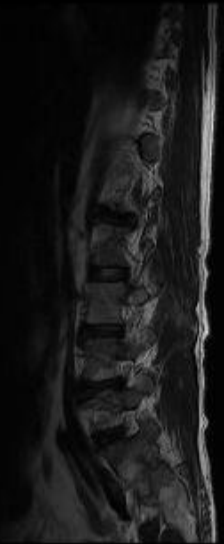

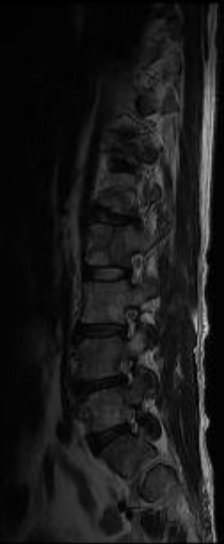

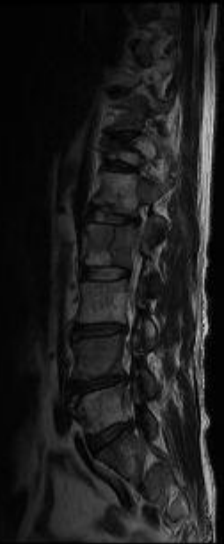

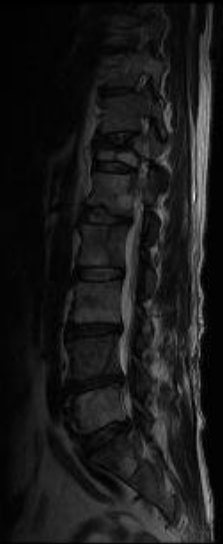

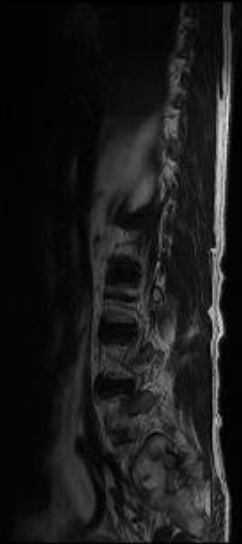

T1強調矢状断





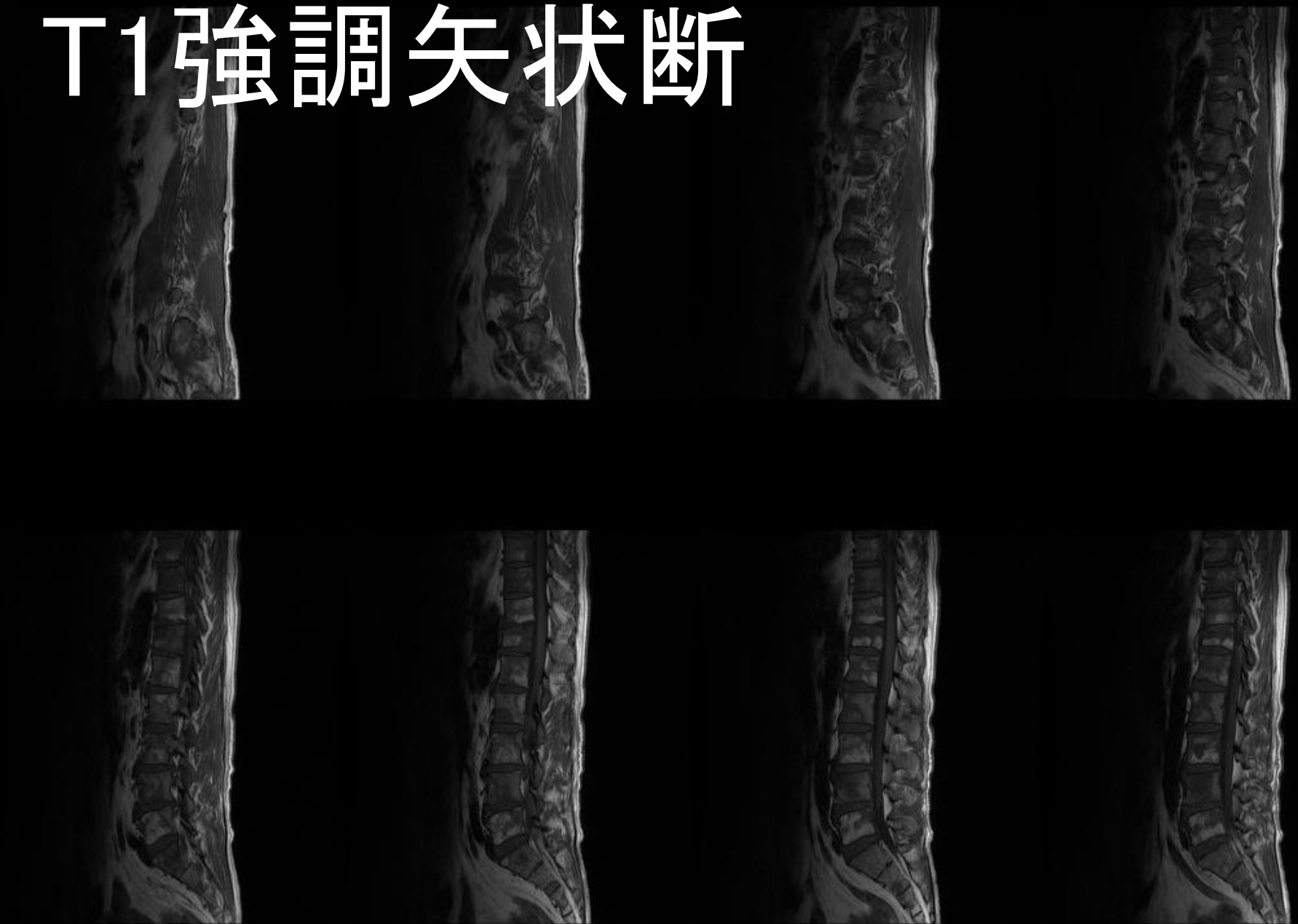

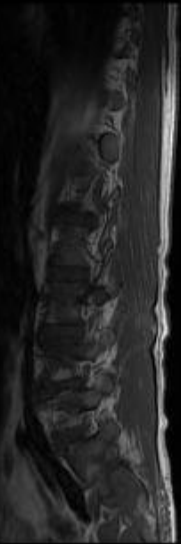

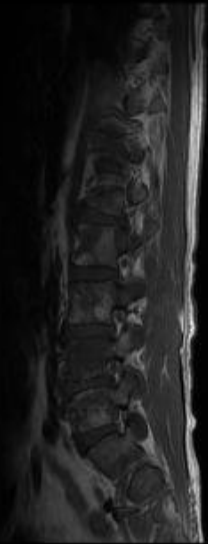

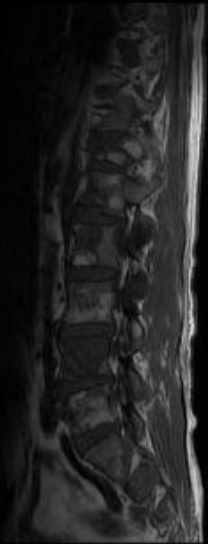

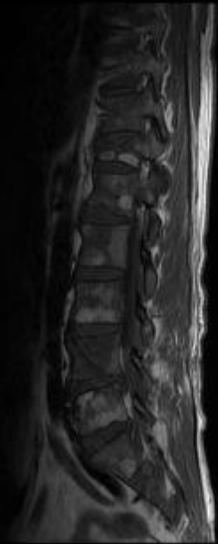

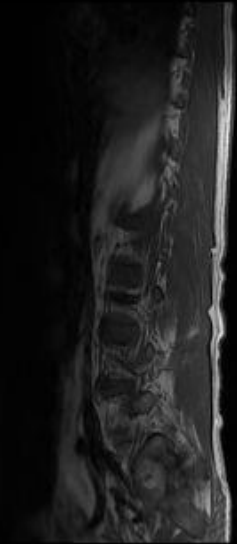

造影後脂肪抑制T1強調





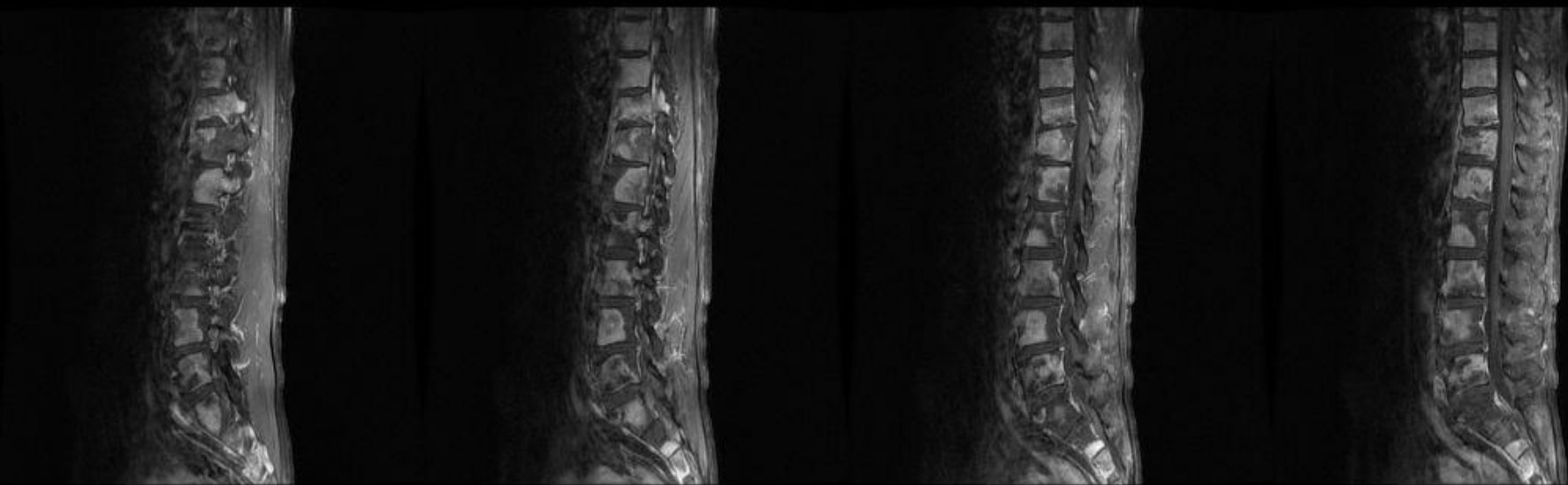

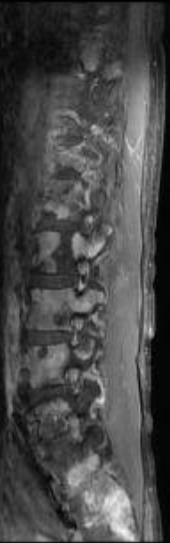

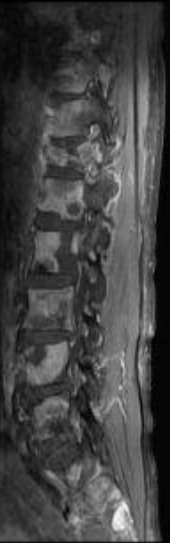

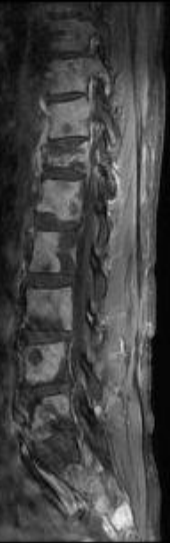

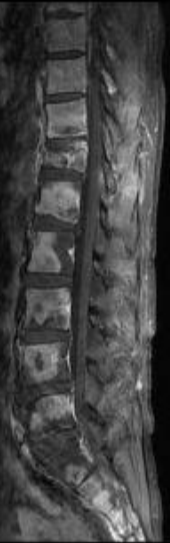

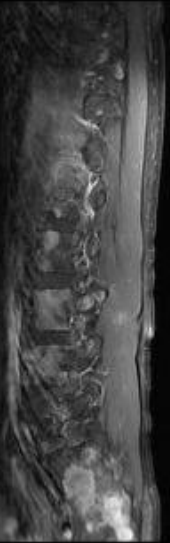

造影後脂肪抑制T1強調

