

# 症例2

# 40歳台男性

- 特に誘因なく左股関節痛を自覚
- 痛みが増悪傾向のため、近医整形外科を受診
- XP, MRIにて左大腿骨骨頭部に骨腫瘍を認め、精査目的に当院紹介



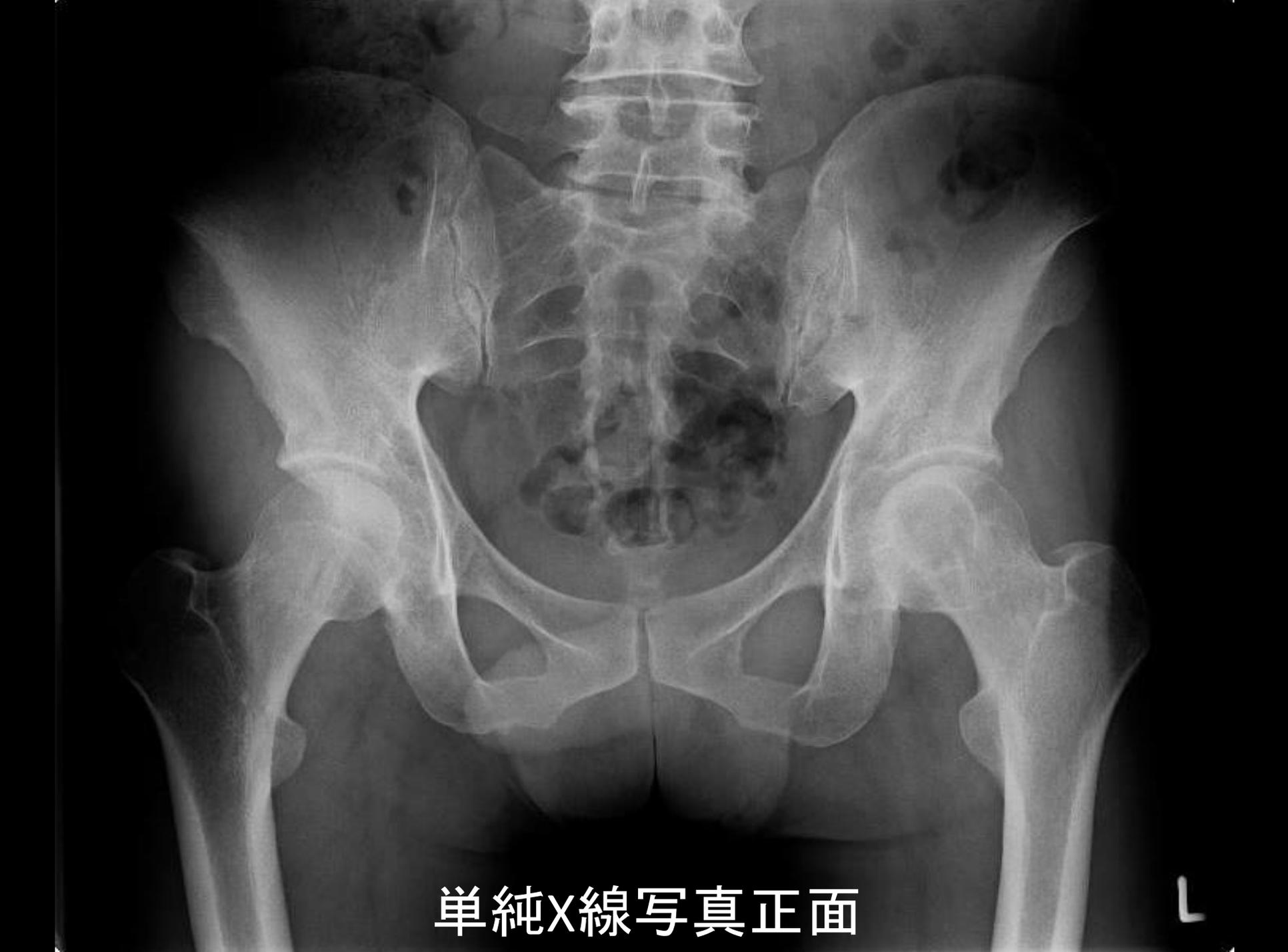

単純X線写真正面

This is an anteroposterior (AP) X-ray of the human pelvis and hips. The image shows the bony structures of the pelvis, including the iliac, ischial, and pubic bones, as well as the femoral heads. The lumbar spine is visible at the top of the image. The overall appearance is that of a standard radiographic study of the pelvic region.

L



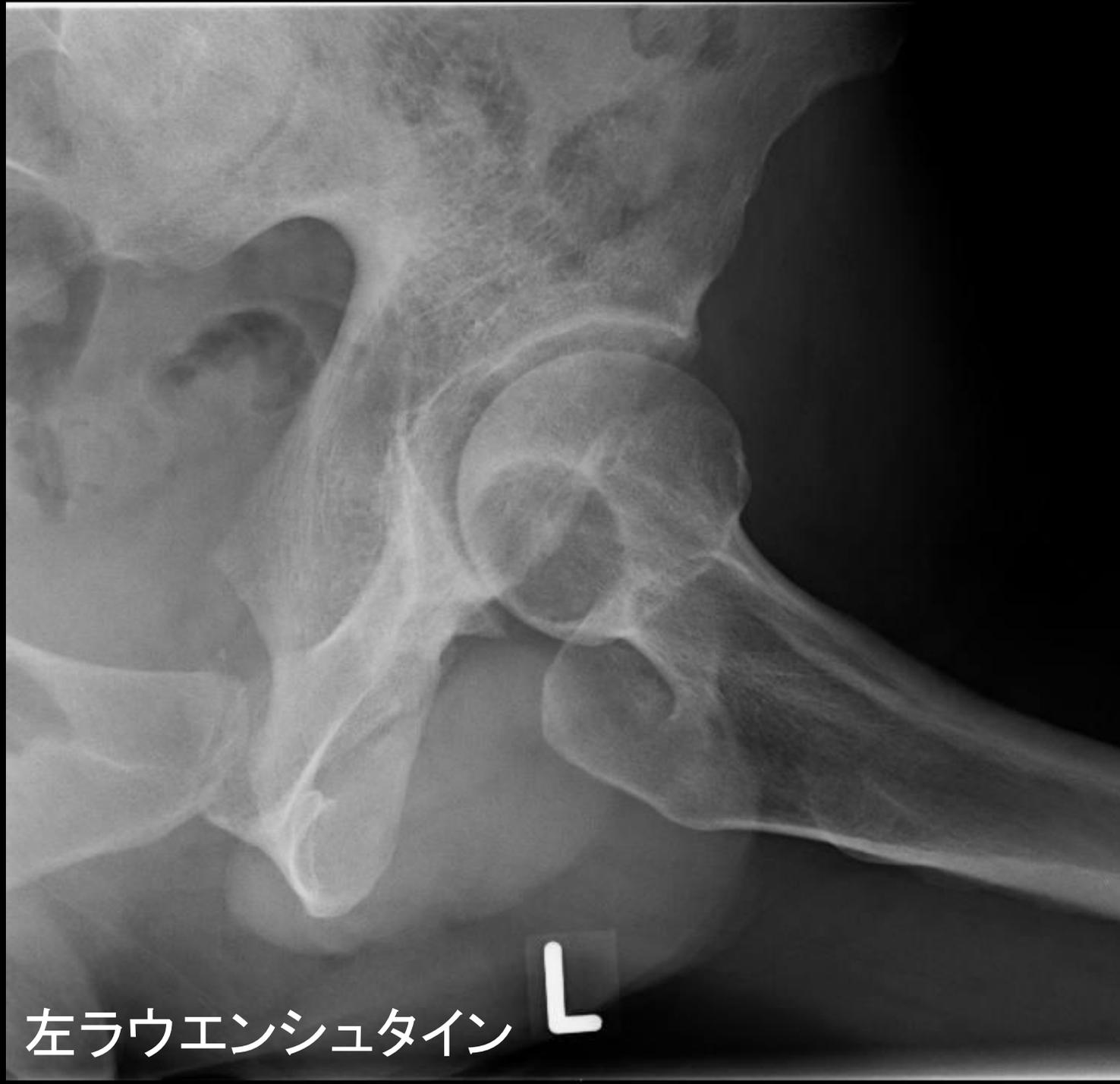

左ラウエンシュタイン

L





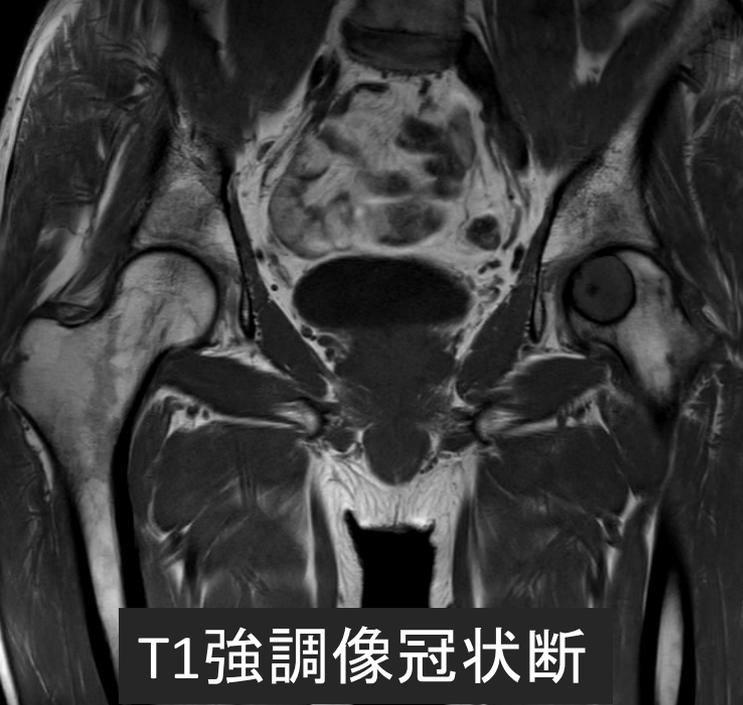

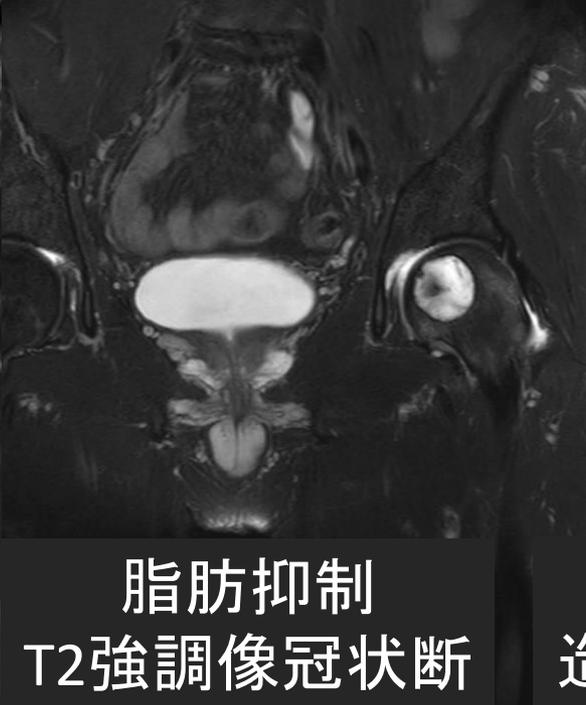

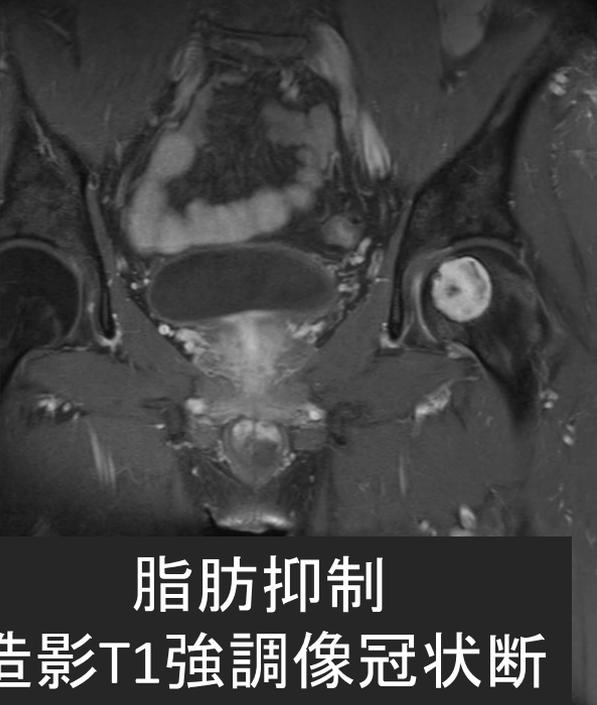

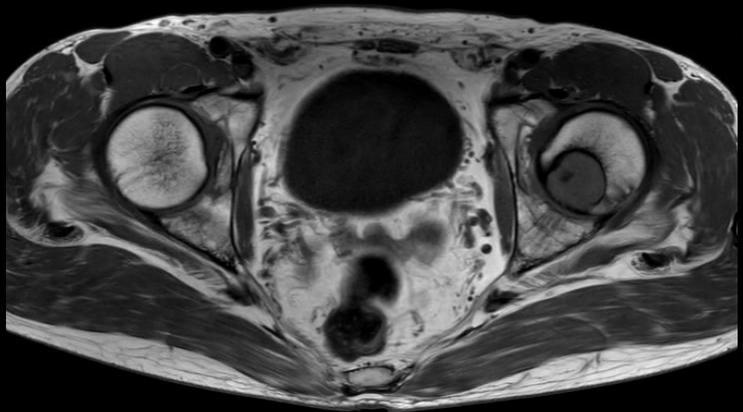

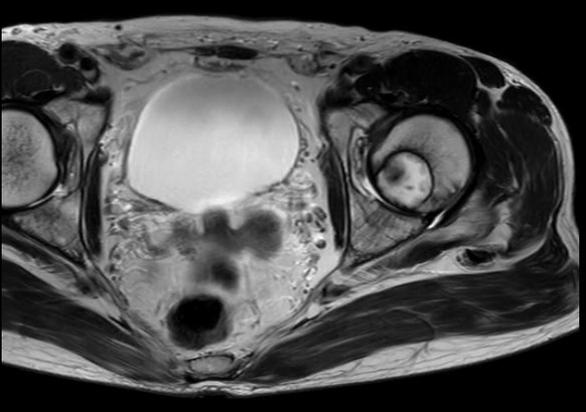

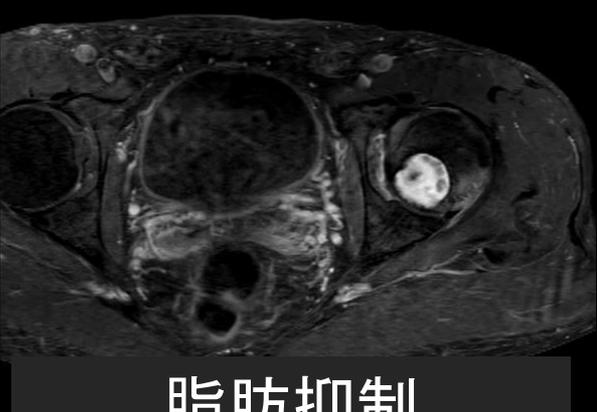

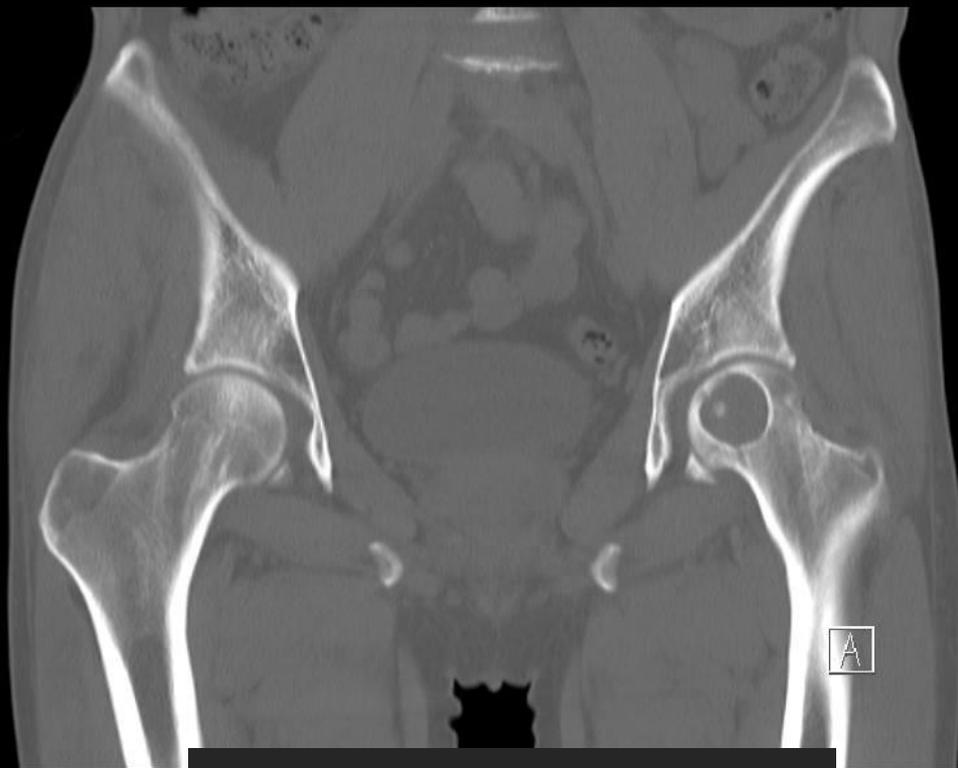

CT冠状断像骨条件



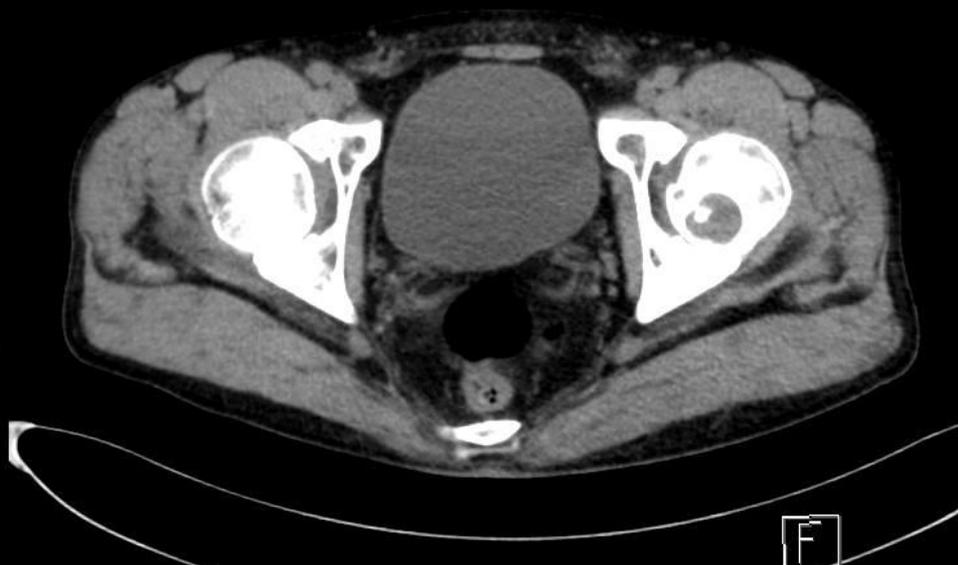

CT横断像断軟部条件